Sebaceous lesions and their associated syndromes: Part I

Daniel B. Eisen, MD, a and Daniel J. Michael, MD, PhD^b
Sacramento and Walnut Creek, California

Sebaceous neoplasms have long been a source of confusion to dermatologists and pathologists alike. Disagreements regarding nomenclature, classification, and management have been longstanding. Sebaceous lesions represent a broad spectrum of interesting entities that range from hamartomas, hyperplasias, and benign tumors to highly malignant neoplasms. This article discusses the clinical and pathologic features of sebaceous hyperplasia, nevus sebaceous of Jadassohn, sebaceous adenoma, sebacanthoma, sebaceous epithelioma, sebaceoma, mantleoma, basal cell carcinoma with sebaceous differentiation, sebomatricoma (sebomatrixoma), and sebaceous carcinoma. Controversies regarding these lesions will be explored, and any relationship with Muir—Torre syndrome will be discussed. (J Am Acad Dermatol 2009;61:549-60.)

Learning objectives: After completing this learning activity, participants should be able to discuss controversies regarding the nomenclature of sebaceous neoplasms, discuss management strategies regarding nevus sebaceus of Jadassohn, and counsel patients about which sebaceous lesions are associated with Muir—Torre syndrome.

Key words: epidermal nevus syndrome; hereditary nonpolyposis coli cancer syndrome; linear nevus sebaceous syndrome; Lynch syndrome; Muir—Torre syndrome; nevus sebaceous of Jadassohn; sebaceoma; sebaceous adenoma; sebaceous carcinoma; sebaceous epithelioma; sebaceous hyperplasia; sebomatrixoma.

baceous neoplasms are rare adnexal tumors that can present a complex challenge to the clinician. Because of their rare nature and the wide spectrum of lesions, confusion exists regarding many facets of these lesions, including nomenclature, associated syndromes, and treatment. We hope to clarify what is currently known about each of these lesions and suggest a reasonable approach to their management.

Among the commonly recognized terms used to describe sebaceous lesions are sebaceous hyperplasia (SH), nevus sebaceus of Jadassohn (NSJ), sebaceous adenoma (SA), seboacanthoma, sebaceous epithelioma, sebaceoma, mantleoma, basal cell carcinoma (BCC) with sebaceous differentiation,

From the Departments of Dermatology at the School of Medicine, University of California, Davis,^a Sacramento, and Kaiser Permanente,^b Walnut Creek.

Funding sources: None.

Conflicts of interest: The authors, editors, and peer reviewers have no relevant conflicts of interest.

Reprint requests: Daniel B. Eisen, MD, Department of Dermatology, University of California, Davis, School of Medicine, 3301 C St, Ste 1400, Sacramento, CA 95816. E-mail: dbeisen@ucdavis.edu. 0190-9622/\$36.00

 $\ \, \odot$ 2009 by the American Academy of Dermatology, Inc. doi:10.1016/j.jaad.2009.04.058

Abbreviations used:

BCC: basal cell carcinoma

BCC-SD: BCC with sebaceous differentiation

MTS: Muir—Torre syndrome NSJ: nevus sebaceus of Jadassohn

SA: sebaceous adenoma SC: sebaceous carcinoma SH: sebaceous hyperplasia

sebomatricoma (sebomatrixoma), and sebaceous carcinoma (SC). $^{3\text{--}8}$

Sebaceous neoplasms are associated with two different syndromes: Muir—Torre syndrome (MTS) and epidermal nevus syndrome (Table I). The different types of sebaceous lesions are discussed below.

SEBACEOUS GLANDS

Key points

- Sebaceous glands are located everywhere hair is found
- Sebum secretion diminishes with age

Sebaceous glands are associated both structurally and embryologically with the hair sheath and are usually adjacent to hair follicles, apocrine ducts, and arrector pili muscles, and they often show histologic features of these structures.⁹ The glands are either unilobular or multilobular.⁹ They are attached to hair follicles with ducts, through which sebum flows.⁹ The glands vary considerably in size, even within the same location of the same individual.⁹ Changes occur in sebaceous glands over time. Compared with younger age groups, older individuals produce

less sebum, and the sebocytes migrate slower and are retained longer. 10

Sebaceous glands are located everywhere hair is present.9 They are especially abundant over the head and neck, which is where sebaceous lesions are most comfound.9 monly Ectopic sebaceous glands are found on the vermillion border of the lips and labia minora (Fordyce spots), prepuce and mucosa of the penis (Tyson glands), and female areola (Montgomery tubercles). 11,12 They are common and are considered normal. Ectopic glands have also been reported in the esophagus, lacrimal caruncle, cer-

vix, palms and soles, parotid gland, oral mucosa, and orbit. ¹³⁻¹⁸ SH occurs only in association with hair follicles; therefore, none of these ectopic glands are considered SH. ¹⁹

SEBACEOUS GLAND HYPERPLASIA Key points

- Always associated with a hair follicle
- Prevalence increases with age
- No association with solar elastosis
- Associated with Muir-Torre syndrome, but high prevalence in the general population makes screening unnecessary

SH was originally described in 1874 by Unna,²⁰ as discussed by Kumar et al.²¹ They are characterized by yellowish or skin-colored papules that are found most commonly on the face, although other nonfacial locations, including the scrotum and chest, have been described.^{13,21-23} Dermatoscopy has been reported to be helpful in their identification.^{24,25} Magnification typically reveals yellowish papules with overlying telangiectasias and a central crater corresponding to the gland's ostium.²⁴

SH may be seen at any age, but it appears at higher frequencies after 40 to 50 years of age and increases in prevalence over time. ^{10,21,26-30} De Berker et al²⁷ found that the prevalence of SH in a group of 107 nontransplant patients with a mean age of 51 years was 1%. Kumar and Marks found that the prevalence of SH in a group of 286 hospitalized patients with a

mean age of 82 years was 26%. ²⁹ It should be noted that these lesions may be seen as early as birth, although they are considered to be a physiologic rather than a pathologic phenomenon in that time frame. ³¹

Histologically, SH appears as an array of well differentiated, mature sebaceous lobules consisting of sebocytes (Fig 1). ^{10,19} One or two layers of peripheral basaloid, germinative cells are seen at the periphery of the lobules. ¹⁹ The lobules are greater in number and higher in the dermis than typical sebaceous glands, but are, interestingly, not much larger. ¹⁹ They are usually attached to

They are usually attached to a cystic and dilated central pore. ¹⁹ The cross-sectional area of the gland has been shown to be significantly larger than those found in normal skin. ³² Only one gland is hypertrophied, and the surrounding glands are unaffected. ³ Based on this fact, Prioleau and Santa Cruz ³ suggest that SH would be more accurately classified as a hamartoma.

Renal transplantation or chronic immunosuppression with cyclosporin A may increase the prevalence by 10- to 30-fold. ^{27,33-35} This may be the result of dysplastic epithelial proliferation from either immunosuppression or as a direct effect from cyclosporin. ²⁷ A single case report associating SH with the start of highly active antiretroviral therapy for HIV has been published. ³⁶ Short et al ³⁶ also speculate that SH may result from immunosuppression from HIV in this case or as a direct medication effect.

Contrary to public perception, no association between solar elastosis or skin type with regard to tanning ability and the development of SH was detected in two studies performed by Kumar et al. ^{21,29}

Authors have reported SHs overlying neurofibromas, melanocytic nevi, verruca vulgaris, and acrochordons.³⁷⁻³⁹ It has been suggested that the production of growth factors or other cytokines by

CAPSULE SUMMARY

- Confusion exists regarding the nomenclature and management of many sebaceous lesions.
- Sebaceous hyperplasias are benign lesions. They are associated with Muir—Torre syndrome, but have such a high prevalence in the general population that testing is not required for patients who have sebaceous hyperplasias.
- Nevus sebaceus of Jadassohn is a hamartoma that is rarely associated with malignant neoplasms.
- Sebaceous carcinomas are malignant neoplasms with a high percentage of associated metastases.

Table I. Neoplasms associated with epidermal nevus syndrome or Muir-Torre syndrome*

Nevus sebaceus of X Jadassohn	syndrome
Jadassohn	
Basal cell carcinoma with	X
sebaceous differentiation	
Cystic sebaceous lesions	Χ
Keratoacanthoma	Χ
Sebaceoma	Χ
Sebaceous epithelioma	Χ
Sebaceous adenoma	Χ
Sebaceous carcinoma	Χ
Seboacanthoma	Χ
Sebomatrixoma	Χ
Mantleoma	

^{*}Note that many of the above-mentioned lesions are not considered distinct entities by all researchers.

young fibrocytes underlying the SH result in lesion formation.³⁸⁻⁴¹

The cause of SH remains an enigma. Experiments performed on mice have shown that SH was induced by the topical application of tetradecane, a strong irritant. 42 Another mouse experiment found that the topical application of carcinogens resulted in the formation of various sebaceous neoplasms. 43 How relevant these experiments are to humans is not known.

Several rare forms of SH exist, including giant, linear, diffuse, functional familial (premature),³¹ and juxtaclavicular beaded lines.⁴⁴⁻⁵⁰ The giant form of SH has been reported several times. 51-54 The lesions are typically yellow, oily, and may be up to 5 cm in diameter. They can present as either plaques or cyst-like lesions. 51-54 Linear SH are flat, yellow- to flesh-colored, linear papules that are several centimeters in length. 47,48 Locations have varied from the head and neck to the penis. 47,48

Functional familial SH, which has also been termed premature or diffuse SH, occurs in young adults of both sexes, and it may run in families. 31,49,50,55,56 The age of onset is typically around puberty. 31,49,50,56 The lesions are thick and diffuse plaque-like, with pores that resemble an orange peel (*peau d'orange* appearance).⁴⁹ Lesions may occur on the face, chest, and upper back. 31,49,50,56 The patient's skin is typically very oily. 49 The periorbital, perinasal, and preauricular areas are characteristically spared.⁵⁷ Morphologically, they may resemble nevus sebaceus, epidermal nevus, or milia en plaque.³¹ The histologic findings are the same as for SH. 31 Some authors believe that functional familial SH is a hamartoma that may be a subset of nevus sebaceus of Jadassohn.³¹

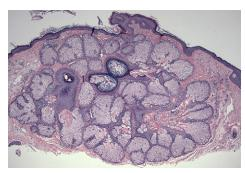

Fig 1. Sebaceous hyperplasia. Photomicrograph illustrating well differentiated, mature sebaceous lobules consisting of sebocytes. One or two layers of peripheral basaloid, germinative cells are seen at the periphery of the lobules. The lobules are greater in number and higher in the dermis than typical sebaceous glands. They are usually attached to a cystic and dilated central pore. (Courtesy of Maxwell A. Fung, MD, University of California, Davis, Sacramento, CA. Hematoxylin-eosin stain; original magnification:

The juxtaclavicular beaded line variant was first described in 1974.⁵⁸ It appears as a linear strand of typical appearing SH papules, many with central fine hairs.⁵⁹ They are usually aligned along the relaxed skin tension lines from the shoulder to the sternum, following the line of the clavicle. 44,46,58,59 The juxtaclavicular beaded line variant occurs most frequently in the second to fifth decades of life and appears more commonly among African Americans and possibly women. 44,46,58

Senile SH, the most common variant, is generally clinically recognizable by its yellow color, domeshaped morphology, and ductal opening.³ It is easily confirmed after a biopsy. It does not have malignant potential, but is associated with an increased risk of nonmelanoma skin cancer in renal transplant patients.³³

SH may be associated with MTS. 60 MTS is characterized by the presence of a sebaceous neoplasm or keratoacanthomas and an associated internal malignancy, most often colorectal carcinoma. 60-63 However, SH is very common in the general population. Two retrospective studies of patients with biopsy-proven SH did not show any increased incidence of internal malignancies. 64,65 Therefore, given the high prevalence of SH, they are not specific for

Treatment of SH is typically for cosmetic reasons only. 66 The following therapies have been reported to be effective: photodynamic therapy, treatment with a 1450-nm diode laser, isotretinoin, bichloracetic acid, cryosurgery, electrodessication, and treatment with an argon laser, a pulsed-dye laser, and a carbon dioxide laser. 67-79

NEVUS SEBACEUS OF JADASSOHN Key points

- Hamartoma with epidermal, follicular, sebaceous, and apocrine elements
- The risk of malignant neoplasms is small and occurs primarily in older individuals
- May be caused by maternal transmission of human papillomavirus to fetal ectodermal stem cells
- Associated with multisystem disorders as part of the linear nevus sebaceus syndrome

NSJ is a benign lesion that occurs most frequently on the scalp (59.3%) but has also been found on the face (32.6%), preauricular area (3.8%), neck (3.2%), and locations off the head and neck (1.3%).80 It was originally described in 1895 by Jadassohn.⁸¹ It is a hamartoma with epidermal, follicular, sebaceous, and apocrine elements.81 It usually presents as a verrucous, granulated, yellow-orange plaque that may be round, crescentic, or linear in shape.⁸² Mehregan and Pinkus⁸³ suggested that there are three stages in the life of these lesions. 83 The first, or early, stage is characterized by papillomatous epithelial hyperplasia and underdeveloped hairs. 83,84 The second stage begins in puberty and is characterized by the massive development of sebaceous glands, epidermal verrucous hyperplasia, and the maturation of apocrine glands. 83,84 The last stage is characterized by the development of benign and malignant epithelial neoplasms.83,84

Histologically, NSJ exhibits epidermal hyperplasia that may range from slight to prominent (Fig 2). 80 Jaqueti et al, 80 in their study of 155 lesions, subclassified the epidermal hyperplasia into simple, verrucous, seborrheic keratosis—like, and acrochordon types. 80 Hair follicles may be normal in number, absent, few in number, and embryonic or normal in development. 80 Sebaceous glands, in these lesions, are similar to follicles in that they may be absent or present, immature, and normal or hyperplastic. 80 Apocrine glands are either present or absent. No other abnormality has been noted regarding their presence in NSJ. 80

In 1979, Domingo and Helwig published their results from a slide review of 997 cases of NSJ and syringocystadenoma papilliferum. ⁸⁴ They found 103 epithelial neoplasms consisting of BCCs, tricholemmomas, and unspecified other benign neoplasms. ⁸⁴ Nine more aggressive malignant neoplasms were also found, including apocrine carcinoma with lymph node metastases, adnexal carcinomas with probable pilar differentiation, and squamous cell carcinoma, which later metastasized and resulted in death. ⁸⁴ However, a clinicopathologic study of 155

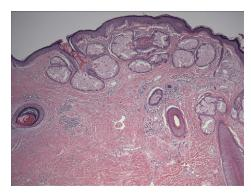

Fig 2. Nevus sebaceus of Jadassohn. Photomicrograph illustrating the presence of prominent sebaceous glands and loss of terminal hair follicles, features that are often seen in these lesions. (Courtesy of Maxwell A. Fung, MD, University of California, Davis, Sacramento, CA. Hematoxylin—eosin stain; original magnification: ×10.)

NSJ specimens from 154 patients found no malignant lesions.80 The authors reviewed many previous publications in which neoplasms were associated with NSJ and felt that they were all either trichoblastomas, tricholemmomas, or related to early follicular induction.80 They suggested that early excision of NSJ to prevent malignant degeneration is unnecessarv. Chun et al⁸⁵ studied 165 cases of NSJ and found only benign tumors, such as syringocystadenoma papilliferum (Fig 3) and trichoblastomas, in 5.4% of the examined specimens. 85 Cribier et al 86 examined 596 NSJ from all age groups and found five BCCs (0.8%) and 81 benign neoplasms (13.6%). 86 All of the BCCs occurred in adults.⁸⁶ Santibanez-Gallerani et al⁸⁷ studied 658 cases of NSJ excised from children 16 years of age and younger.87 They found no evidence of BCC or other malignancies.⁸⁷ Kazakov et al⁸⁸ published a series of five cases of sebaceous carcinoma arising in association with NSJ.88 All of the patients were female and were between 57 and 71 years of age.⁸⁸ Given the large number of studies suggesting that the vast majority of these lesions do not have associated malignancies, and those that do are seen in older age groups, observation is an alternative to early excision.

In addition to the association of NSJ with the aforementioned tumors, a syndrome involving linear sebaceous nevi with a broad spectrum of multisystem disorders has been described. This syndrome, known as linear sebaceous nevus syndrome, will be described at greater length later in part 2 of this section of the *JAAD*.

NSJ is theorized to result from genomic mosaicism in stem cells that expand in the distribution of the lines of Blaschko. ⁹² A recently published study by Carlson et al⁹² looked at the incidence of human

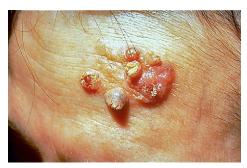

Fig 3. Syringocystadenoma papilliferum arising in a nevus sebaceus of Jadassohn. Trichblastomas and syringocystadenoma papilliferum make up the majority of tumors associated with nevus sebaceus of Jadassohn. (Courtesy of Thomas King, MD, University of California, Davis, Sacramento, CA.)

papillomavirus infection (HPV) in 44 NSJs and found HPV to be present in 82% of their specimens. 92 Histologically, the tissue showed evidence of HPVassociated changes.⁹² In situ hybridization revealed viral integration of HPV DNA into genomic DNA in 18 of 28 tested samples. 92 The results suggest that maternal transmission of HPV DNA to fetal ectodermal stem cells could result in epigenomic mosaicism and altered skin development.⁹²

In terms of an alternative treatment to excision, photodynamic therapy, carbon dioxide laser resurfacing, and dermabrasion have been advocated. 93-95 None of these treatment modalities completely removes the lesion, and there is therefore a risk of recurrence or the potential for the development of tumors in the residual lesion.

SEBACEOUS ADENOMAS

Key points

- Benign neoplasm of sebaceous origin
- Germinative cells are present beyond the normal one to two layers seen in sebaceous hyperplasia, but still make up proportionally less of the lesion than mature sebocytes
- Associated with Muir-Torre syndrome

SAs are benign, multilobular tumors with sebaceous differentiation (Fig 4).^{3,4,66} The lobules may vary in size and shape, and extend into the mid to reticular dermis.³ They are typically separated by septa of connective tissue or strands of epithelial cells.³ The tumors may be polypoid or slightly elevated.³ Surface epithelium either adjoins or is replaced by the tumor.³

SAs are similar to SH in that they progress from small germinative peripheral cells at the margin of the lobules to mature sebocytes with increasing amounts of lipid in their cytoplasm.³ The

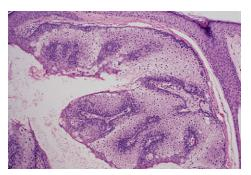

Fig 4. Sebaceous adenoma. Photomicrograph illustrating a multibolular tumor with sebaceous differentiation. Cells mature from small germinative peripheral cells at the margin of the tumor to mature sebocytes with increasing amounts of lipid in their cytoplasm. Mature sebocytes outnumber small germinative cells, a differentiating feature from sebaceomas. (Courtesy of Maxwell A. Fung, MD, University of California, Davis, Sacramento, CA. Hematoxylin—eosin stain; original magnification: ×100.)

differentiating feature of these lesions from SH is the expansion of basaloid cells beyond the normal one to two layers, as compared to SH. 19 Mature sebocytes still outnumber germinative cells, which is a key factor in distinguishing these lesions from BCC with sebaceous differentiation or sebaceoma.³ The central sebocytes often reveal holocrine secretion and are larger in size with an eosinophilic, vacuolated cytoplasm. 19 A sebaceous gland-like lobular architecture is maintained, but the lesion is larger than normal. 19 Nuclei in the immature and differentiated sebocytes are indented by lipids in the cytoplasm.4,19

These tumors are rare and may be solitary or multiple in number. 96 The lesions are characterized by smooth, well circumscribed, speckled yellow papules usually <0.5 cm in diameter, although lesions >9 cm have been documented. 4,96 Rulon and Helwig⁴ reported a series of 46 SAs; 70% of their cases were found on the head and 30% on the neck, trunk, and legs.4 The average age of those affected was 60 years.4 Locations on the oral mucosa have also been reported. 97,98 Symptoms reported by Rulon and Helwig⁴ included bleeding (50%), ulceration (10%), and pain (30%). Three of 28 patients studied by Rulon and Helwig⁴ with a follow-up of at least 6 months in length had a recurrence of their tumors following excision. SAs are the most common sebaceous neoplasm associated with MTS, appearing in at least 68% of patients. 66,99 The lesions occur on the trunk more often than the head and neck in MTS compared to sporadic cases. 100

Excision appears to be an adequate treatment for these lesions. There have been no reports of metastases resulting from these tumors.

SEBOACANTHOMA Key points

- Tumors have the architecture of keratoacanthomas but are composed of sebaceous lobules
- Associated with Muir-Torre syndrome

A subtype of SA, termed seboacanthoma by Pinkus, ¹⁰¹ contains elements of both keratoacanthoma and SA. ⁶⁰ Histologically, Pinkus ¹⁰¹ described a tumor that simultaneously expressed two different pathways of maturation. He noted the presence of large cells that produce lipid and keratin. ¹⁰¹ The tumors have the architecture of a keratoacanthoma, but contain well differentiated sebaceous lobules. ^{102,103} Clinically, these lesions are noted by Naylor⁷ to present as 1- to 4-mm verrucoid, sessile papules, 1 to 2 mm in height, located on the face. ⁷ They are very rare, and case reports have described them primarily in patients with MTS, suggesting an association. ^{60,102}

SEBACEOMA (SEBACEOUS EPITHELIOMA) Key points

- Controversy exists regarding the nomenclature of this benign tumor
- Associated with Muir—Torre syndrome

The term sebaceous epithelioma has been used to describe multiple types of benign sebaceous proliferations with less differentiated sebocytes. This terminology is a source of confusion. In the past, pathologists have used the term carcinoma for lesions that are locally infiltrative but rarely metastasize. Dermatologists, alternatively, have used the term epithelioma to describe these types of lesions. Therefore, "sebaceous epithelioma" and "sebaceous carcinoma" have been used both as synonyms and to describe two completely different lesions with different prognostic outcomes. 1,104 Sebaceous epithelioma has also been used synonymously with BCC with sebaceous differentiation by some authors. 3

Troy and Ackerman¹ suggested completely abandoning the term sebaceous epithelioma. They proposed the term "sebaceoma" instead, to mean a benign adnexal neoplasm of sebaceous origin, consisting of basaloid cells often with duct- or cyst-like structures situated in the papillary dermis surrounded by sclerotic stroma (Fig 5).¹ Whether called sebaceous epithelioma or sebaceoma, these lesions are benign, and treatment is driven by cosmetic or functional considerations. Like SAs, these neoplasms can be associated with MTS.⁶⁰

Clinically, the lesions are described as yellowish papules with rolled borders (Fig 6).³ They are typically solitary and measure <1 cm in diameter, but larger lesions have been reported.¹⁰⁵ Ulceration and

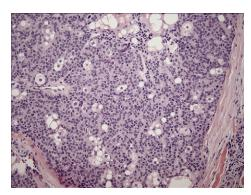

Fig 5. Sebaceoma. Photomicrograph illustrating a benign neoplasm consisting of basaloid cells with sebaceous differentiation. The neoplasm is surrounded by a sclerotic stroma. Germinative cells outnumber sebocytes, a feature differentiating this tumor from sebaceous adenoma. (Courtesy of Maxwell A. Fung, MD, University of California, Davis, Sacramento, CA. Hematoxylin—eosin stain; original magnification: ×200.)

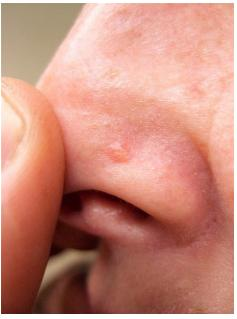

Fig 6. A sebaceoma on the left nasal ala. These usually manifest as yellow papules with rolled borders. (Courtesy of Jeffrey Newman, MD, PhD, Puyallup, WA.)

bleeding are common findings.³ As with SAs, excision is considered adequate treatment for these lesions.

BASAL CELL CARCINOMA WITH SEBACEOUS DIFFERENTIATION Key points

- This lesion is controversial, with many believing it is inseparable from sebaceoma
- If this is a separate lesion, its incidence is rare. It is associated with Muir—Torre syndrome

BCC with sebaceous differentiation (BCC-SD) is a controversial term. Some authors consider it identical

to sebaceous epithelioma.^{3,4} Those that believe this to be a distinguishable lesion from sebaceous epithelioma have suggested the following criteria to define BCC-SD: (1) aggregations of follicular germinative cells with silhouette of malignancy, (2) cells at the periphery of aggregations that are columnar and arranged in a palisade, and (3) clefts between aggregations of neoplastic germinative cells and adjacent stroma.8 Misago et al8 suggest that this is different from a sebaceoma in that the architecture of sebaceomas is benign and that of BCC-SD is malignant. Also, the peripheral cells of sebaceomas are not arranged in palisades and do not possess clefts between tumor lobules and surrounding stroma as BCC-SD does. 8 The degree of sebaceous differentiation seen in BCC-SD is also stated to be much lower than that seen in sebaceoma and sebaceous carcinoma.⁸ No guide is offered as to what percent of the lesion should have sebaceous differentiation as a way to distinguish this entity.8 If this lesion exists as a separate entity, its incidence appears to be rare. 8,65,106 Regardless of how these lesions are defined, they have been associated with MTS, and MTS should be considered when the diagnosis of BCC-SD is made. 60

SEBOMATRICOMA (SEBOMATRIXOMA) **Key points**

• Some authors propose one unifying term for all benign neoplasms with sebaceous differentiation

The clinical relevance of differentiating benign neoplasms of sebaceous origin is still being debated. Sáchez Yus et al¹⁰⁷ reviewed 19 benign sebaceous neoplasms and suggested that SA and sebaceoma represent polar ends of a spectrum of benign neoplasms with sebaceous differentiation. They suggested the term sebomatrixoma to represent this set of neoplasms. 107 Further confusing the matter of nomenclature, Misago and Narisawa¹⁰⁸ state that it is sometimes difficult to distinguish sebaceous carcinoma from sebaceous adenoma or sebaceous epithelioma. Others use the term SA to describe all these benign lesions. ¹⁰⁹ The terminology for these lesions remains controversial.

MANTLEOMA Key points

- The mantle is a structure of the sebaceous gland cycle
- Some suggest that fibrofolliculomas are hamartomas with differentiation towards the sebaceous mantle, though this is not universally agreed upon

The mantleoma is an uncommon sebaceous hamartoma. 106 The mantle is a structure of the sebaceous gland cycle. 106 Much like hair follicles, sebaceous glands are theorized to have cycles. 106 In the resting phase of the cycle, the mantle consists of cords of undifferentiated cells that originate from the infundibulum of a hair follicle and descend beside the follicle in the form of a mantle or skirt. 106 Sebocytes appear at the end of these cords and eventually develop into sebaceous glands. 106 It is hypothesized that sebaceous glands then eventually involute, becoming undifferentiated mantles, which completes the cycle. 106 Mantleomas are most often found on the face. 106 Histologically, mantleomas vary in complexity. 106 Early neoplasms consist only of cords of undifferentiated epithelial cells that radiate from the follicular infundibulum. 106 Later on, these cords interweave in a retiform pattern that contains sebocytes of varying degrees of vacuolization and sebaceous ductal structures. 106

Some suggest that fibrofolliculomas are hamartomas with differentiation towards the mantle, although this is not universally agreed upon. 110 Regardless, these lesions are benign, and atypical neoplastic cells are not seen. 106 Clinically, mantleomas appear as either solitary or multiple, domeshaped, yellow or white papules that are 2 to 4 mm in size. 111

SEBACEOUS CARCINOMA **Key points**

- Malignant neoplasm is most often found in the periocular area
- Its nonspecific appearance often leads to a misdiagnosis
- Preliminary evidence exists showing the better efficacy of Mohs surgery over wide excision
- Associated with Muir-Torre syndrome

SC is a rare malignant neoplasm. 112 About 75% of sebaceous neoplasms are periocular in location. 113 These tumors develop from sebaceous glands and can be found in any location where these glands are present. 114,115

The most frequent clinical presentation is a painless subcutaneous nodule. 116 Other presentations include diffuse thickening of the skin, pedunculated lesions, or as an irregular mass (Fig 7). 116 The protean appearance of SCs complicates diagnosis. It often presents with an appearance similar to more common benign lesions and is frequently misdiagnosed. 115,117-119 It is not unusual for a SC to be treated multiple times as a chalazion before the diagnosis is made. 117 An incomplete biopsy specimen, either because of its proximity to the eye or because the diagnosis is not in the clinical

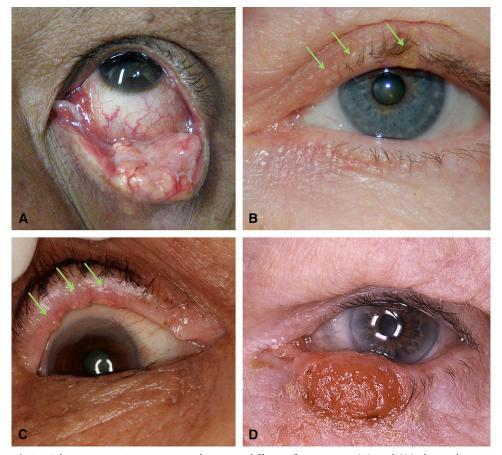

Fig 7. Sebaceous carcinomas may take many different forms. Parts (**A**) and (**D**) show obvious tumors. Parts (**B**) and (**C**) illustrate why these lesions can be difficult to diagnose. The *arrows* indicate a subtle yellow plaque along the eyelid margin (**B**) and an inflamed thickened eyelid margin (**C**). (**A** and **B**, Courtesy of Lily Koo Lin, MD, University of California, Davis, Sacramento, CA. **C** and **D**, Courtesy of David Zloty, MD, University of British Columbia, Vancouver, BC, Canada.)

differential at the time, can both complicate matters and delay therapy. 117

Histologically, SCs may be classified as well, moderately, or poorly differentiated. 120 In addition, four patterns are recognized by most authorities: lobular, comedocarcinoma, papillary, and mixed. 115 Typical lesions have an irregular lobular pattern with sebaceous and undifferentiated cells. 116 The tumor cells show a marked variation of nuclear shape and size, hyperchromatism, basaloid appearance, and high mitotic activity. 116 The undifferentiated cells have eosinophilic cytoplasm with lipid granules that give them a frothy appearance. 116 Atypical keratinizing cells may be present. 116 The spread of tumor cells into the adjacent epithelium (pagetoid spread) is also a known feature (Fig 8). 116 The oil red O stain, Sudan IV stains, epithelial membrane antigen, and Leu-M1 immunostains may be helpful in discriminating sebaceous carcinomas from other tumors. 116,121,122

SCs have high rates of recurrence and metastasis. ^{120,123-130} Mortality rates range from 9% to 50%. ^{120,128,131-133} With earlier recognition, however, these rates appear to be declining. ^{128,134-136} Ocular SC has recurrence rates ranging from 11% to 30% with distant metastasis occurring in 3% to 25%. ^{136,137} It was initially thought that extraocular SC was much less aggressive, but a study with 91 cases of extraocular (head or neck) SC showed a recurrence rate of 29%, with 21% developing metastases. ¹³⁸

Five- to 6-mm excision margins are often referred to as standard, but have been associated with a 5-year mortality rate of 18% and recurrence rates of up to 36% at 5 years. A recent study showed recurrence rates of 30% after standard excision and 11% after Mohs micrographic surgery. Although SC is thought to be resistant to radiation therapy, some case reports have shown remission with treatment. Exenteration is advocated in situations where the orbit or significant portions of the bulbar

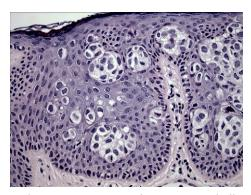

Fig 8. Sebaceous carcinoma. Photomicrograph illustrates prominent upward migration of neoplastic cells of sebaceous origin (pagetoid spread). Nuclear pleomorphism, prominent nucleoli, and mitotic figures can be seen. (Courtesy of Maxwell A. Fung, MD, University of California, Davis, Sacramento, CA. Hematoxylin-eosin stain; original magnification: ×400.)

conjunctiva are involved. 115 These tumors are also associated with MTS.60

CYSTIC SEBACEOUS LESIONS **Key points**

- In the past, these lesions were highly associated with Muir-Torre syndrome
- A recent study throws some doubt about their universal association with Muir-Torre syndrome

Cystic variants of sebaceous lesions that range from hyperplasia to adenoma, and possibly carcinoma, have been identified. 141-144 In the past, all of these lesions were associated clinically or by genetic evaluation with MTS. 108,141-145 However, a recent study found no statistically significant correlation between cystic change and DNA mismatch repair deficiency, which is a marker for MTS. 100 It was not known if any of the patients studied had MTS. 100

CONCLUSION

Sebaceous neoplasms represent a broad spectrum of lesions, which range from benign to highly malignant. NSJ is only rarely associated with the development of malignant neoplasms, and therefore observation may be a reasonable alternative to early excision. Alternatively, SCs are tumors that are very aggressive and sometimes highly difficult to detect. They should be considered in the differential diagnosis of any eyelid lesion. Confusion regarding the nomenclature, diagnosis, and management of these lesions remains considerable. This article provides a guideline for understanding and managing this class of lesions.

We would like to thank Maxwell A. Fung, Heidi Goodarzi, Keira Barr, Melissa Reyes, and Victoria Sharon for their work in editing the manuscript. We thank Maxwell A. Fung for providing the histologic images for the SA, sebaceoma, SH, and nevus sebaceus of Jadassohn, and Thomas King who provided the image of the syringocystadenoma arising in a nevus sebaceus of Jadassohn.

REFERENCES

- 1. Troy JL, Ackerman AB. Sebaceoma. A distinctive benign neoplasm of adnexal epithelium differentiating toward sebaceous cells. Am J Dermatopathol 1984;6:7-13.
- 2. Misago N, Mihara I, Ansai S, Narisawa Y. Sebaceoma and related neoplasms with sebaceous differentiation: a clinicopathologic study of 30 cases. Am J Dermatopathol 2002;24: 294-304.
- 3. Prioleau PG, Santa Cruz DJ. Sebaceous gland neoplasia. J Cutan Pathol 1984:11:396-414.
- 4. Rulon DB, Helwig EB. Cutaneous sebaceous neoplasms. Cancer 1974;33:82-102.
- 5. Ibrahim SF, Tu JH. Images in clinical medicine. Nevus sebaceous of Jadassohn. N Engl J Med 2008;358:e20.
- 6. Biernat W, Biernat S. Ductal sebaceoma (sebomatricoma). Pol J Pathol 2000;51:55-7.
- 7. Naylor D. Seboacanthoma. Arch Dermatol 1961;84:642-4.
- 8. Misago N, Suse T, Uemura T, Narisawa Y. Basal cell carcinoma with sebaceous differentiation. Am J Dermatopathol 2004;26:
- 9. Thiboutot D. Regulation of human sebaceous glands. J Invest Dermatol 2004;123:1-12.
- 10. Plewig G, Kligman AM. Proliferative activity of the sebaceous glands of the aged. J Invest Dermatol 1978;70:314-7.
- 11. James WD, Berger TG, Elston DM. Andrews' diseases of the skin: clinical dermatology. Philadelphia: Elsevier Health Sciences; 2005.
- 12. Ju HY, Kim HS, Kim HO, Park YM. Sebaceous hyperplasia of the penile shaft. J Eur Acad Dermatol Venereol 2009;23:443-4.
- 13. Daley TD. Intraoral sebaceous hyperplasia. Diagnostic criteria. Oral Surg Oral Med Oral Pathol 1993;75:343-7.
- 14. Massry GG, Holds JB, Kincaid MC, Patrinely JR. Sebaceous gland hyperplasia of the caruncle. Ophthal Plast Reconstr Surg 1995;11:32-6.
- 15. De La Pava S, Pickren JW. Ectopic sebaceous glands in the esophagus. Arch Pathol 1962;73:397-9.
- 16. Kim YS, Jin SY, Shim CS. Esophageal ectopic sebaceous glands. Clin Gastroenterol Hepatol 2007;5:A23.
- 17. Dent CD, Hunter WE, Svirsky JA. Sebaceous gland hyperplasia: case report and literature review. J Oral Maxillofac Surg 1995;53:936-8.
- 18. Shafer WG. Textbook of oral pathology. Philadelphia: WB Saunders; 1983.
- 19. Lazar AJ, Lyle S, Calonje E. Sebaceous neoplasia and Torre-Muir syndrome. Curr Diagn Pathol 2007;13:301-19.
- 20. Unna P. Die Histopathologie der Hautkankheite. Berlin: Verlag A. Hirschfeld; 1874.
- 21. Kumar P, Barton SP, Marks R. Tissue measurements in senile sebaceous gland hyperplasia. Br J Dermatol 1988;118:397-402.
- 22. Ma HJ, Zhao G, Wang YX. Sebaceous hyperplasia of the scrotum in an adolescent boy. Pediatr Dermatol 2007;24:340-2.
- 23. Hogan DJ. Sebaceous hyperplasia of the chest. Int J Dermatol 1991:30:306.
- 24. Zaballos P, Ara M, Puig S, Malvehy J. Dermoscopy of sebaceous hyperplasia. Arch Dermatol 2005;141:808.
- 25. Oztas P, Polat M, Oztas M, Alli N, Ustun H. Bonbon toffee sign: a new dermatoscopic feature for sebaceous hyperplasia. J Eur Acad Dermatol Venereol 2008;22:1200-2.

- 26. Kato N, Yasuoka A. "Giant" senile sebaceous hyperplasia. J Dermatol 1992;19:238-41.
- 27. de Berker DA, Taylor AE, Quinn AG, Simpson NB. Sebaceous hyperplasia in organ transplant recipients: shared aspects of hyperplastic and dysplastic processes? J Am Acad Dermatol 1996:35:696-9.
- 28. Pochi PE, Strauss JS, Downing DT. Age-related changes in sebaceous gland activity. J Invest Dermatol 1979;73:108-11.
- 29. Kumar P, Marks R. Sebaceous gland hyperplasia and senile comedones: a prevalence study in elderly hospitalized patients. Br J Dermatol 1987;117:231-6.
- 30. Sehgal VN, Bajaj P, Jain S. Sebaceous hyperplasia in youngsters. J Dermatol 1999;26:619-20.
- 31. Oh ST, Kwon HJ. Premature sebaceous hyperplasia in a neonate. Pediatr Dermatol 2007;24:443-5.
- 32. Luderschmidt C, Plewig G. Circumscribed sebaceous gland hyperplasia: autoradiographic and histoplanimetric studies. J Invest Dermatol 1978;70:207-9.
- 33. Salim A, Reece SM, Smith AG, Harrison D, Ramsay HM, Harden PN, et al. Sebaceous hyperplasia and skin cancer in patients undergoing renal transplant. J Am Acad Dermatol 2006:55:878-81.
- 34. Walther T, Hohenleutner U, Landthaler M. Sebaceous gland hyperplasia as a side effect of cyclosporin A. Treatment with the CO2 laser [in German]. Dtsch Med Wochenschr 1998;123:
- 35. Boschnakow A, May T, Assaf C, Tebbe B. Zouboulis ChC. Ciclosporin A-induced sebaceous gland hyperplasia. Br J Dermatol 2003;149:198-200.
- 36. Short KA, Williams A, Creamer D, Fuller LC. Sebaceous gland hyperplasia, human immunodeficiency virus and highly active anti-retroviral therapy. Clin Exp Dermatol 2008;33:354-5.
- 37. Fuciarelli K, Cohen PR. Sebaceous hyperplasia: a clue to the diagnosis of dermatofibroma. J Am Acad Dermatol 2001;44:
- 38. Reguena L, Roo E, Sanchez Yus E. Plate-like sebaceous hyperplasia overlying dermatofibroma. J Cutan Pathol 1992;
- 39. Davis TT, Calilao G, Fretzin D. Sebaceous hyperplasia overlying a dermatofibroma. Am J Dermatopathol 2006;28:155-7.
- 40. Dalziel K, Marks R. Hair follicle-like change over histiocytomas. Am J Dermatopathol 1986;8:462-6.
- 41. Schoenfeld RJ. Epidermal proliferations overlying histiocytomas. Arch Dermatol 1964;90:266-70.
- 42. Ito M, Motoyoshi K, Suzuki M, Sato Y. Sebaceous gland hyperplasia on rabbit pinna induced by tetradecane. J Invest Dermatol 1985;85:249-54.
- 43. Rice JM, Anderson LM. Sebaceous adenomas with associated epidermal hyperplasia and papilloma formation as a major type of tumor induced in mouse skin by high doses of carcinogens. Cancer Lett 1986;33:295-306.
- 44. Donati P, Muscardin LM, Maini A. Juxtaclavicular beaded lines: a malformative condition affecting sebaceous glands. Dermatology 2000;200:283.
- 45. del Rio E. Juxtaclavicular beaded lines are a universal condition arranged along tension lines. Dermatology 1998;197:94-5.
- 46. Finan MC, Apgar JT. Juxta-clavicular beaded lines: a subepidermal proliferation of sebaceous gland elements. J Cutan Pathol 1991;18:464-8.
- 47. Fernandez N, Torres A. Hyperplasia of sebaceous glands in a linear pattern of papules. Report of four cases. Am J Dermatopathol 1984;6:237-43.
- 48. Vergara G, Belinchon I, Silvestre JF, Albares MP, Pascual JC. Linear sebaceous gland hyperplasia of the penis: a case report. J Am Acad Dermatol 2003;48:149-50.

- 49. Schirren CG, Jansen T, Lindner A, Kind P, Plewig G. Diffuse sebaceous gland hyperplasia. A case report and an immunohistochemical study with cytokeratins. Am J Dermatopathol 1996;18:296-301.
- 50. Dupre A, Bonafe JL, Lamon P. Functional familial sebaceous hyperplasia of the face and premature sebaceous gland hyperplasia: a new and unique entity. J Am Acad Dermatol 1983:9:768-9.
- 51. Sethuraman G, Malhotra A, Khaitan BK, Verma KK, Sharma VK, Das AK, et al. Pubertal giant sebaceous hyperplasia over the nose. Clin Exp Dermatol 2005;30:585-6.
- 52. Kudoh K, Hosokawa M, Miyazawa T, Tagami H. Giant solitary sebaceous gland hyperplasia clinically simulating epidermoid cyst. J Cutan Pathol 1988;15:396-8.
- 53. Czarnecki DB, Dorevitch AP. Giant senile sebaceous hyperplasia. Arch Dermatol 1986;122:1101.
- 54. Uchiyama N, Yamaji K, Shindo Y. Giant solitary sebaceous gland hyperplasia on the frontal region. Dermatologica 1990;181:60-1.
- 55. Bhawan J, Calhoun J. Premature sebaceous gland hyperplasia. J Am Acad Dermatol 1983;8:136.
- 56. Choi MJ, Kim JW, Koh BK. Solitary premature sebaceous hyperplasia associated with acneiform eruption. Acta Derm Venereol 2004;84:483-4.
- 57. Weisshaar E, Schramm M, Gollnick H. Familial nevoid sebaceous gland hyperplasia affecting three generations of a family. Eur J Dermatol 1999;9:621-3.
- 58. Butterworth T, Johnson WC. Juxta-clavicular beaded lines. Arch Dermatol 1974;110:891-3.
- 59. Lee SE, Kim YC, Lee SH. Juxta-clavicular beaded lines. J Dermatol 2007:34:407-9.
- 60. Schwartz RA, Torre DP. The Muir-Torre syndrome: a 25-year retrospect. J Am Acad Dermatol 1995;33:90-104.
- 61. Schwartz RA, Flieger DN, Saied NK. The Torre syndrome with gastrointestinal polyposis. Arch Dermatol 1980;116:312-4.
- 62. Muir EG, Bell AJ, Barlow KA. Multiple primary carcinomata of the colon, duodenum, and larynx associated with keratoacanthomata of the face. Br J Surg 1967;54:191-5.
- 63. Torre D. Multiple sebaceous tumors. Arch Dermatol 1968;98: 549-51.
- 64. Sciallis GF, Winkelmann RK. Multiple sebaceous adenomas and gastrointestinal carcinoma. Arch Dermatol 1974;110:913-6.
- 65. Finan MC, Connolly SM. Sebaceous gland tumors and systemic disease: a clinicopathologic analysis. Medicine (Baltimore) 1984;63:232-42.
- 66. Cohen PR, Kohn SR, Kurzrock R. Association of sebaceous gland tumors and internal malignancy: the Muir-Torre syndrome. Am J Med 1991;90:606-13.
- 67. Richey DF. Aminolevulinic acid photodynamic therapy for sebaceous gland hyperplasia. Dermatol Clin 2007;25:59-65.
- 68. Perrett CM, McGregor J, Barlow RJ, Karran P, Proby C, Harwood CA. Topical photodynamic therapy with methyl aminolevulinate to treat sebaceous hyperplasia in an organ transplant recipient. Arch Dermatol 2006;142:781-2.
- 69. Kim SK, Do JE, Kang HY, Lee ES, Kim YC. Combination of topical 5-aminolevulinic acid-photodynamic therapy with carbon dioxide laser for sebaceous hyperplasia. J Am Acad Dermatol 2007;56:523-4.
- 70. Gold MH, Bradshaw VL, Boring MM, Bridges TM, Biron JA, Lewis TL. Treatment of sebaceous gland hyperplasia by photodynamic therapy with 5-aminolevulinic acid and a blue light source or intense pulsed light source. J Drugs Dermatol 2004:3:S6-9.
- 71. No D, McClaren M, Chotzen V, Kilmer SL. Sebaceous hyperplasia treated with a 1450-nm diode laser. Dermatol Surg 2004;30:382-4.

- 72. Burton CS, Sawchuk WS. Premature sebaceous gland hyperplasia: successful treatment with isotretinoin. J Am Acad Dermatol 1985;12:182-4.
- 73. Grekin RC, Ellis CN. Isotretinoin for the treatment of sebaceous hyperplasia. Cutis 1984;34:90-2.
- 74. Rosian R, Goslen JB, Brodell RT. The treatment of benign sebaceous hyperplasia with the topical application of bichloracetic acid. J Dermatol Surg Oncol 1991;17:876-9.
- 75. Wheeland RG, Wiley MD. Q-tip cryosurgery for the treatment of senile sebaceous hyperplasia. J Dermatol Surg Oncol 1987;
- 76. Bader RS, Scarborough DA. Surgical pearl: intralesional electrodesiccation of sebaceous hyperplasia. J Am Acad Dermatol 2000;42:127-8.
- 77. Landthaler M, Haina D, Waidelich W, Braun-Falco O. A threeyear experience with the argon laser in dermatotherapy. J Dermatol Surg Oncol 1984;10:456-61.
- 78. Schonermark MP, Schmidt C, Raulin C. Treatment of sebaceous gland hyperplasia with the pulsed dye laser. Lasers Surg Med 1997;21:313-6.
- 79. Marsili M, Cockerell CJ, Lyde CB. Hemangioma-associated rhinophyma. Report of a case with successful treatment using carbon dioxide laser surgery. J Dermatol Surg Oncol 1993:19:206-12.
- 80. Jaqueti G, Requena L, Sanchez Yus E. Trichoblastoma is the most common neoplasm developed in nevus sebaceus of Jadassohn: a clinicopathologic study of a series of 155 cases. Am J Dermatopathol 2000;22:108-18.
- 81. Jadassohn J. Bemerkugen zur Histologie der systematisirten Naevi and ueber "Talgdruesen-navi". Arch Derm Syphilol 1895;33:355-94.
- 82. Conner AE, Bryan H. Nevus sebaceous of Jadassohn. Am J Dis Child 1967;114:626-30.
- 83. Mehregan AH, Pinkus H. Life history of organoid nevi. Special reference to nevus sebaceus of Jadassohn. Arch Dermatol 1965;91:574-88.
- 84. Domingo J, Helwig EB. Malignant neoplasms associated with nevus sebaceus of Jadassohn. J Am Acad Dermatol 1979;1:
- 85. Chun K, Vazquez M, Sanchez JL. Nevus sebaceus: clinical outcome and considerations for prophylactic excision. Int J Dermatol 1995;34:538-41.
- 86. Cribier B, Scrivener Y, Grosshans E. Tumors arising in nevus sebaceus: a study of 596 cases. J Am Acad Dermatol 2000;42:
- 87. Santibanez-Gallerani A, Marshall D, Duarte AM, Melnick SJ, Thaller S. Should nevus sebaceus of Jadassohn in children be excised? A study of 757 cases, and literature review. J Craniofac Surg 2003;14:658-60.
- 88. Kazakov DV, Calonje E, Zelger B, Luzar B, Belousova IE, Mukensnabl P, et al. Sebaceous carcinoma arising in nevus sebaceus of Jadassohn: a clinicopathological study of five cases. Am J Dermatopathol 2007;29:242-8.
- 89. Menascu S, Donner EJ. Linear nevus sebaceous syndrome: case reports and review of the literature. Pediatr Neurol 2008; 38:207-10.
- 90. Solomon LM, Esterly NB. Epidermal and other congenital organoid nevi. Curr Probl Pediatr 1975;6:1-56.
- 91. Warnke PH, Hauschild A, Schimmelpenning GW, Terheyden H, Sherry E, Springer IN. The sebaceous nevus as part of the Schimmelpenning-Feuerstein-Mims Syndrome—an obvious phacomatosis first documented in 1927. J Cutan Pathol 2003; 30:470-2.
- 92. Carlson JA, Cribier B, Nuovo G, Rohwedder A. Epidermodysplasia verruciformis-associated and genital-mucosal high-risk

- human papillomavirus DNA are prevalent in nevus sebaceus of Jadassohn. J Am Acad Dermatol 2008;59:279-94.
- 93. Ashinoff R. Linear nevus sebaceus of Jadassohn treated with the carbon dioxide laser. Pediatr Dermatol 1993;10:189-91.
- 94. Kovich O, Hale EK. Nevus sebaceus. Dermatol Online J 2005; 11:16.
- 95. Dierickx CC, Goldenhersh M, Dwyer P, Stratigos A, Mihm M, Anderson RR. Photodynamic therapy for nevus sebaceus with topical delta-aminolevulinic acid. Arch Dermatol 1999; 135:637-40.
- 96. Lever W. Sebaceous adenoma, review of literature and report of a case. Arch Derm Syphilol 1948;57:102-11.
- 97. Orlian Al, Salman L, Reddi T, Yamane GM, Chaudhry AP. Sebaceous adenoma of the oral mucosa. J Oral Med 1987;42:
- 98. Epker BN, Henny FA. Intra-oral sebaceous gland adenoma. Cancer 1971;27:987-1000.
- 99. Akhtar S, Oza KK, Khan SA, Wright J. Muir-Torre syndrome: case report of a patient with concurrent jejunal and ureteral cancer and a review of the literature. J Am Acad Dermatol 1999:41:681-6.
- 100. Singh RS, Grayson W, Redston M, Diwan AH, Warneke CL, McKee PH, et al. Site and tumor type predicts DNA mismatch repair status in cutaneous sebaceous neoplasia. Am J Surg Pathol 2008;32:936-42.
- 101. Pinkus H. Pathobiology of the pilary complex. Jap J Dermatol (Series B) 1967;77:304-30.
- 102. Schwartz RA. Keratoacanthoma. J Am Acad Dermatol 1994; 30:1-19.
- 103. Smith P. Multiple sebaceous papillomas. Proc R Soc Med 1958;51:709-10.
- 104. Urban FH, Winkelmann RK. Sebaceous malignancy. Arch Dermatol 1961;84:63-72.
- 105. Rothko K, Farmer ER, Zeligman I. Superficial epithelioma with sebaceous differentiation. Arch Dermatol 1980;116:329-31.
- 106. Steffen C. Mantleoma. A benign neoplasm with mantle differentiation. Am J Dermatopathol 1993;15:306-10.
- 107. Sachez Yus E, Requena L, Simon P, del Rio E. Sebomatricoma: a unifying term that encompasses all benign neoplasms with sebaceous differentiation. Am J Dermatopathol 1995;17: 213-21.
- 108. Misago N, Narisawa Y. Sebaceous neoplasms in Muir-Torre syndrome. Am J Dermatopathol 2000;22:155-61.
- 109. Bolognia JL, Jorizzo JL, Rapini RP, Callen JP, Horn TD, Mancini AJ, et al. Dermatology. 2nd ed. St Louis: Mosby; 2008.
- 110. Ackerman AB, Reddy VB, Soyer HP. Neoplasms with follicular differentiation (Ackerman's histologic diagnosis of neoplastic skin diseases: a method by pattern analysis), 2nd revised ed. Philadelphia: Ardor Scribendi; 2001.
- 111. Foucar K, Rosen T, Foucar E, Cochran RJ. Fibrofolliculoma: a clinicopathologic study. Cutis 1981;28:429-32.
- 112. Boniuk M, Zimmerman LE. Sebaceous carcinoma of the eyelid, eyebrow, caruncle and orbit. Int Ophthalmol Clin 1972;12:225-57.
- 113. Wick MR, Goellner JR, Wolfe JT 3rd, Su WP. Adnexal carcinomas of the skin. II. Extraocular sebaceous carcinomas. Cancer 1985:56:1163-72.
- 114. Jakobiec F. Sebaceous tumors of the ocular adnexa. Philadelphia: WB Saunders; 2000.
- 115. Shields JA, Demirci H, Marr BP, Eagle RC Jr, Shields CL. Sebaceous carcinoma of the ocular region: a review. Surv Ophthalmol 2005;50:103-22.
- 116. Buitrago W, Joseph AK. Sebaceous carcinoma: the great masquerader: emerging concepts in diagnosis and treatment. Dermatol Ther 2008;21:459-66.

- 117. Ozdal PC, Codère F, Callejo S, Caissie AL, Burnier MN. Accuracy of the clinical diagnosis of chalazion. Eye 2004;18:135-8.
- 118. Wright P, Collin RJ, Garner A. The masquerade syndrome. Trans Ophthalmol Soc U K 1981;101(part 2):244-50.
- 119. Brownstein S, Codere F, Jackson WB. Masquerade syndrome. Ophthalmology 1980;87:259-62.
- 120. Rao NA, Hidayat AA, McLean IW, Zimmerman LE. Sebaceous carcinomas of the ocular adnexa: a clinicopathologic study of 104 cases, with five-year follow-up data. Hum Pathol 1982;13:
- 121. Sugiki H, Ansai S, Imaizumi T, Hozumi Y, Kondo S. Ocular sebaceous carcinoma. Two unusual cases, and their histochemical and immunohistochemical findings. Dermatology 1996:192:364-7.
- 122. Sinard JH. Immunohistochemical distinction of ocular sebaceous carcinoma from basal cell and squamous cell carcinoma. Arch Ophthalmol 1999;117:776-83.
- 123. Dogru M, Matsuo H, Inoue M, Okubo K, Yamamoto M. Management of eyelid sebaceous carcinomas. Ophthalmologica 1997;211:40-3.
- 124. Harvey JT, Anderson RL. The management of meibomian gland carcinoma. Ophthalmic Surg 1982;13:56-61.
- 125. Mandreker S, Pinto RW, Usgaonkar U. Sebaceous carcinoma of the eyelid with metastasis to the parotid region: diagnosis by fine needle aspiration cytology. Acta Cytol 1997;41:1636-7.
- 126. Khan JA, Doane JF, Grove AS Jr. Sebaceous and meibomian carcinomas of the eyelid. Recognition, diagnosis, and management. Ophthal Plast Reconstr Surg 1991;7:61-6.
- 127. Ginsberg J. Present status of meibomian gland carcinoma. Arch Ophthalmol 1965:73:271-7.
- 128. Doxanas MT, Green WR. Sebaceous gland carcinoma. Review of 40 cases. Arch Ophthalmol 1984;102:245-9.
- 129. Tan KC, Lee ST, Cheah ST. Surgical treatment of sebaceous carcinoma of eyelids with clinico-pathological correlation. Br J Plast Surg 1991;44:117-21.
- 130. Seenu V, Misra MC, Khazanchi RK, Goel AK, Prakash MB. An eyelid swelling with a parotid mass. Postgrad Med J 1997;73:
- 131. Boniuk M, Zimmerman LE. Sebaceous carcinoma of the eyelid, eyebrow, caruncle, and orbit. Trans Am Acad Ophthalmol Otolaryngol 1968;72:619-42.
- 132. Ni C, Searl SS, Kuo PK, Chu FR, Chong CS, Albert DM. Sebaceous cell carcinomas of the ocular adnexa. Int Ophthalmol Clin 1982;22:23-61.

- 133. Zurcher M, Hintschich CR, Garner A, Bunce C, Collin JR. Sebaceous carcinoma of the eyelid: a clinicopathological study. Br J Ophthalmol 1998;82:1049-55.
- 134. Snow SN, Larson PO, Lucarelli MJ, Lemke BN, Madjar DD. Sebaceous carcinoma of the eyelids treated by mohs micrographic surgery: report of nine cases with review of the literature. Dermatol Surg 2002;28:623-31.
- 135. Shields JA, Demirci H, Marr BP, Eagle RC Jr, Shields CL. Sebaceous carcinoma of the eyelids: personal experience with 60 cases. Ophthalmology 2004;111:2151-7.
- 136. Muqit MM, Roberts F, Lee WR, Kemp E. Improved survival rates in sebaceous carcinoma of the eyelid. Eye 2004;18: 49-53.
- 137. Nelson BR, Hamlet KR, Gillard M, Railan D, Johnson TM. Sebaceous carcinoma. J Am Acad Dermatol 1995;33:1-15.
- 138. Bailet JW, Zimmerman MC, Arnstein DP, Wollman JS, Mickel RA. Sebaceous carcinoma of the head and neck. Case report and literature review. Arch Otolaryngol Head Neck Surg 1992; 118:1245-9.
- 139. Spencer JM, Nossa R, Tse DT, Sequeira M. Sebaceous carcinoma of the eyelid treated with Mohs micrographic surgery. J Am Acad Dermatol 2001;44:1004-9.
- 140. Conill C, Toscas I, Morilla I, Mascaro JM. Radiation therapy as a curative treatment in extraocular sebaceous carcinoma. Br J Dermatol 2003;149:441-2.
- 141. Kruse R, Rutten A, Hosseiny-Malayeri HR, Bisceglia M, Friedl W, Propping P, et al. "Second hit" in sebaceous tumors from Muir-Torre patients with germline mutations in MSH2: allele loss is not the preferred mode of inactivation. J Invest Dermatol 2001;116:463-5.
- 142. Kruse R, Rutten A, Lamberti C, Hosseiny-Malayeri HR, Wang Y, Ruelfs C, et al. Muir-Torre phenotype has a frequency of DNA mismatch-repair-gene mutations similar to that in hereditary nonpolyposis colorectal cancer families defined by the Amsterdam criteria. Am J Hum Genet 1998;63:63-70.
- 143. Abbott JJ, Hernandez-Rios P, Amirkhan RH, Hoang MP. Cystic sebaceous neoplasms in Muir-Torre syndrome. Arch Pathol Lab Med 2003;127:614-7.
- 144. Rutten A, Burgdorf W, Hugel H, Kutzner H, Hosseiny-Malayeri HR, Friedl W, et al. Cystic sebaceous tumors as marker lesions for the Muir-Torre syndrome: a histopathologic and molecular genetic study. Am J Dermatopathol 1999;21:405-13.
- 145. Lachiewicz AM, Wilkinson TM, Groben P, Ollila DW, Thomas NE. Muir-Torre syndrome. Am J Clin Dermatol 2007;8:315-9.