

Dermatopathology 2018;5:79-85

DOI: 10.1159/000488585 Received: February 20, 2018 Accepted: March 2, 2018 Published online: June 7, 2018 © 2018 The Author(s) Published by S. Karger AG, Basel www.karger.com/dpa



This article is licensed under the Creative Commons Attribution-NonCommercial-NoDerivatives 4.0 International License (CC BY-NC-ND) (http://www.karger.com/Services/OpenAccessLicense). Usage and distribution for commercial purposes as well as any distribution of modified material requires written permission.

Review

Cutaneous Adnexal Cysts Revisited: What We Know and What We Think We Know

Gürkan Kaya^a Jean-Hilaire Saurat^b

^aDepartment of Dermatology, University Hospital of Geneva, Geneva, Switzerland;

Keywords

 $Cutaneous\ cysts\cdot Classification\cdot Cytokeratin$

Abstract

Cutaneous cysts have been classified by dermatopathologists in many different ways. Here, we propose a novel classification of cutaneous adnexal cysts according to their origin in the folliculosebaceous unit and the sweat glands. By examining the lining of the cystic structure, its origin can be easily identified. Epidermal cysts have an epithelial wall containing a granular layer with lamellar keratinization, indicating an infundibular origin. Tricholemmal cysts have an undulating epithelial wall with no granular layer and a compact keratinization, showing an isthmic origin. In steatocystoma, dermoid cyst, and folliculosebaceous hamartoma, the epithelial lining shows a crenulated appearance which is seen in the sebaceous duct. Hidrocystoma shows the characteristic cuboidal epithelial lining of sweat glands with decapitation secretion in its apocrine forms. The hair matrix cyst wall is composed of basaloid cells maturing to squamoid cells, as seen in the normal hair matrix and shadow cells in the lumen. Metabolizing acquired dioxin-induced skin hamartoma (MADISH) is a cystic lesion with lamellar keratinization, and no sebaceous glands. The classification proposed here aims to simplify the complexity of cutaneous adnexal cysts, and to facilitate a better understanding of the origin of cystic lesions of the skin. © 2018 The Author(s)

Published by S. Karger AG, Basel

Gürkan Kaya Departments of Dermatology & Clinical Pathology University Hospital of Geneva 4, rue Gabrielle-Perret-Gentil, CH–1211 Geneva (Switzerland) E-Mail guerkan.kaya@hcuge.ch and/or gkaya@hcuge.ch



^bDepartment of Pharmacology and Toxicology, University of Geneva, Geneva, Switzerland



Table 1. Classification of cutaneous cysts according to Weedon [1]

Dermatopathology 2018;5:79–85

DOI: 10.1159/000488585

© 2018 The Author(s). Published by S. Karger AG, Basel www.karger.com/dpa

Kaya and Saurat: Cutaneous Adnexal Cysts Revisited

Appendageal cysts

Epidermal (infundibular) cyst

HPV-related epidermal cysts

Proliferating epidermal cyst

Tricholemmal (sebaceous, isthmus-catagen) cyst

Proliferating and malignant tricholemmal cyst

Onycholemmal cyst

Malignant onycholemmal cyst

Hybrid cyst

Hair matrix cyst

Cystic panfolliculoma

Pigmented follicular cyst

Cutaneous keratocyst

Vellus hair cvst

Steatocytoma multiplex

Milium

Comedo/comedonal cyst

Eccrine hidrocystoma

Apocrine hidrocystoma

This classification is taken from chapter 16: "Cysts, Sinuses and Pits" [1].

Table 2. Classification of cutaneous cysts according to McKee [2]

Table 2. Classification of cutaneous cysts according to McKee [2]

Follicular

Epidermoid cyst

Proliferating epidermoid cyst

Hybrid cyst

Verrucous cyst

Epidermoid cyst of the sole

Comedonal cyst

Milia

Trichilemmal cyst

Vellus hair cysts

Dermoid cysts

Cutaneous mature cystic teratoma

Glandular

Bronchogenic cysts

Thyroglossal duct cyst

Brachial cyst

Cervical thymic cyst

Cutaneous ciliated cyst

Median raphe cyst

This classification is taken from chapter 30: "Cutaneous Cysts" [2].

Historical Classification

Cutaneous cysts have been classified differently by various authors in major dermatopathology textbooks (Tables 1–4). Weedon [1] classifies them as appendageal, developmental, miscellaneous, or lymphatic (Table 1). The classification by McKee [2] includes follicular and glandular cysts (Table 2). Rapini [3] did not make a subclassification of cutaneous cysts



Table 3. Classification of skin cysts according to Rapini [3]

Dermatopathology 2018;5:79–85

DOI: 10.1159/000488585 © 2018 The Author(s). Published by S. Karger AG, Basel www.karger.com/dpa

Kaya and Saurat: Cutaneous Adnexal Cysts Revisited

Epidermoid cyst

Pilar cyst

Dermoid cyst

Vellus hair cyst

Steatocystoma

Cervical thymic cyst

Cutaneous ciliated cyst

Thyroglossal duct cyst

Branchial cleft cyst

Bronchogenic cyst

Hidrocystoma

Median raphe cyst of the penis

Auricular pseudocyst

This classification is taken from chapter 19: "Cysts" [3].

(Table 3). Barnhill [4] is the only author cited here who classifies cutaneous cysts according to the types of cells in their wall lining (Table 4).

We propose a novel classification of cutaneous adnexal cysts according to their origin in the folliculosebaceous unit and sweat glands (Table 5; Fig. 1). This classification is in accordance with the cytokeratin expression profile of these cysts (Table 6).

Discussion

Cutaneous cysts have been classified by many prominent dermatopathologists in different ways as explained above. Here, we have proposed a novel classification of cutaneous adnexal cysts according to their origin in the folliculosebaceous unit and sweat glands. By examining the lining of the cystic structure, its origin can be easily identified. Epidermal cysts have an epithelial wall containing a granular layer, and the keratinization through the lumen is lamellar, indicating an infundibular origin (Fig. 2a, b). Tricholemmal cysts have an undulating epithelial wall with no granular layer and a compact keratinization, showing an isthmic origin (Fig. 2c, d). In steatocystoma, dermoid cyst, and folliculosebaceous hamartoma, the epithelial lining shows a crenulated appearance which is seen in the sebaceous duct (Fig. 2e, f, k–n). Hidrocystoma shows the characteristic cuboidal epithelial lining of sweat glands with decapitation secretion in its apocrine form (Fig. 2g, h). The hair matrix cyst wall is composed of basaloid cells maturing to squamoid cells, as seen in the normal hair matrix and shadow cells in the lumen (Fig. 2i, j). Metabolizing acquired dioxin-induced skin hamartoma (MADISH) is a cystic lesion with no sebaceous glands, and shows lamellar keratinization [5, 6] (Fig. 2o, p).

The cytokeratin expression pattern is also consistent with the origin of the cyst. For example, the sebaceous-duct keratin, CK17, is expressed in steatocystoma, dermoid cyst, and folliculosebaceous hamartoma. Epidermal cysts express CK10 as do tricholemmal cysts, which also express CK17. Eccrine and apocrine hidrocystomas show broader expression of cytokeratins (CK1, CK5, CK7, CK8, CK10, CK14, CK18, and CK19). CK16 is only expressed by folliculosebaceous hamartoma [7–9]. In MADISH, as in folliculosebaceous hamartoma, CK15 is expressed (Table 6). The hair matrix cyst, often diagnosed as a part of a follicular hybrid cyst (e.g., epidermal and/or tricholemmal cyst) does not express any cytokeratins [10]; however, the wall of the cyst shows a strong positivity for β -catenin [11].





Table 4. Classification of cutaneous cysts according to Barnhill [4]

Dermatopathology 2018;5:79–85

DOI: 10.1159/000488585

© 2018 The Author(s). Published by S. Karger AG, Basel www.karger.com/dpa

Kaya and Saurat: Cutaneous Adnexal Cysts Revisited

Epithelial-lined cysts

Stratified squamous

Epidermoid (infundibular) cyst

Pilar (tricholemmal) cyst

Vellus hair cyst

Milia

Follicular hybrid cyst

Pigmented follicular cyst

Stratified squamous with components in cyst wall

Steatocystoma (simplex and multiplex)

Dermoid cyst

Thymic cyst

Cuboidal

Eccrine hidrocystoma

Apocrine hidrocystoma

Mixed squamous and nonsquamous ciliated

Bronchogenic cyst

Brachial cleft cyst

Thyroglossal duct cyst

Cutaneous ciliated cyst

Ciliated cyst of vulva

Omphalomesenteric cyst

Pseudostratified columnar

Median raphe cyst

Cysts not lined by an epithelium

Digital mucous cyst

Mucocele

Metaplastic synovial cyst

Pilonidal cyst

Pseudocyst of auricle

New entities

Proliferating epithelial cyst

This classification is taken from chapter 25: "Cutaneous Cysts and Related Lesions (Table 25-1: Classification of cutaneous cysts)" [4].

Table 5. Our proposed novel classification of cutaneous adnexal cysts

Cysts with infundibular epithelial wall

Epidermal (infundibular) cyst

Comedon

Milia

Vellus hair cyst

Cysts with isthmic epithelial wall

Tricholemmal cyst

Cysts with sebaceous duct epithelial wall

Steatocystoma

Cutaneous keratocyst

Cysts with glandular epithelial wall

Eccrine/apocrine hidrocystoma

Cysts with hair matrix epithelial wall

Hair matrix (pilomatrical) cyst

Hamartomatous cysts

Dermoid cyst

Folliculosebaceous hamartoma

MADISH (metabolizing acquired dioxin-induced skin hamartoma)



Dermatopathology 2018;5:79–85		
DOI: 10.1159/000488585	© 2018 The Author(s). Published by S. Karger AG, Basel	
	www.karger.com/dpa	

Kaya and Saurat: Cutaneous Adnexal Cysts Revisited

Table 6. Cytokeratin expression of different cutaneous adnexal cysts (see Table 5)

	CK1	CK5	CK7	CK8	CK10	CK14	CK15	CK16	CK17	CK18	CK19
Epidermal cyst					+						
Vellus hair cyst	+				+				+		
Tricholemmal cyst					+				+		
Steatocystoma					+				+		
Hidrocystoma eccrine	+	+			+	+					
Hidrocystoma apocrine			+	+						+	+
Dermoid cyst	+				+	+			+		
Folliculosebaceous											
hamartoma	+				+		+	+	+		
MADISH							+				

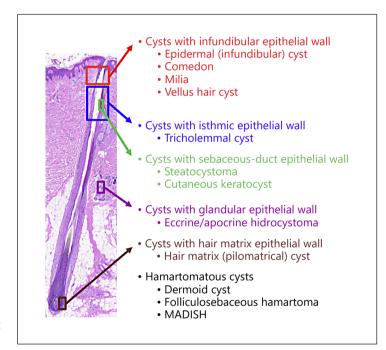

Fig. 1. Proposed novel classification of cutaneous adnexal cysts according to their origin in the folliculosebaceous unit and sweat glands.

The follicular stem cell marker Lrig1 is expressed at the isthmic region of the human folliculosebaceous unit [12], and the activation of β -catenin in Lrig1-positive stem cells gives rise to cystic proliferations that are reminiscent of MADISH in mice [13].

Trichoblastic infundibular cyst, cystic trichoblastoma, cystic panfolliculoma, dermoid cyst with basaloid proliferations, folliculosebaceous cystic hamartoma, and BCC occurring in infundibular cysts have also been classified differentially [14]. Recently, cutaneous keratocyst and steatocystoma, unified as sebaceous-duct cyst, have been proposed to be a hamartoma resembling the sebaceous duct [15, 16].

The classification proposed here aims to simplify the complexity of cutaneous adnexal cysts and facilitate a better understanding of the origin of the cystic lesions of the skin.

Dermatopathology 2018;5:79–85

DOI: 10.1159/000488585 © 2018 The

© 2018 The Author(s). Published by S. Karger AG, Basel www.karger.com/dpa

Kaya and Saurat: Cutaneous Adnexal Cysts Revisited

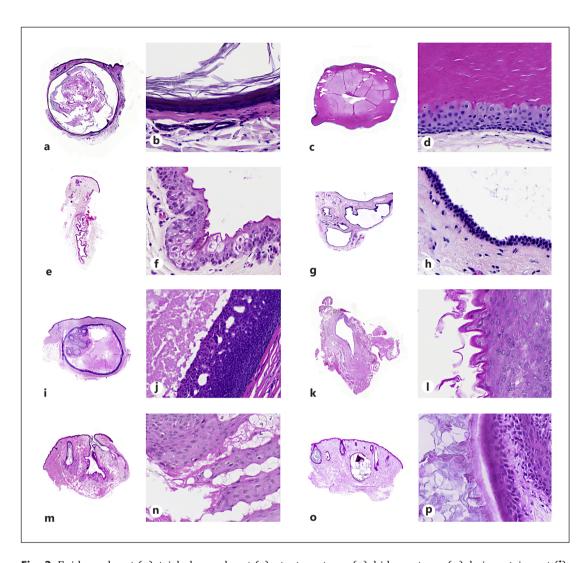

Fig. 2. Epidermal cyst (\mathbf{a}), tricholemmal cyst (\mathbf{c}), steatocystoma (\mathbf{e}), hidrocystoma (\mathbf{g}), hair matrix cyst (\mathbf{i}), dermoid cyst (\mathbf{k}), folliculosebaceous hamartoma (\mathbf{m}), and MADISH (\mathbf{o}). ×1. Close-up of sections shows the epithelial lining with a granular layer and lamellar keratinization (\mathbf{b} , \mathbf{p}), undulation and tricholemmal keratinization with no granular layer (\mathbf{d}), crenulation with sebaceous-duct-type keratinization (\mathbf{f} , \mathbf{l} , \mathbf{n}), cuboidal cells with apocrine-type secretion (\mathbf{h}), and basaloid cells with maturation to squamoid cells (\mathbf{j}). ×40.

Disclosure Statement

The authors have no conflict of interest to declare.

References

- 1 Weedon D: Weedon's Skin Pathology, ed 3. London, Churchill Livingstone, 2010.
- 2 McKee PH (ed): McKee's Pathology of the Skin, ed 4. Edinburgh, Elsevier/Saunders, 2012.
- 3 Rapini RP: Practical Dermatopathology. Edinburgh, Elsevier/Saunders, 2012.
- 4 Barnhill RL (ed): Dermatopathology, ed 3. New York, McGraw Hill, 2010.
- 5 Saurat JH, Kaya G, Saxer-Sekulic N, Pardo B, Becker M, Fontao L, et al: The cutaneous lesions of dioxin exposure: lessons from the poisoning of V. Yushchenko. Toxicol Sci 2012;125:310–317.





Dermatopathology 2018;5:79–85			
DOI: 10.1159/000488585	© 2018 The Author(s). Published by S. Karger AG, Basel		
	www.karger.com/dpa		

Kaya and Saurat: Cutaneous Adnexal Cysts Revisited

- 6 Fabbrocini G, Kaya G, Caseiro Silverio P, De Vita V, Kaya A, Fontao F, et al: Aryl hydrocarbon receptor activation in acne vulgaris skin: a case series from the region of Naples, Italy. Dermatology 2015;231:334–338.
- 7 Kurokawa I, Nishijima S, Kusumoto K, Senzaki H, Shikata N, Tsubura A: Cytokeratin expression in steato-cystoma multiplex. Br J Dermatol 2002;146:534–536.
- 8 Tomková H, Fujimoto W, Arata J: Expression of keratins (K10 and K17) in steatocystoma multiplex, eruptive vellus hair cysts, and epidermoid and trichilemmal cysts. Am J Dermatopathol 1997;19:250–253.
- 9 Kurokawa I, Nishimura K, Hakamada A, Isoda K, Yamanaka K, Mizutani H, Tsubura A: Cutaneous dermoid cyst: cytokeratin and filaggrin expression suggesting differentiation towards follicular infundibulum and mature sebaceous gland. Oncol Rep 2006;16:295–299.
- 10 Tsuji N, Kurokawa I, Tokime K, Omoto Y, Senba Y, Habe K, et al: Epidermal cyst with pilomatricoma (follicular hybrid cyst): immunohistochemical study with epithelial keratins and filaggrin. J Dermatol 2010;37:922–925.
- 11 Rodins K, Baillie L: Hybrid follicular cyst (pilomatrical and infundibular) arising within a sebaceous nevus. Pediatr Dermatol 2012;29:213–216.
- 12 Barnes L, Puenchera J, Saurat JH, Kaya G: Lrig1 and CD44v3 expression in the human folliculosebaceous unit. Dermatology 2015;231:116–118.
- 13 Kretzschmar K, Weber C, Driskell RR, Calonje E, Watt FM: Compartmentalized epidermal activation of β-catenin differentially affects lineage reprogramming and underlies tumor heterogeneity. Cell Rep 2016;14:269–281.
- 14 López-Takegami JC, Wolter M, Löser C, Maiweg C, Jones M, Metze D, Böer-Auer A: Classification of cysts with follicular germinative differentiation. J Cutan Pathol 2016;43:191–199.
- 15 Makhija M: Cutaneous keratocyst and steatocystoma unified as sebaceous duct cyst, a hamartoma resembling the sebaceous duct. Am J Dermatopathol 2015;37:871–873.
- 16 Fernandez-Flores A: On steatocystoma, sebaceous duct cyst, isthmic-anagenic cyst, and CK19. Am J Dermatopathol 2015;37:733–734.