## Panniculitis. Part II. Mostly lobular panniculitis

Luis Requena, MD,<sup>a</sup> and Evaristo Sánchez Yus, MD<sup>b</sup> Madrid, Spain

The second part of our review of panniculitis summarizes the clinicopathologic features of the mostly lobular panniculitides. Erythema induratum of Bazin (nodular vasculitis) represents the most common variant of lobular panniculitis with vasculitis, although controversy persists about the nature of the involved vessels. Mostly lobular panniculitides without vasculitis comprise a series of disparate disorders. These include sclerosing panniculitis that results from chronic venous insufficiency of the lower extremities; panniculitis with calcification of the vessel walls such as calciphylaxis and oxalosis; and inflammatory diseases with crystals within the adipocytes such as sclerema neonatorum, subcutaneous fat necrosis of the newborn, and poststeroid panniculitis. Connective tissue diseases, such as systemic lupus erythematosus and dermatomyositis, pancreatic diseases, and  $\alpha_1$ -antitrypsin deficiency may also show a mostly lobular panniculitis with characteristic histopathologic features. Lobular panniculitis may also be an expression of infections, trauma, or factitial causes involving the subcutaneous fat. Lipoatrophy refers to a loss of subcutaneous fat due to a previous inflammatory process involving the subcutis, and it may be the late-stage lesion of several types of panniculitis. In contrast, lipodystrophy means an absence of subcutaneous fat with no evidence of inflammation and often the process is associated with endocrinologic, metabolic, or autoimmune diseases. Finally, cytophagic histiocytic panniculitis is the term that has been used to describe two different processes: one is inflammatory, a lobular panniculitis, and the other one is neoplastic, a subcutaneous T-cell lymphoma. The only common feature of these two different processes is the presence of cytophagocytosis in the lesions. (J Am Acad Dermatol 2001;45:325-61.)

**Learning objective:** At the completion of this learning activity, participants should be familiar with the pathogenesis, clinical manifestations, histopathologic findings, and treatment options for the most frequent variants of the lobular panniculitides.

# MOSTLY LOBULAR PANNICULITIS WITH VASCULITIS (Table I)

#### Erythema nodosum leprosum

Erythema nodosum leprosum presents with painful erythematous and violaceous nodules, mostly involving the extremities of patients with lepromatous leprosy. The onset of these nodules is accompanied by severe constitutional symptoms. The term *erythema nodosum leprosum* is inadequate because it may easily be confused with authentic erythema nodosum. Erythema nodosum leprosum is mostly an immune complex–mediated vasculitis involving the dermis. In some instances, however, the inflammatory process extends to the subcutaneous fat, involving the small

vessels of the fat lobule, which appear with fibrinoid necrosis of their walls and luminal thrombi.<sup>1,2</sup> Direct immunofluorescence studies reveal deposits of IgG and complement in the walls of the involved vessels.<sup>1</sup>

Erythema nodosum leprosum may be controlled by thalidomide in a dose of 400 mg taken at night.<sup>3</sup> When thalidomide is not available or is contraindicated, clofazimine in a dose of 300 mg daily and prednisone in an initial dose of 30 mg daily have been shown to be helpful, although the response to these drugs is not as dramatic as with thalidomide.

## Lucio's phenomenon

Lucio's phenomenon is another variant of a leprosy reaction that appears in patients with the diffuse form of lepromatous leprosy. It consists of a necrotizing vasculitis, resulting in infarction that causes painful and hemorrhagic ulcers.<sup>4,5</sup> The bouts of cutaneous lesions are accompanied by severe systemic symptoms, and the process may be fatal.

Histopathologically, like erythema nodosum leprosum, Lucio's phenomenon is more a dermal inflammatory process than a panniculitis. Lesions

From Department of Dermatology, Fundación Jiménez Díaz, Universidad Autónoma,<sup>a</sup> and Department of Dermatology, Hospital Clínico San Carlos, Universidad Complutense.<sup>b</sup>

Table I. Histopathologic classification of the mostly lobular panniculitides

With vasculitis

Small vessels

Venules Erythema nodosum leprosum

Lucio's phenomenon

Neutrophilic lobular (pustular) panniculitis associated with

rheumatoid arthritis

Large vessels

Arteries Erythema induratum of Bazin

Crohn's disease

No vasculitis

Few or no inflammatory cells

Necrosis at the center of the lobule

With vascular calcification

With needle-shaped crystals in adipocytes

Lymphocytes predominant

With superficial and deep perivascular dermal infiltrate With lymphoid follicles, plasma cells, and nuclear dust of

lymphocytes

With lymphocytes and plasma cells

Neutrophils predominant

Extensive fat necrosis with saponification of adipocytes

With neutrophils between collagen bundles of deep

reticular dermis

With bacteria, fungi, or protozoa identifiable by

specialized stains With foreign bodies

Histiocytes predominant (granulomatous)

No crystals in adipocytes

With crystals in histiocytes or adipocytes

With cytophagic histiocytes With sclerosis of the septa

Sclerosing panniculitis

Calciphylaxis Oxalosis

Sclerema neonatorum

Cold panniculitis

Lupus panniculitis (lupus erythematosus profundus)

Panniculitis in dermatomyositis

Pancreatic panniculitis  $\alpha_1$ -Antitrypsin deficiency

Infective panniculitis

Factitial panniculitis

Subcutaneous sarcoidosis Traumatic panniculitis

Lipoatrophy

Subcutaneous fat necrosis of the newborn

Poststeroid panniculitis Gout panniculitis

Crystal-storing histiocytosis Cytophagic histiocytic panniculitis

Postirradiation pseudosclerodermatous panniculitis

exhibit a necrotizing vasculitis of the small vessels in the upper and mid dermis that results in ulceration of the epidermis.<sup>5</sup> In addition to the vasculitis, there is a mild perivascular inflammatory infiltrate composed mostly of foamy histiocytes that contain numerous acid-fast bacilli.6 Bacilli may also be demonstrated within the endothelial cells. Occasionally, the process extends deep into the subcutaneous fat, with smallvessel vasculitis in the fat lobules. Usually, cutaneous lesions of Lucio's phenomenon show an inflammatory infiltrate of lesser intensity than those of erythema nodosum leprosum.6

Thalidomide is also used in the treatment of Lucio's phenomenon,3 although the severe recurrent ulceration due to deep subcutaneous vasculitis is often accompanied by systemic vasculitis, and this type of leprosy reaction may be fatal.

## Neutrophilic lobular panniculitis associated with rheumatoid arthritis

To our knowledge, there are only 4 reported cases of this unusual variant of panniculitis. It consists of a neutrophilic lobular panniculitis with vasculitis in patients with rheumatoid arthritis. This variant of panniculitis has been named *pustular* panniculitis,<sup>7-10</sup> which in our opinion is an inaccurate term because the lesions are not pustules but erythematous subcutaneous nodules. Neutrophilic lobular panniculitis with vasculitis is an uncommon variant of panniculitis in patients with rheumatoid arthritis because these patients present classic erythema nodosum as the most frequent form of panniculitis.

Clinically, the 4 described patients with this uncommon variant of panniculitis were middle-aged women with long-standing rheumatoid arthritis. The cutaneous lesions appeared suddenly in the form of painful subcutaneous erythematous nodules on the posterior aspect of the lower legs.7-10 In some of the patients, ulceration with discharge of liquefied fat occurred.

Histopathologic examination of the lesions showed a mostly lobular panniculitis, with severe necrosis of the adipocytes in the fat lobule and an inflammatory infiltrate composed of neutrophils, foamy histiocytes, and multinucleated giant cells. Small cystic spaces lined by amorphous eosinophilic material were seen in some cases as an early expression of lipomembranous or membranocystic panniculitis. 10 Focally, features suggestive of leukocytoclastic vasculitis such as nuclear dust and neutrophils in perivascular arrangement were seen, although no fibrin deposits in the vessel walls or unquestionable leukocytoclastic vasculitis could be demonstrated. One of these 4 patients with neutrophilic lobular panniculitis and rheumatoid arthritis also had leukocytoclastic vasculitis involving the blood vessels of the papillary dermis.8

Because only a few patients with this rare variant of panniculitis have been described, it is difficult to evaluate the response to different treatments. In one patient with neutrophilic lobular panniculitis and rheumatoid arthritis, a course of dapsone was initiated, but it was discontinued after 6 weeks because of a drop in the patient's hematocrit. Shortly after the dapsone was discontinued, the nodular eruption on the lower extremities resolved. 10

## Erythema induratum of Bazin (nodular vasculitis)

Currently, the terms erythema induratum of Bazin and nodular vasculitis are used as synonyms by most authors to describe the most common form of lobular panniculitis with vasculitis. However, this has not always been the case. This form of panniculitis was described by Bazin<sup>11</sup> in 1861, as subcutaneous indurated erythematous plaques appearing mainly on the posterior aspects of the lower legs of middle-aged women. He classified the process as one of the "erythematous benign scrofulids," which also included rosacea and chilblains. Bazin used the term "scrofulids" as a descriptive term to refer to deep erythematous nodules, and it seems that he did not consider this panniculitis as a tuberculid. The link between tuberculosis and erythema induratum was emphasized later, around 1900, mostly by French dermatologists who included erythema induratum within the spectrum of the tuberculids. 12 Almost simultaneously, identical clinical cases with no evidence of tuberculosis were reported by English authors, 13,14 which led later to the development of Whitfield's concept of

erythema induratum as nontuberculous in origin. 15 In 1945, Montgomery, O'Leary, and Barker<sup>16</sup> in the United States proposed the term nodular vasculitis for Whitfield's erythema induratum and described its clinical and histopathologic features as different from those of erythema induratum of Bazin. Since then, most popular textbooks of dermatology describe erythema induratum of Bazin, erythema induratum of Whitfield, and nodular vasculitis as 3 different entities.<sup>17</sup> Still some current authors have proposed to keep the name erythema induratum of Bazin for those cases in which an etiologic relationship with tuberculosis is demonstrated and refer to the remainder of cases as nodular vasculitis. In recent years there seems to be a consensus considering erythema induratum of Bazin and nodular vasculitis as the same entity, 18,19 an opinion that we share. Like erythema nodosum, erythema induratum of Bazin (nodular vasculitis) is currently considered to be a reactive disorder related to several etiologic factors, one of which may be tuberculosis, especially in some geographic areas.<sup>20</sup> In our country, tuberculosis is by far the most important etiologic factor for erythema induratum of Bazin (nodular vasculitis), and recent polymerase chain reaction investigations have demonstrated Mycobacterium tuberculosis DNA in 77% of the cutaneous biopsy specimens of patients with this variant of panniculitis.<sup>21</sup> Although the frequency varies from some geographic areas to others, in many countries tuberculosis is still the main etiologic factor for erythema induratum of Bazin (nodular vasculitis).<sup>22-29</sup>

Typical erythema induratum of Bazin (nodular vasculitis) is a disease of middle-aged women in whom erythematous subcutaneous nodules and plaques appear on the posterior aspects of the lower legs (Fig 1). Erythrocyanosis, heavy column-like calves, erythema surrounding follicular pores, and cutis marmorata are frequently associated changes and may be predisposing factors. Although nonulcerated lesions may heal without scarring, often subcutaneous nodules become adherent to the skin surface and ulcerate. Healing of these ulcers is usually a slow process, resulting in atrophic scars that allow retrospective diagnosis in old residual cases. Erythema induratum of Bazin is more frequent in obese women with some degree of venous insufficiency of the lower extremities, and subcutaneous nodules with ulceration develop mostly during cold winter months. Lesions are usually tender but may be indolent or painful only on pressure. The course is protracted and recurrent episodes over years, even decades, are common. Individual lesions tend to involute, but new crops appear at irregular intervals. Patients with erythema induratum of Bazin (nodular vasculitis) are otherwise in good health.

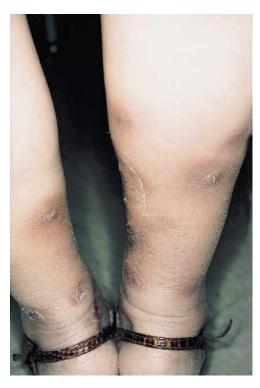

Fig 1. Erythema induratum of Bazin. Erythematous nodules, some of them ulcerated, on posterior aspect of the legs of a middle-aged woman.

Atypical forms of erythema induratum of Bazin (nodular vasculitis) are seen in men, with unilateral lesions, involving shins, thighs, or elsewhere.

From a histopathologic point of view, erythema induratum of Bazin (nodular vasculitis) is mostly a lobular panniculitis (Fig 2). At an early stage, the fat lobules are punctuated throughout by discrete collections of inflammatory cells, mostly neutrophils. There may be extensive necrosis of the adipocytes of the fat lobule. These necrotic adipocytes call for histiocytes that ingest lipid and become foamy. Epithelioid histiocytes, multinucleated giant cells, and lymphocytes contribute to the granulomatous appearance of the inflammatory infiltrate in fully developed lesions of erythema induratum of Bazin (nodular vasculitis). When intense vascular damage is present, extensive areas of caseous necrosis appear and the lesions show all the histopathologic attributes of tuberculosis. Caseous necrosis may extend to the overlying dermis and secondarily involve the epidermis with ulceration and discharge of liquefied necrotic fat.

Controversy persists in the literature about whether or not vasculitis is a histopathologic requirement to establish the diagnosis of erythema induratum of Bazin (nodular vasculitis). Even with vasculitis

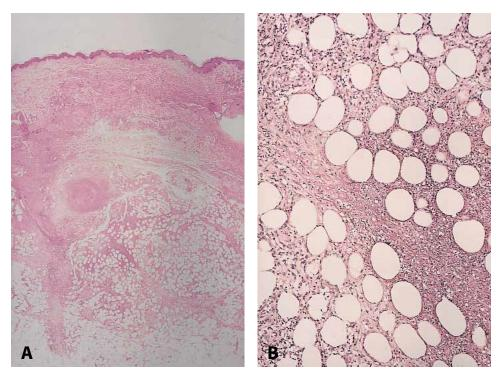

Fig 2. Histopathologic features of erythema induratum of Bazin. A, Low-power view shows a mostly lobular panniculitis. Note involvement of large blood vessel of the upper subcutis. **B**, Higher magnification demonstrated necrosis of the adipocytes at the center of the fat lobule. (**A** and **B**, Hematoxylin-eosin stain; original magnifications:  $\mathbf{A}$ ,  $\times 20$ ;  $\mathbf{B}$ ,  $\times 200$ .)

accepted as a histopathologic criterion, there is no agreement about the nature of the involved vessel. Some investigators believe that the involved vessel in erythema induratum of Bazin (nodular vasculitis) is an artery,30,31 whereas other authors favor a venous involvement,<sup>32</sup> and still others consider that both arteries and veins are involved. 16,33-37 In our experience, veins and venules are the primary affected vessels, whereas arteries are secondarily entrapped within large areas of caseous necrosis of the fat lobule.<sup>38</sup> In a recent series of patients with erythema induratum of Bazin (nodular vasculitis), the lesions were histopathologically classified into two types: focal panniculitis (type I) and diffuse panniculitis (type II). In type I erythema induratum of Bazin (nodular vasculitis) only one artery or a small blood vessel within the fat lobule was involved by neutrophilic vasculitis. In type II erythema induratum of Bazin (nodular vasculitis) several blood vessels of different sizes both in the septa and the fat lobule showed features of neutrophilic vasculitis. Necrosis of the adipocytes and inflammatory response were more intense in type II.<sup>39</sup> In our opinion, this classification is difficult to apply in a particular case and does not have any practical use. In our experience, some cases with all the stereotypical clinicopathologic features of erythema induratum of Bazin (nodular vasculitis), serial sections through the block of a subcutaneous nodule do not demonstrate findings of vasculitis. Therefore we do not consider vasculitis as a sine qua non criterion to establish the diagnosis of erythema induratum of Bazin (nodular vasculitis) when other characteristic findings are present.

In those cases in which there is a strong positive reaction in the Mantoux test<sup>40</sup> or *Mycobacterium* tuberculosis DNA is demonstrated in the cutaneous biopsy specimen by polymerase chain reaction techniques, a full course of 9 months of antituberculosis triple-agent therapy is recommended. 40-47 As with erythema nodosum, potassium iodide has been reported as effective and rapid treatment for erythema induratum of Bazin (nodular vasculitis). 48,49 Supporting bandages, bed rest, and treatment of the venous insufficiency of the lower extremities are also helpful. Nonsteroidal anti-inflammatory drugs may be used to alleviate painful ulcers.

#### Crohn's disease

Crohn's disease involving the skin is usually characterized by abscesses, sinuses, and fistulas on the genital and perianal areas. These lesions are histopathologically characterized by noncaseating granulomas composed of epithelioid histiocytes and involving the full thickness of the dermis with a morphology very similar to that of the bowel disease.<sup>50,51</sup>

When lesions of Crohn's disease involve the lower extremities, they show a clinical appearance similar to erythema nodosum, but histopathologically they consist of noncaseating granulomas involving the septa of subcutaneous fat.52 However, cases of authentic erythema nodosum, with Miescher's radial granulomas in the septa, have also been described in patients with Crohn's disease. In these cases the subcutaneous nodules are usually related to the activity of the bowel disease and regress when the bowel improves.53,54 There are also reports of cutaneous polyarteritis nodosa in patients with Crohn's disease. 55-61

However, the panniculitis included in this section is different from those previously mentioned. In some instances, patients with Crohn's disease present with a mostly lobular panniculitis characterized by noncaseating granulomas within the fat lobules and lymphocytic vasculitis involving the walls of medium-sized vessels at the junction of the dermis and the subcutaneous fat. This variant of lobular panniculitis is described, though not illustrated, in the second edition of the textbook *Histologic Diagnosis* of Inflammatory Skin Diseases by Ackerman et al.<sup>62</sup> We have been unable to find other references to this type of lobular panniculitis in Crohn's disease; therefore it seems to be very rare.

## **MOSTLY LOBULAR PANNICULITIS** WITHOUT VASCULITIS Sclerosing panniculitis

Jorizzo et al,63 in 1991, proposed the term sclerosing panniculitis as the best name to describe a variant of panniculitis previously known by a variety of names, including hypodermitis sclerodermiformis,64 lipodermatosclerosis,65 and lipomembranous change in chronic panniculitis.66 The cutaneous lesions of this disorder consist of woodlike indurated plaques with erythema, edema, telangiectasia, and hyperpigmentation involving the lower legs with a stocking distribution. The condition is usually associated with chronic venous insufficiency, arterial ischemia, and previous episodes of thrombophlebitis. The involved area of the lower extremities resembles an inverted bottle, a deformity secondary to extensive deep fibrosis and sclerosis resulting in atrophy of the subcutaneous fat (Fig 3). In the original description, this process was thought to be an infectious disease related to unusual acid-fast bacteria,64 but subsequent studies failed to identify any bacteria in the cultures of the lesions. Currently, venous insufficiency of the lower extremities is considered to be the main etiologic factor of sclerosing panniculitis. Venous insufficiency leads to sludging in the lobular capillaries, which results in ischemia and necrosis of the central portion of the fat lobule.63

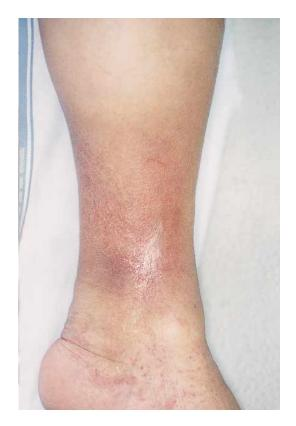

Fig 3. Sclerosing panniculitis resulting in the so-called inverted bottle deformity of the lower leg.

Histopathologic findings in sclerosing panniculitis vary according to the evolution of the lesions. In any stage, changes of stasis dermatitis are present in the superficial dermis, with a proliferation of capillaries and venules in the papillary dermis, fibrosis, and abundant hemosiderin deposition. In the early stages of sclerosing panniculitis, there is sparse inflammatory infiltrate mostly composed of lymphocytes between the collagen bundles of the septa. There are also areas of ischemic necrosis at the center of the fat lobule, manifested as pale, small, anucleated adipocytes. Small lobular vessels appear congested and sometimes there are numerous extravasated erythrocytes, hemosiderin, and necrosis of endothelial cells within the areas of fat necrosis. In later stage lesions, the septa appear thickened and fibrotic, resulting in dramatic atrophy of the subcutaneous fat. The inflammatory infiltrate is composed of lymphocytes, histiocytes, and foamy macrophages. The periphery of the fat lobule often shows lipophagic granuloma with scattered lymphocytes and plasma cells. In late-stage lesions, septal sclerosis is the main histopathologic finding. The fat lobules become small because of lypophagic fat necrosis and there are fatty microcysts with foci of membranocystic changes (Fig 4). These consist of amorphous eosinophilic or amphophilic

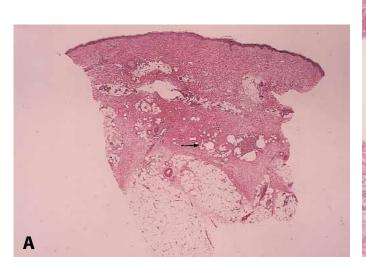

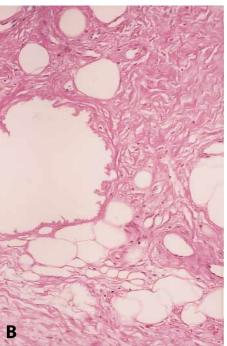

Fig 4. Histopathologic features of sclerosing panniculitis. A, Scanning power shows thickened septa and cystic spaces in the fat lobules. Fat lobule is small and there are congested blood vessels (arrow indicates area enlarged in B). B, Higher magnification demonstrates cystic spaces lined by eosinophilic corrugated membrane, early stage of the so-called lipomembranous or membranocystic change. (A and B, Hematoxylin-eosin stain; original magnifications: A, ×20; B, ×200.)

material, sometimes with corrugated appearance, lining cystic spaces that result from fat necrosis.<sup>66</sup> Lipomembranous or membranocystic fat necrosis is a frequent finding in late-stage lesions of sclerosing panniculitis but is not exclusive to any type of panniculitis. It has been described in long-standing lesions of many variants of lobular panniculitis.<sup>66</sup>

Treatment of sclerosing panniculitis is difficult. In some cases, standard measurements for venous insufficiency of the lower extremities, including compression stockings, have been useful but not curative. Some authors have reported that the anabolic steroid stanozolol improves this condition rapidly and consistently.65

#### **Calciphylaxis**

Calciphylaxis is an uncommon and poorly understood cutaneous process usually associated with chronic renal failure. Its main feature is the calcification of cutaneous vessel walls resulting in necrosis and ulceration. In 1962, Selye<sup>67</sup> described calciphylaxis from a pathogenic point of view as a purely experimental phenomenon observed in an animal model system. He postulated that two steps are required in calciphylaxis: (1) a systemic "sensitization" with one or several agents, such as parathyroid hormone, vitamin D, or a diet with high calcium and phosphorus contents. Nephrotoxic agents would increase the potential of these sensitizer agents.<sup>68</sup> (2) After a "critical period," there is exposure to the appropriate "challenging" agents, such us local trauma, iron salt and various other inorganic metal salts, glucocorticoids, albumin, egg white and yolk, polymixin, 5-hydroxytryptamine and other mast cell releasers, and radiopaque contrast media. 69,70

In humans, calciphylaxis occurs almost exclusively in patients with end-stage chronic renal failure, although rarely patients with normal renal function have been reported.<sup>71</sup> Most of these patients have abnormalities in calcium-phosphorus metabolism, with elevated serum calcium and phosphorus levels, often in the context of the secondary hyperparathyroidism associated with renal failure. However, these tests are normal in some patients with calciphylaxis, supporting the idea that other factors are also involved in the pathogenesis of calciphylaxis. It seems that arterial hypertension and posthemodialysis metabolic alkalosis also predispose patients to calciphylaxis. Vascular calcification of calciphylaxis often persists despite the decrease of the calcium-phosphate products,<sup>72</sup> in contrast to the benign nodular calcification, that appears in patients with chronic renal failure and abnormalities of the calcium-phosphorus metabolism and disappears with normalization of serum calcium and phosphate levels.<sup>73</sup> Functional abnormalities in

either protein C or protein S have been reported in several patients with calciphylaxis, which supports the idea that a preexisting hypercoagulable stage predisposes affected patients to calciphylaxis.<sup>74</sup> However, these proteins are normal in other patients.<sup>67,71</sup> Calciphylaxis has been also described in AIDS patients with renal failure.75

From a clinical point of view, cutaneous lesions of calciphylaxis usually appear in patients with endstage renal disease undergoing hemodialysis or after kidney transplantation. Skin lesions consist of violaceous, mottled to reticulated patches and plaques resembling livedo reticularis (Fig 5). Occasionally bullae have been reported. Lesions evolve to necrotic, indurated plaques and nodules, resulting in large, deep, nonhealing ulcers associated with significant tenderness, ischemic digital pain, and, in some cases, gangrene of the digits, which necessitates amputation. The lesions exhibit bilateral symmetry, and distal parts of the extremities, thighs, and buttocks are the most frequently involved sites. 72,73,76-81 Less frequently the trunk and upper extremities are affected by cutaneous lesions of calciphylaxis. Necrosis of the penis secondary to calciphylaxis has also been descibed,69,82 and we have recently seen an example of this.83 Despite dramatic ulcers and necrosis, no internal organ failure is usually reported in patients with calciphylaxis.

Histopathologic features in cutaneous lesions of calciphylaxis are characteristic. They consist of calcium depositions in the walls of small- to mediumsized-diameter blood vessels of the reticular dermis and subcutaneous fat (Fig 6). These are associated with lobular fat necrosis, intralobular calcification, and inflammatory infiltrate of neutrophils, lymphocytes, and foamy histiocytes. 73-85 This histopathologic picture of ischemic necrosis, with infarction of the adipocytes within the lobule and congested capillaries, closely resembles the early changes seen in sclerosing panniculitis. In calciphylaxis, however, the calcification of the vessel walls and subsequent endovascular fibrosis is the cause of ischemia. Some patients with calciphylaxis, in addition to vascular calcification in the deeper dermis and subcutaneous fat, also show calcium deposition in the lower dermis and subcutaneous septa that appears to involve elastic tissue, similar to pseudoxanthoma elasticum.84

The prognosis in patients with calciphylaxis is poor, and a review of the literature reveals the mortality rate to be as high as 80%.<sup>68</sup> In some patients, parathyroidectomy with normalization of abnormal calcium and phosphorus serum levels stopped the progression of the disease.<sup>68</sup> In patients with chronic renal failure undergoing hemodialysis, a diet poor in calcium and phosphorus, binding agents, and low-

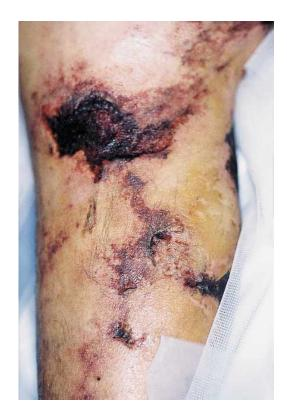

**Fig 5.** Calciphylaxis in patient with end-stage chronic renal failure. Violaceous plagues and necrosis on anterior aspect of the leg.

calcium hemodialysis is recommended.86 In single case reports, improvement of cutaneous lesions of calciphylaxis has been reported after hyperbaric oxygen therapy87 and with prednisone and subsequent cimetidine. 88 Unfortunately, most patients with calci-

phylaxis die of overwhelming infection and sepsis resulting from a compromised skin barrier in an immunosuppressed patient with chronic renal failure or after kidney transplantation.

#### **Oxalosis**

Oxalosis is another rare crystalline deposit-associated panniculitis seen in relationship with renal failure. There are two forms of oxalosis, namely, primary or inherited oxalosis and secondary or acquired oxalosis. Primary oxalosis is an autosomal recessive inherited metabolic disease caused by enzymatic defects.<sup>89</sup> Primary oxalosis includes two different metabolic diseases, both with similar clinical manifestations, but with different basic enzymatic defects: type I primary oxalosis results from a deficiency of 2-hydroxy-3-oxoadipate carboxylase, whereas type II primary oxalosis is a deficiency of D-glyceric dehydrogenase.89 Secondary oxalosis results from excessive oxalate or glycolic acid ingestion, ethylene glycol poisoning, intravenous glycerol or xylitol infusion, methoxyflurane anesthesia, pyridoxine deficiency, intestinal disease, ileal resection, and, in the setting of chronic renal failure, in hemodialysis. 90,91 Both primary and secondary oxalosis often lead to renal failure and death of the patient.

Cutaneous involvement is more frequent in secondary than in primary oxalosis. In secondary oxalosis the presence of miliary deposits of calcium oxalate on the palmar aspects of the fingers is characteristic.90,92 This calcium deposition in the dermis calls for histiocytes and granulomatous inflammation appears in the dermis surrounding the crystals. In contrast, cutaneous lesions in primary oxalosis, when present,

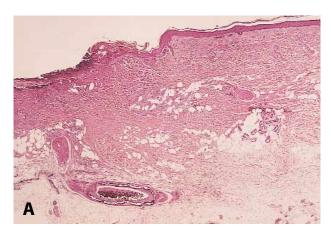

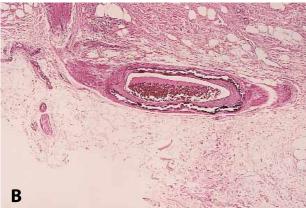

Fig 6. Histopathologic features of calciphylaxis. A, Low-power view shows necrotic epidermis and lobular fat necrosis. Also shown is calcification of wall of large blood vessel of the subcutaneous fat. B, Higher magnification shows calcification of the blood vessel wall. (A and B, Hematoxylin-eosin stain; original magnifications:  $\mathbf{A}$ ,  $\times 40$ ;  $\mathbf{B}$ ,  $\times 200$ .)

consist of livedo reticularis and acral gangrene.89,93-97 Biopsy findings of skin lesions of primary oxalosis show calcium deposition and oxalate crystals on the vessel walls, with a histopathologic picture quite similar to that of calciphylaxis.89,93-98 Often the involved blood vessels show luminal thrombosis.

Treatment is different in primary and secondary oxalosis. In secondary oxalosis kidney transplantation is usually followed by significant improvement of the disease, but in primary oxalosis renal graft survival is limited because of recurrent oxalate deposition. If diagnosis is established before the onset of renal failure, treatment consists of large volume of fluid, alkalinization, and medications to minimize the oxalate formation, trying to maintain renal function as long as possible. When renal failure is established, kidney transplantation should be combined with hepatic transplantation to revert the underlying enzymatic deficiency.99

#### Sclerema neonatorum

Sclerema neonatorum is rare because of the improvements in neonatal care. Most of the cases of this rare disorder have been described in low-weight premature newborns during the course of a wide variety of severe illnesses, particularly serious infections, congenital heart disease, and other major developmental defects. The affected infant is generally severely ill at the onset of sclerema neonatorum, and cutaneous lesions appear during the first days of life. These usually begin on the buttocks and thighs in the form of diffuse yellow-white woody induration of the skin and rapidly extend to involve large areas of the body, resulting in immobility of the extremities. The prognosis is poor and most infants affected with sclerema neonatorum die within a few days. 100 It has been postulated that the ratio of saturated to unsaturated fatty acids is relatively high in the adipose tissue of all neonates and that this ratio is even higher in infants with sclerema neonatorum, thereby predisposing premature and small-for-gestational age infants to this disease. 101

From a histopathologic point of view, at first glance the cutaneous biopsy specimen shows little abnormality in the subcutaneous fat. Inflammatory infiltrate is sparse or even absent, and the process does not resemble a panniculitis. The sparse inflammatory infiltrate reflects the poor immunologic response of the severely ill infant. There is little evidence of fat necrosis, but the most characteristic feature of sclerema neonatorum is the presence of radially arranged, needle-shaped clefts in adipocytes, and, occasionally, in some of the few multinucleated giant cells present in the sparse inflammatory infiltrate. 102 Autopsy studies in infants who died as a consequence of sclerema neonatorum have identified identical needleshaped crystals in adipocytes of visceral fat. 103,104

Treatment of sclerema neonatorum is primarily treatment of the underlying disease. Systemic corticosteroids are ineffective, but there is evidence that repeated exchange transfusions may reduce mortality. 105 Infants who survive an episode of sclerema neonatorum during the first week of life have normal-appearing skin with no calcifications or other long-term complications.

#### Cold panniculitis

Cold panniculitis is also more frequent in infants after exposure to severe cold. 106-108 Cases of this variant of panniculitis have also been described in the cheeks of children sucking ice cubes, ice packs, or ice lollies (popsicles). 109,110 Cold panniculitis may also develop during cold months in the thighs or buttocks of women who ride horses wearing tight trousers that obstruct the blood supply to the subcutaneous fat (equestrian panniculitis). 111,112

Clinically, the affected areas appear as indurated erythematous plaques with ill-defined margins. If the involved area is kept warm, the plaques slowly soften and resolve in some days without scarring.

Biopsy specimens of cold panniculitis show a mostly lobular panniculitis with an inflammatory infiltrate of lymphocytes and histiocytes in the fat lobules. There may also be marked edema in the papillary dermis as well as superficial and deep perivascular lymphocytic infiltrate in the dermis that extends to the subcutaneous septa. The histopathologic findings closely resemble those of perniosis. 113

Cold panniculitis resolves if further exposure to cold is avoided. In horse-riding women with inadequate clothing, looser trousers should be recommended. Vasodilator drugs are not effective in preventing or treating cold panniculitis.

## Lupus panniculitis (lupus erythematosus profundus)

Lupus panniculitis is a chronic recurrent panniculitis that appears in approximately 1% to 3% of patients with cutaneous lupus erythematosus. 114,115 Lupus panniculitis is more frequent in women than in men, and the lesions have a predilection for the upper arms, shoulders, face, and buttocks, which are areas infrequently involved by other variants of panniculitis. Cases of lupus panniculitis involving the subcutaneous fat of the breast ("lupus mastitis"),116-118 orbital, 119,120 and periparotid fat tissue 121,122 have also been recorded. Unusual forms of lupus panniculitis include lesions mimicking morphea, 123 linear arrangement of the lesions, 124 and the association of

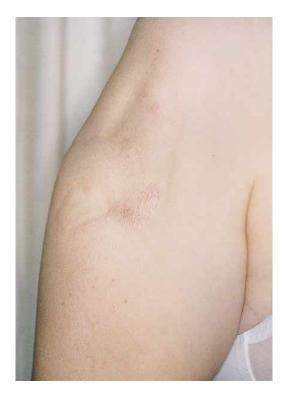

**Fig 7.** Lupus erythematosus profundus. Shoulder and upper arms are the most frequently involved areas. Erythematous nodules correspond to active lesions, whereas areas of lipoatrophy indicate regressed lesions. Scar is due to previous biopsy at this site.

lupus panniculitis and neonatal lupus erythematosus. <sup>125</sup> Occasionally, subcutaneous nodules of lupus panniculitis are the only clinical manifestation of lupus erythematosus. <sup>126</sup> Trauma to subcutaneous fat seems to be a precipitating factor for lesions of lupus panniculitis. Some patients develop the lesions at the point of previous injections, and the aggravation of the process at the site in which a biopsy is taken or recurrence of the subcutaneous nodules along scars of previous excisions are distinctive clinical features of lupus panniculitis. <sup>127,128</sup>

Clinically, the lesions consist of deep situated subcutaneous nodules or plaques. The surface of the nodules may show classic features of discoid lupus erythematosus<sup>125</sup> or may appear as normal skin. When lesions of lupus panniculitis regress, they leave atrophy and swelling of the involved area. Persistent areas of lipoatrophy on the shoulders and upper arms are so characteristic that they allow a retrospective diagnosis of lupus panniculitis (Fig 7). Subcutaneous nodules of lupus panniculitis may precede, appear simultaneously, or develop after other extracutaneous manifestations of systemic lupus erythematosus, <sup>129</sup> but usually patients with lupus panniculitis have a mild disease course.

Histopathologic findings in lupus panniculitis are relatively characteristic. In more than half of the cases, there are epidermal and dermal changes of discoid lupus erythematosus. These include atrophy of the epidermis, vacuolar change at the dermoepidermal junction, thickened basement membrane, interstitial mucin between collagen bundles of the dermis, and superficial and deep perivascular inflammatory infiltrate of lymphocytes involving the dermis. 128,129 In the other half of the cases, the changes are confined to the subcutaneous fat, with no anomalies in the dermis or epidermis. There is a mostly lobular panniculitis with inflammatory infiltrate predominantly composed of lymphocytes (Fig 8). A characteristic feature, found in more than half of the patients, is the presence of lymphoid follicles. 130 Often, these lymphoid follicles show germinal centers and numerous plasma cells at the periphery that also extend interstitially between collagen bundles of the septa of the subcutis. Lymphoid follicles in the subcutaneous fat are quite characteristic of lupus panniculitis, but they are not exclusive because they have also been described in deep morphea, erythema nodosum, panniculitis associated with dermatomyositis, and erythema induratum of Bazin. 131 Necrosis of adipocytes is usually sparse or absent in lupus panniculitis. Sometimes, however, lymphocytes of the infiltrate show nuclear dust, an infrequent finding in other variants of lobular panniculitis, so that it has been proposed as a clue to the diagnosis of lupus panniculitis. 132 Collagen bundles of subcutaneous septa appear to be hyaline and sclerotic, and they also contain an interstitial inflammatory infiltrate of lymphocytes and plasma cells. Less constant features that have been described in cases of lupus panniculitis include lymphocytic vasculitis in the small blood vessels of the fat lobule, hyaline necrosis of the vessel walls, abundant mucin between collagen bundles, calcification, and numerous eosinophils in the inflammatory infiltrate. 133 As in other variants of lobular panniculitis, late-stage lesions of lupus panniculitis may show membranocystic changes. 134,135

Immunofluorescence studies in lesions of lupus panniculitis have in most cases shown a linear deposition of IgM and C3 along the dermoepidermal junction. <sup>115,128</sup> Immunofluorescent deposits in the subcutaneous fat are more inconstant and difficult to accomplish technically. When a biopsy specimen of clinically typical lesions of lupus panniculitis does not show definitive findings, the positive lupus band test along the dermoepidermal junction supports a diagnosis of lupus panniculitis. <sup>127</sup>

Local treatment with potent corticosteroids under occlusion has been reported as being helpful

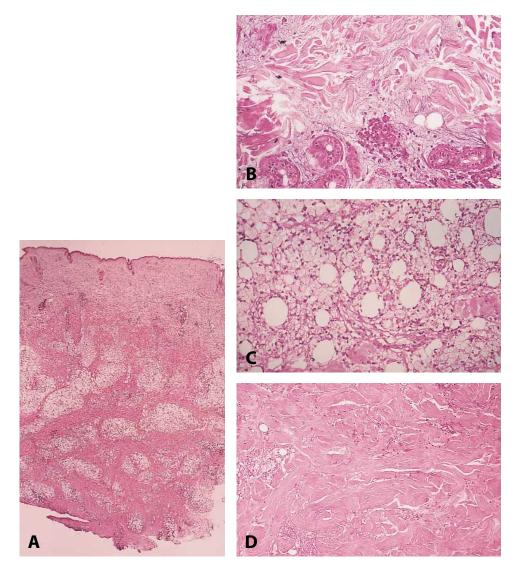

Fig 8. Histopathologic features of lupus erythematosus profundus. A, Scanning power shows lobular panniculitis with small fat lobules and thickened septa. B, Abundant mucin is seen between collagen bundles of the reticular dermis. C, Lobular panniculitis with lymphocytes and plasma cells among necrotic adipocytes. D, Sclerotic collagen bundles are seen in the thickened septa. (A-D, Hematoxylin-eosin stain; original magnifications: A, ×20; B-D, ×200.)

in lesions of lupus panniculitis,136 but often a systemic course of corticosteroids<sup>116</sup> or hydroxychloroquine<sup>137</sup> is necessary. Dapsone has also been reported as effective in the management of lupus panniculitis. 138

#### Panniculitis in dermatomyositis

Panniculitis is less frequent in dermatomyositis than in lupus erythematosus and scleroderma. In a series of 55 patients with dermatomyositis and cutaneous lesions, studied histopathologically, panniculitis was only demonstrated in 5 cases. 139 In some patients, lesions of panniculitis are present in association with other characteristic cutaneous lesions of dermato-

myositis,140 whereas in other cases panniculitis is the only cutaneous manifestation of the disease. 141

Histopathologic findings in lesions of panniculitis associated with dermatomyositis are quite similar to those of lupus panniculitis. There is a mostly lobular panniculitis with lymphocytes and plasma cells among the adipocytes. The collagen bundles of the septa show hyaline sclerosis, and there is progressive replacement of fat with fibrous tissue. 127 Additional histopathologic findings in lesions of panniculitis associated with dermatomyositis include thickening of the blood vessels of the fat lobule, neutrophilic vasculitis with fibrinoid necrosis or lymphocytic vasculitis involving the arterioles of the septa, and calci-

Immunofluorescence studies have only been performed in 3 cases of panniculitis associated with dermatomyositis. The results were negative in one case. 142 Another case had deposits of IgM, C3, and fibrinogen in the blood vessel walls of the dermis, but not at the dermoepidermal junction.<sup>141</sup> The third case showed deposits of C3 at the basement membrane zone of the dermoepidermal junction and around the dermal blood vessels, but in the subcutaneous fat only deposits of fibrinogen were detected.<sup>142</sup> In general, patients with dermatomyositis and associated panniculitis seem to be a subgroup of patients with a good prognosis, with no higher incidence of malignancy, as is the case in other patients with dermatomyositis. 145 Only one patient with dermatomyositis and panniculitis had an associated rhabdomyosarcoma. 146

More common than pure panniculitis in dermatomyositis is the panniculitis associated with calcification of the muscle and deep tissue. In these cases the fat lobules show lipophagic granuloma, calcification, and various degrees of acute and chronic inflammation.<sup>127</sup>

Lesions of panniculitis in patients with dermatomyositis respond to systemic treatment of dermatomyositis and the best response is with high-dose courses of corticosteroids. 140,142

#### Pancreatic panniculitis

Several pancreatic diseases have been associated with a characteristic variant of panniculitis, named pancreatic or enzymatic panniculitis. This variant appears in approximately 2% to 3% of all patients with pancreatic diseases. 147 It has mostly been described in association with acute and chronic pancreatitis, 148-157 but also in patients with pancreatic carcinoma, more frequently with acinar cell carcinoma type, 158-162 and less commonly with pancreatic islet cell carcinoma. 163-165 In some patients with pancreatic panniculitis the skin lesions were the presenting feature of the pancreatic disease. 158,166 Other less frequent pancreatic abnormalities that have been described in association with pancreatic panniculitis include pancreas divisum, 167,168 pancreatic pseudocysts, 169-171 vasculopancreatic fistulas, 172 and pancreatitis secondary to sulindac intake.<sup>173</sup> These cases are interpreted to be the result of subclinical pancreatitis with no abdominal symptoms. In some patients, however, there is no demonstrable pancreatic disease, although high serum levels of pancreatic lipase of unknown origin were detected. 174 Recently a case of pancreatic panniculitis has been reported in association with primary HIV infection and a hemophagocytic syndrome. 175

Clinically, cutaneous lesions of pancreatic panniculitis appear as erythematous subcutaneous nodules that spontaneously ulcerate and exude an oily brown material, which results from liquefaction necrosis of adipocytes (Fig 9). The distal parts of the lower extremities, around the ankles and knees, are the most frequent locations of these lesions, 174 although nodules of pancreatic fat necrosis have also been described in other areas including the thighs, buttocks, calves, arms, and abdominal skin. Cases of pancreatic panniculitis with a single subcutaneous nodule have been reported.<sup>176</sup> Usually, those cases associated with pancreatitis show resolution of the cutaneous lesions when the inflammatory episode of the pancreas regresses. In contrast, subcutaneous nodules of pancreatic panniculitis in patients with pancreatic carcinoma tend to be more chronic and persistent, with frequent recurrences, ulceration, and involvement of cutaneous areas beyond the lower extremities.<sup>177</sup> Often the onset of subcutaneous fat necrosis in pancreatic diseases is accompanied by acute arthritis that results from necrosis in periarticular fat tissue. 151,154,177-182 In rare instances pancreatic panniculitis is associated with necrosis of the abdominal fat, 178 bone marrow fat, 163 pleural effusions, 158, 166 mesenteric thrombosis, 166 and leukemoid reaction and eosinophilia.<sup>174</sup> A patient with pancreatic panniculitis and pancreatic carcinoma developed a woodlike induration of the fingers as a consequence of an associated fasciitis. 183

From a pathogenic point of view, it has been proposed that pancreatic enzymes, mostly lipase, that escape to the blood from the inflamed pancreas are responsible for the subcutaneous fat necrosis in enzymatic panniculitis. 156,174 The finding of pancreatic lipase in the areas of subcutaneous necrosis, <sup>174</sup> and the immunohistochemical demonstration with anti-lipase monoclonal antibodies of that enzyme within the necrotic adipocytes<sup>155</sup> support the pathogenic role of pancreatic lipase. However, pancreatic lipase must not be the only etiologic factor because there is a contrast between the relative frequency of pancreatitis with high serum levels of lipase and the fact that pancreatic panniculitis is a rare disorder. 184 Furthermore, in vitro investigations failed to reproduce pancreatic panniculitis when normal human subcutaneous fat was incubated with the serum of a patient with high levels of pancreatic lipase, trypsin, and amylase. 156 Well-documented examples of pancreatic panniculitis have been described in patients with normal serum levels of all pancreatic enzymes. 185,186

From a histopathologic point of view, pancreatic panniculitis shows the characteristic features of a mostly lobular panniculitis with intense necrosis of the adipocytes.<sup>187</sup> Some authors have proposed that the earliest feature is a septal panniculitis that results from the enzymatic damage of the endothelial cells lining the blood vessels of the septa. These altered endothelial cells allow the crossing of pancreatic enzymes from the blood to fat lobules, resulting in necrosis of the adipocytes. 188 Regardless of the earliest features, fully developed lesions of pancreatic panniculitis show a characteristic coagulative necrosis of the adipocytes, which leads to ghost adipocytes. Ghost adipocytes are those that have lost their nuclei and show a finely granular and basophilic material within their cytoplasm because of calcification (Fig 10). Often, ghost adipocytes appear grouped in small clusters at the center of the fat lobule, whereas an inflammatory infiltrate of neutrophils is present at the periphery. Dystrophic calcification in ghost adipocytes results from hydrolytic action of pancreatic enzymes on fat followed by calcium deposition, a process known as saponification. In older lesions, fat necrosis and calcified ghost adipocytes are less evident and the fat lobule is replaced by granulomatous inflammatory infiltrate composed of foamy histiocytes and multinucleated giant cells.

Treatment of pancreatic panniculitis is primarily directed to the underlying pancreatic disease. Sometimes, complete resolution of the symptoms occurs when the pancreatic anomaly is surgically corrected. 152, 167

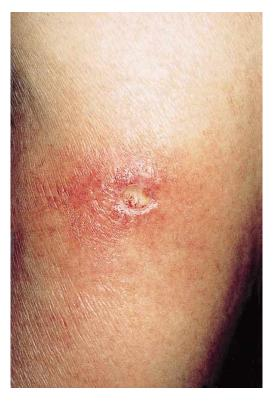

Fig. 9. Pancreatic panniculitis. Erythematous subcutaneous nodules that ulcerated and exudated oily yellow material.

## α<sub>1</sub>-Antitrypsin-deficiency panniculitis

Clinical manifestations of  $\alpha_1$ -antitrypsin deficiency  $(\alpha_1$ -protease inhibitor deficiency) only appear in homozygous patients. Currently, more than 33 allelic variants of this disorder are known. In every person, two of these alleles combine to determine the pheno-

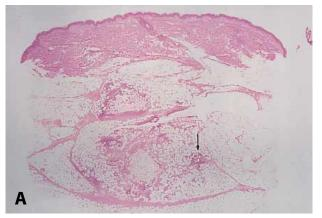

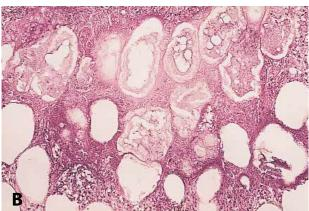

Fig 10. Histopathologic findings in pancreatic panniculitis. A, Scanning power shows a mostly lobular panniculitis (arrow indicates area enlarged in B). B, Higher magnification demonstrates necrotic adipocytes containing finely granular deposits of calcium (ghost adipocytes) surrounded by neutrophils. (**A** and **B**, Hematoxylin-eosin stain; original magnifications:  $\mathbf{A}$ ,  $\times 20$ ; **B**, ×400.)

From a dermatologic point of view, panniculitis is the most important clinical manifestation of  $\alpha_1$ -antitrypsin deficiency. Panniculitis may be the first sign of the disease, although lesions of subcutaneous fat necrosis usually appear when other clinical manifestations of the disorder have already developed. Cutaneous lesions of  $\alpha_1$ -antitrypsin deficiency panniculitis consist of subcutaneous nodules mostly located on the lower extremities, but other areas of the skin, such as the arms, trunk, and face, are often also involved. 189,200-221 The earliest lesions resemble cellulitis and show a tendency to ulcerate and exudate oily material that represents necrotic adipocytes. When lesions resolve, they leave atrophic scars (Fig 11). Occasionally, lesions of  $\alpha_1$ -antitrypsin deficiency panniculitis appear on areas of previous trauma or on scars of previous cryosurgery.<sup>221</sup> The association of  $\alpha_1$ -antitrypsin deficiency panniculitis and Marshall's syndrome has been described and consists of Sweet's syndrome leading to acquired cutis laxa. This association supports the notion that Marshall's syndrome represents part of the clinical spectrum of  $\alpha_1$ -antitrypsin deficiency.  $\alpha_1$ -Antitrypsin deficiency equally affects both sexes, and it may affect children<sup>217</sup>; however, subcutaneous fat necrosis due to  $\alpha_1$ -antitrypsin deficiency develops most commonly during adult life.212

Biopsy specimens of cutaneous lesions of  $\alpha_1$ -antitrypsin deficiency panniculitis show severe necrosis of the fat lobules. A histopathologic feature that has been proposed by some authors<sup>219</sup> as a specific clue to early lesions of  $\alpha_1$ -antitrypsin deficiency panniculitis is the splaying of neutrophils between collagen bundles of

the reticular dermis (Fig 12). Another histopathologic feature considered to be characteristic of  $\alpha_1$ -antitrypsin deficiency is the focality of the lesions, appearing as large areas of normal fat adjacent to necrotic adipocytes containing many neutrophils and histiocytes.<sup>211</sup> Occasionally, the intense inflammatory infiltrate of neutrophils causes collagenolysis and degeneration of elastic tissue with destruction of the septa of the subcutis and then necrotic fat lobules appear to be "floating" and surrounded by neutrophils.<sup>212</sup> Vasculitis, except for that resulting from areas of necrosis, is usually not seen in biopsy specimens from patients with  $\alpha_1$ -antitrypsin deficiency panniculitis. In late-stage lesions, neutrophils and necrotic adipocytes are less evident, and the fat lobules appear to be occupied by lymphocytes, foamy histiocytes, and variable degrees of fibrosis.210,214

Trauma and surgical debridements are frequent precipitating factors of panniculitis in patients with  $\alpha_1$ -antitrypsin deficiency and they should be avoided, if possible. Dapsone has proved to be an effective treatment in cases of panniculitis due to  $\alpha_1$ -antitrypsin deficiency.  $^{210,215,223,224}$  In homozygous patients with severe forms of the disease, presenting with severe emphysema and liver failure, the only therapeutic possibility is supplemental infusion of exogenous  $\alpha_1$ -protease inhibitor concentrate, in an intravenous dose of 60 mg/kg per week, or liver transplantation.  $^{225,226}$  At present, the production of  $\alpha_1$ -antitrypsin by genetic engineering is being investigated.  $^{227,228}$ 

#### Infective panniculitis

Several bacteria or fungi may cause lobular panniculitis as the main clinical manifestation. These infective panniculitides include infections of the subcutaneous fat caused by *Streptococcus pyogenes*, <sup>229</sup> *Staphylococcus aureus*, <sup>229</sup> *Pseudomonas* spp, <sup>229</sup>, <sup>230</sup> *Klebsiella*, <sup>229</sup> *Nocardia* spp, <sup>229</sup> atypical mycobacteria, <sup>231-234</sup> *Mycobacterium tuberculosis*, <sup>235</sup> *Candida* spp, <sup>229</sup>, <sup>236</sup> *Fusarium* spp, <sup>229</sup> *Histoplasma capsulatum*, <sup>237</sup>, <sup>238</sup> *Cryptococcus neoformans*, <sup>31</sup> *Actinomyces israelii*, <sup>31</sup> *Sporothrix schenckii*, <sup>31</sup> *Aspergillus fumigatus* <sup>239</sup> (Fig 13), and chromomycosis. <sup>31</sup> Most of these infective panniculitides occur in immunosuppressed patients.

The evaluation of patients with neutrophilic lobular panniculitis should include cultures of the biopsy specimen. Infective panniculitis caused by atypical mycobacteria show suppurative granulomas within the lobule, which consist of collections of neutrophils surrounded by epithelioid histiocytes. <sup>234</sup> Immunocompromised patients with these cutaneous infections can present with either primary or secondary skin lesions. Primary cutaneous infections arise either from direct physical inoculation or at the

site of an occlusive dressing of an indwelling catheter. Secondary cutaneous infections develop from either direct extension, to the chest wall in pulmonary infections, or from hematogenous dissemination. As a consequence of the different routes of dissemination, there are several histopathologic differences. In primary cutaneous infections, the epicenter of the inflammation is the superficial dermis, and thrombosed vessels do not contain intravascular organisms. In contrast, in secondary cutaneous infections, the epicenter of inflammation is more deeply seated and involves only the deep reticular dermis and subcutaneous fat. The blood vessels are thrombosed and dilated with masses of organisms expanding their lumens.<sup>239</sup> In other words, infective panniculitis usually results from hematogenous dissemination; the respiratory tract is the most common portal of entry. In immunosuppressed patients, microorganisms are numerous and they may be identified in tissue sections with the routine hematoxylin-eosin stain (Fig 14) or with special stains (eg, Gram, periodic acid-Schiff, Ziehl-Neelsen). Because anti-BCG immunostaining shows cross-reactivity with many bacteria and fungi as well as high sensitivity and minimal background staining, it has been proposed as the best screening tool for detection of bacterial and fungal microorganisms in paraffinembedded skin specimens.<sup>240</sup> In patients with preserved immune response, the microorganisms are

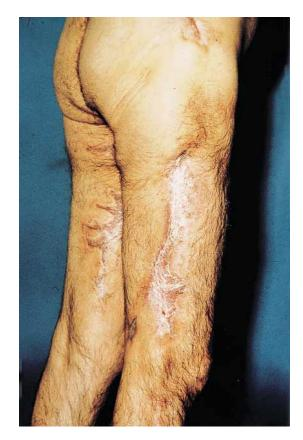

Fig 11. Atrophic scars and lipoatrophy secondary to resolved lesions of panniculitis in patient with severe  $\alpha_1$ antitrypsin deficiency.

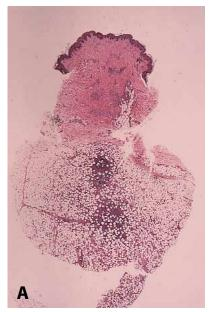

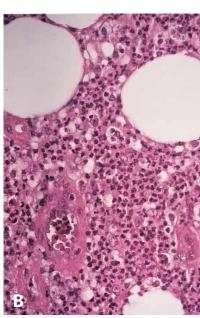

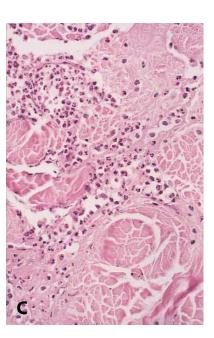

**Fig 12.** Histopathologic features of  $\alpha_1$ -antitrypsin deficiency panniculitis. **A,** Scanning power shows a mostly lobular panniculitis. B, Aggregations of neutrophils within the fat lobule. **C**, Neutrophils interstitially arranged between collagen bundles of the deep reticular dermis. (A-C, Hematoxylin-eosin stain; original magnifications: A,  $\times 20$ ; B,  $\times 400$ ; C,  $\times 200$ .)

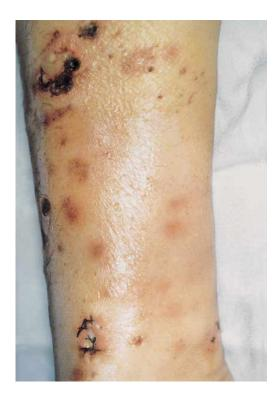

Fig 13. Infective panniculitis by Aspergillus fumigatus in diabetic patient. Erythematous subcutaneous nodules, some of them ulcerated, on the leg.

sparse and often they cannot be identified with special stains; thus the diagnosis must be established by a positive culture of the lesion or serologic studies.

Treatment of infective panniculitis requires systemic administration of antibiotics, which should be selected according to susceptibility tests.

## Factitial panniculitis

Some patients inject themselves with the most disparate substances within the subcutaneous fat, thereby causing panniculitis. Other times panniculitis results from the subcutaneous implantation of different materials for cosmetic or therapeutic reasons. These selfinflicted or iatrogenic panniculitides include those caused by some drugs injected in the subcutaneous fat such as povidone,<sup>241</sup> meperidine,<sup>242</sup> pentazocine,<sup>243,244</sup> and vitamin  $K_{1}$ ,  $^{245}$  or substances used to augment the size of breasts or genitalia or to correct facial wrinkles or other contour abnormalities such as paraffin, 246-251 silicone,<sup>252-254</sup> PMMA-microspheres (Artecoll),<sup>255</sup> or polymethylsiloxane (Bioplastique).<sup>255</sup> Psychiatric patients with personality aberrations have been reported with self-inflicted panniculitis due to subcutaneous injections of the most unsuspected substances including acids, alkalis, mustard, milk, microbiologically contaminated material, urine, and feces.

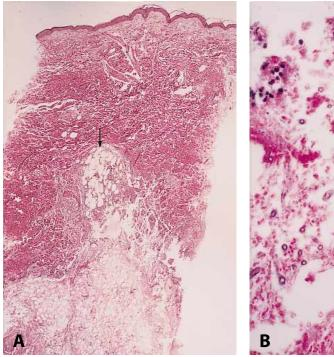

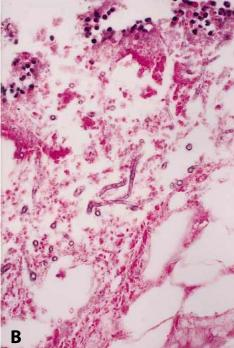

Fig 14. Histopathologic features of panniculitis by Aspergillus fumigatus. A, Scanning power shows a mostly lobular panniculitis (arrow indicates area enlarged in B). B, Higher magnification demonstrates neutrophils and hyphal elements of *A fumigatus* within the fat lobule. (A and **B**, Hematoxylin-eosin stain; original magnifications: **A**,  $\times 20$ ; **B**,  $\times 400$ .)

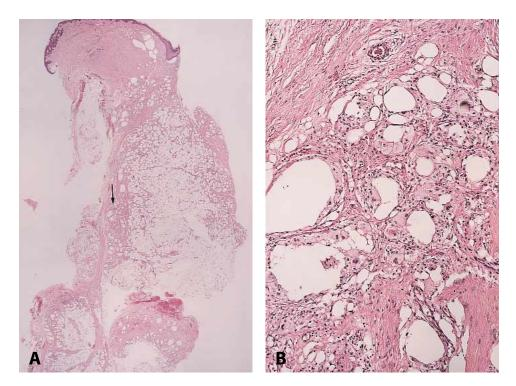

Fig 15. Histopathologic features of paraffinoma. A, Scanning power shows a mostly lobular panniculitis (arrow indicates area enlarged in B). B, Higher magnification demonstrates cystic spaces within the fat lobule surrounded by foamy histiocytes. (A and B, Hematoxylin-eosin stain; original magnifications: **A**, ×20; **B**, ×200.)

Histopathologically, factitial panniculitis usually shows a pattern of a mostly lobular panniculitis, with an inflammatory infiltrate predominantly composed of neutrophils in early lesions and a more granulomatous infiltrate in late-stage lesions. Sometimes polarization of the slide can identify the refractile foreign material causing the panniculitis. However, some histopathologic findings may be helpful in identifying the nature of the foreign material. For example, in cases of povidone panniculitis stained with hematoxylin-eosin, povidone appears as blue-gray foamy deposits within the cytoplasm of large, distended macrophages that replace the fat lobule.<sup>241</sup> Povidone stains intensely with Congo red and chlorazol-fast pink and variably with periodic acid–Schiff.<sup>241</sup> Lesions of panniculitis secondary to subcutaneous injections of pentazocine show marked sclerosis of the dermis and the septa of subcutaneous fat, with necrotic adipocytes, lipophagic granuloma, and thrombi in the lumina of the small blood vessels of the fat lobule.<sup>244</sup> Subcutaneous injections of vitamin K<sub>1</sub> induce sclerosis of the collagen bundles of the subcutaneous septa and an inflammatory infiltrate of lymphocytes and plasma cells closely resembling the histopathologic features of deep morphea.<sup>245</sup> Paraffinoma develops after injections of mineral oil into tissues, resulting in

a histopathologic picture that has been named sclerosing lipogranuloma. Sclerosing lipogranuloma consists of multiple "Swiss-cheese-like" pseudocystic spaces replacing the fat lobules (Fig 15). These are surrounded by fibrosis and an inflammatory infiltrate composed of foamy histiocytes and multinucleated giant cells.<sup>246,247</sup> Silicone injections used for cosmetic reasons may produce granulomatous reaction in some patients. This is histopathologically characterized by foamy histiocytes containing multiple vacuoles in their cytoplasm and multinucleated giant cells surrounding polygonal translucent angulated foreign bodies, which represent impurities in the silicone.253 Bioplastique granulomas present with irregularly shaped cystic spaces of varying size containing jagged, translucent, nonbirefringent foreign bodies surrounded by multinucleated giant cells.<sup>255</sup> Artecoll granulomas show numerous round vacuoles nearly identical in size and shape enclosing round and sharply circumscribed, translucent, nonbirefringent foreign bodies surrounded by sclerotic stroma.<sup>255</sup>

Patients with self-inflicted factitial panniculitis are mentally disturbed and psychiatric treatment is usually required. A case of factitial panniculitis mimicking pyoderma gangrenosum has been reported as a manifestation of Münchausen syndrome.<sup>256</sup> In

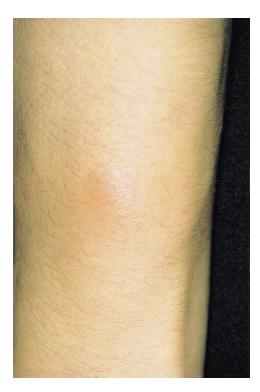

Fig 16. Subcutaneous sarcoidosis. Erythematous nodule on the knee.

patients with panniculitis secondary to materials used for breast augmentation or correction of cosmetic defects, the implanted material should be removed.

#### Subcutaneous sarcoidosis

Sometimes specific lesions of sarcoidosis are seen involving the subcutaneous fat. Clinically the lesions consist of subcutaneous nodules on the lower extremities (Fig 16) with no signs of inflammation on the skin surface.<sup>257-260</sup> These are different from the lesions of erythema nodosum that frequently appear in patients with sarcoidosis and that are clinically and histopathologically indistinguishable from lesions of erythema nodosum associated with other disorders.

Histopathologically, these specific subcutaneous nodules of sarcoidosis show small noncaseating granulomas involving fat lobules (Fig 17) with few lymphocytes at the periphery ("naked" granulomas).257 Sometimes calcification develops on these sarcoidal granulomas,<sup>261</sup> and in some cases small areas of necrosis may appear at their center, raising the differential diagnosis with tuberculosis.<sup>262</sup> This variant of panniculitis does not result from a deep extension into the subcutaneous fat from a dermal

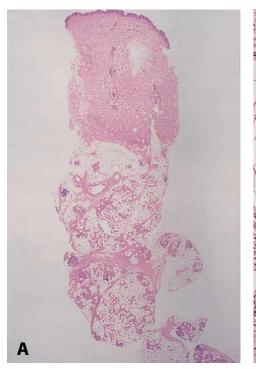

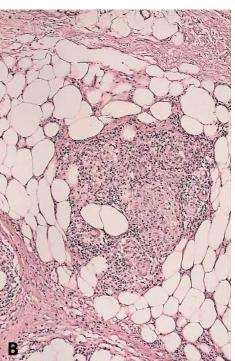

Fig 17. Histopathologic features of subcutaneous sarcoidosis. A, Scanning power shows several discrete collections of inflammatory cells scattered within the fat lobules. Note sparing of the dermis. B, Higher magnification demonstrates that each collection of inflammatory cells consisted of small noncaseating granuloma within the fat lobule. (A and B, Hematoxylin-eosin stain; original magnifications: **A**, ×20; **B**, ×200.)

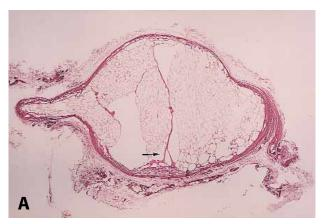

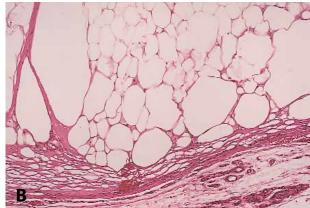

Fig 18. Histopathologic features of late stage lesions of traumatic panniculitis. This lesion corresponds to the so-called nodular cystic fat necrosis or mobile encapsulated lipoma. A, Scanning power shows encapsulated and well-circumscribed lesion with no inflammatory infiltrate (arrow indicates area enlarged in **B**). **B**, At periphery of the lesion necrotic adipocytes appear as anucleated fat cells. (A and B, Hematoxylin-eosin stain; original magnifications: **A,**  $\times 20$ ; **B,**  $\times 200$ .)

sarcoidosis, and subcutaneous sarcoidosis is an inflammatory disorder exclusively involving the subcutaneous fat. Sometimes there is also an accompanying superficial and deep perivascular inflammatory infiltrate of lymphocytes in the dermis.

Treatment of subcutaneous sarcoidosis is the same as that for sarcoidosis in general, and systemic corticosteroids have been shown to be the most effective therapy.

#### Traumatic panniculitis

Traumatic panniculitis may result from accidental blunt trauma in several areas of the skin. Traumatic panniculitis is especially frequent in women with large breasts, in which the excessive breast weight favors the trauma of the mammary subcutaneous fat. Clinically, lesions of mammary traumatic panniculitis appear as indurated nodules deeply situated on the breast tissue that are covered by normal skin or, occasionally, the skin surface shows an "orange peel" appearance, raising the differential diagnosis of breast cancer.<sup>263,264</sup> Lesions of traumatic panniculitis involving the breasts usually resolve, leaving areas of lipoatrophy. Another frequent location for lesions of traumatic panniculitis is the shin, where erythematous tender subcutaneous nodules appear after minor trauma. Traumatic factitial panniculitis has also been described as a self-inflicted panniculitis due to blunt trauma on the forearm and dorsum of the hand (l'oedeme bleu).<sup>265</sup> Less common variants of traumatic panniculitis include lesions in children involving the face,<sup>266</sup> and panniculitis lesions on points of cupping or places where acupuncture techniques have been performed for relief of pain.<sup>267</sup> The process known as lipoatrophia semicircularis may also be considered a variant of traumatic panniculitis. This presents as semicircular bandlike atrophy of the subcutaneous fat that involves half of the circumference of the anterolateral aspects of the thighs of women who repeatedly knock their thighs against a desk or chair because of their working habits.<sup>268</sup> Another lesion that may be considered to be a residual stage of traumatic panniculitis is the socalled nodular-cystic fat necrosis, also named mobile encapsulated lipoma and encapsulated fat necrosis. The process consists of well-demarcated movable nodules that appear in the subcutis of lower limbs, elbows, or hips after trauma.<sup>269-274</sup>

Histopathologically, subcutaneous nodules of traumatic fat necrosis show cystic spaces of variable size and shape within fat lobules, as a consequence of confluent necrosis of the fat cells, surrounded by variable degrees of fibrosis and hemorrhage. At the periphery of the cystic spaces, foamy histiocytes and lymphocytes are usually present. In late-stage lesions hemosiderin may be abundant both extracellularly and within the cytoplasm of the macrophages. Histopathologic features of traumatic panniculitis are often seen in the re-excision specimens of cutaneous and subcutaneous tumors, as a consequence of the trauma caused by the original surgical procedure.<sup>275</sup> The so-called *mobile encapsulated lipomas* are lesions totally or nearly totally encapsulated by thin, fibrous tissue that contain well-preserved adipocytes with no evidence of inflammatory infiltrate. At the periphery of the lesions, necrotic adipocytes in the form of anucleated fat cells (Fig 18) are usually seen.<sup>274</sup> The process seems to be related to trauma, rapid vascular insufficiency, and subsequent fibrous capsule formation. As in other forms of residual lobular panniculitis, membranocystic or lipomembranous changes have been also described in lesions of mobile encapsulated lipoma.<sup>276</sup> At first glance, mobile encapsulated lipoma closely resembles lipoma, but close scrutiny reveals the absence of nuclei in well-preserved but necrotic adipocytes at the periphery of the lesion.<sup>274</sup>

### Lipoatrophy

Atrophy of the subcutaneous fat may result from two different processes from a pathogenic point of view: lipoatrophy and lipodystrophy. Lipoatrophy refers specifically to a loss of subcutaneous fat due to a previous inflammatory process involving the subcutis. In contrast, lipodystrophy means an absence of subcutaneous fat with no evidence of inflammation. Lipodystrophy may be congenital or acquired and clinical variants include total, partial, and localized forms of lipodystrophy. <sup>127,277</sup> It has been suggested that the so-called lipedema, characterized by the abnormal deposition of subcutaneous fat in the legs associated with edema, is a type of lipodystrophy. <sup>278</sup>

Localized lipoatrophy has received different names according to its clinical appearance and location, including annular lipoatrophy,<sup>279</sup> abdominal lipoatrophy,<sup>280</sup> semicircular lipoatrophy,<sup>281</sup> and postinjection localized lipoatrophy.<sup>282</sup>,<sup>283</sup> Lesions of localized lipoatrophy have been described as residual lesions of different types of panniculitis,<sup>127</sup>,<sup>284</sup>-<sup>287</sup> as well as at the points of injection of different drugs including antibiotics,<sup>288</sup> corticosteroids,<sup>283</sup>,<sup>288</sup>-<sup>291</sup> insulin,<sup>292</sup>-<sup>296</sup> vasopressin,<sup>297</sup> and human growth hormone.<sup>298</sup> Localized lipoatrophy secondary to pressure and compression by tight-fitting clothes has been described near the ankles,<sup>299</sup>-<sup>301</sup> on the thighs,<sup>268</sup>,<sup>281</sup>,<sup>302</sup> over the sacrum,<sup>303</sup> on abdominal skin,<sup>280</sup>,<sup>304</sup>-<sup>308</sup> and on the extremities.<sup>309</sup>,<sup>310</sup>

In contrast, fully developed lesions of lipodystrophy show total absence of subcutaneous tissue with no evidence of inflammation, although some authors have postulated an early inflammatory stage in lipodystrophy lesions.<sup>311-313</sup> Total lipodystrophy consists of a complete congenital or acquired loss of subcutaneous tissue involving all body surfaces. Acquired total lipodystrophy is usually associated with hepatomegaly, hyperglycemia, hyperlipemia, hypermetabolism, and other endocrinologic and metabolic disorders.<sup>127</sup> Partial lipodystrophy usually begins on the face and is manifested by a symmetric loss of facial fat with or without atrophy of the subcutaneous fat of the arms and upper trunk. This

process is named cephalothoracicobrachial lipodystrophy,<sup>314</sup> However, there are forms of partial lipodystrophy sparing the face,<sup>315</sup> unilateral variants of facial lypodystrophy<sup>316</sup> (some of them related to *Borrelia burgdorferi* infections<sup>317</sup>), and localized lipodystrophy involving only the subcutaneous fat of the abdominal wall<sup>318</sup> or the neck.<sup>319</sup> Some patients with partial lipodystrophy present associated immunologic anomalies or autoimmune diseases, including low levels of complement,<sup>127,320</sup> membranoproliferative glomerulonephritis,<sup>320,321</sup> systemic lupus erythematosus,<sup>322</sup> scleroderma,<sup>323</sup> dermatomyositis,<sup>324,325</sup> sicca syndrome,<sup>326</sup> Sjögren's syndrome,<sup>327</sup> high titers of thyroid autoantibodies,<sup>328</sup> and recurrent infections.<sup>127</sup>

From a histopathologic point of view, lipoatrophy is a residual process of several inflammatory conditions involving the subcutaneous fat lobules. In most cases the histopathologic findings are those of lipophagic granuloma surrounding a small fat lobule, with perilobular fibrosis. In those cases of lipoatrophy secondary to subcutaneous injections of corticosteroids, two different histopathologic patterns have been described.<sup>288</sup> Both patterns are characterized by the small size of the lobules and by the atrophy of the reduced number of adipocytes. The first pattern consists of faintly acidophilic or albuminous small adipocytes that are retracted from the surrounding connective tissue of the septa. These changes are more prominent at the periphery of otherwise histologically normal fat lobules, suggesting that this is an early alteration of the lipoatrophic process. The general configuration of the fat lobule and the smallness of the adipocytes resemble those features of embryonic fat. Inflammatory cells are sparse and blood vessels appear prominent, congestive, and dilated. The second histopathologic pattern seen in lesions of lipoatrophy secondary to subcutaneous injections of corticosteroids is characterized by small atrophic fat cells surrounded by a prominent vasculature (Fig 19). The smallness of the fat lobule and adipocytes, the relative absence of inflammation, and the proliferation of small blood vessels give an angiomatous appearance to the fat lobule.

In fully developed lesions of lipodystrophy there is an absence of subcutaneous fat with deposition of new collagen and with no evidence of inflammation. However, some authors have described an early inflammatory stage in lesions of lipodystrophy, with lymphocytes<sup>311-313</sup> and vascular involvement<sup>284,328</sup> in the fat lobule. Recently, two histopathologic variants of lipodystrophy have been proposed.<sup>329</sup> In the first type, there are prominent involutional changes in the fat lobule, with small adipocytes and intervening hyaline or myxoid con-

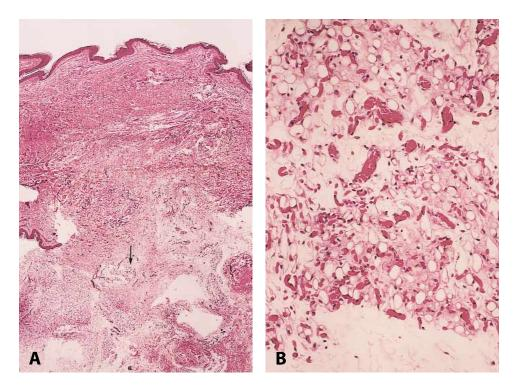

Fig 19. Histopathologic features of lipoatrophy secondary to subcutaneous injections of corticosteroids. **A**, Low-power view showed small fat lobules (*arrow* indicates area enlarged in **B**). **B**, Higher magnification demonstrates small adipocytes and prominent capillary proliferation, resembling embryonic fat. (**A** and **B**, Hematoxylin-eosin stain; original magnifications:  $\mathbf{A}$ ,  $\times 20$ ; **B**, ×200.)

nective tissue and proliferation of small blood vessels. The second type is the inflammatory type because lymphocytes, foamy histiocytes, and plasma cells appear within the small fat lobules with normal-appearing adipocytes and vasculature. Usually, cases of lipodystrophy with the second histopathologic pattern show multiple areas of localized lipodystrophy and direct immunofluorescence studies demonstrate immunoreactants in the blood vessel walls or in the basement membrane zone of the dermoepidermal junction. It is uncertain, however, whether or not these two patterns represent two different stages of a single process.

Treatment of localized lipoatrophy secondary to lesions of panniculitis is disappointing. Some improvement has been reported with oral and topical corticosteroids,<sup>277</sup> but it is questionable whether the effect is due to corticosteroids or to spontaneous improvement of the lesions with time. In some cases in which residual lipoatrophy led to important cosmetic deformity, improvement was achieved with reconstructive surgery.<sup>285</sup> Lipodystrophy also shows poor response to treatment. In localized forms, the lesions tend to recede over time, restoring some of the lost subcutaneous tissue.

#### Subcutaneous fat necrosis of the newborn

Subcutaneous fat necrosis of the newborn is a rare variant of lobular panniculitis that appears in newborns during the first days of life. 330,331 Clinically, the lesions consist of indurated plaques or subcutaneous nodules with a predilection for the buttocks (Fig 20), shoulders, cheeks, and thighs.<sup>332-334</sup> Often, infants affected by subcutaneous fat necrosis of the newborn have hypercalcemia of unknown significance.335-345 Other etiologic factors that have been postulated in relationship with subcutaneous fat necrosis of the newborn include obstetric trauma<sup>330,331</sup> and induced hypothermia for cardiac surgery.346-348 Rare examples of subcutaneous fat necrosis of the newborn have been described after prostaglandin E administration,<sup>344</sup> in newborn infants with brown fat deficiency,349 in infants with serum abnormalities of lipids and lipoproteins,<sup>350</sup> in newborns from mothers who used cocaine during pregnancy,<sup>351</sup> as a consequence of the intrapartum administration of calcium channel blockers,352 and in association with thrombocytopenia.353 The newborn has a relatively large body surface in comparison with weight and a greater ratio of saturated to unsaturated fatty acids than in adult fat, and these

**Fig 20.** Subcutaneous fat necrosis of the newborn. Indurated plaques on the buttocks of a newborn.

two factors favor the release of hydrolases that induce breakdown of unsaturated fatty acids caused by minor trauma.<sup>330</sup> Usually, cutaneous lesions of subcutaneous fat necrosis of the newborn develop during the first days of life, although cases with congenital and ulcerated lesions that were already present at delivery have also been described.<sup>354</sup> In an example of subcutaneous fat necrosis of the newborn, the cutaneous lesions appeared simultaneously with an episode of acute pancreatitis.<sup>355</sup> There is a report describing lesions of sclerema neonatorum and subcutaneous fat necrosis of the newborn in the same patient,<sup>356</sup> but usually these two variants of panniculitis of the newborn appear in infants with completely different clinical situations.

Histopathologically, most of the cases of subcutaneous fat necrosis of the newborn show characteristic findings. They consist of a mostly lobular panniculitis,

with a dense inflammatory infiltrate composed of lymphocytes, histiocytes, lipophages, multinucleated giant cells, and sometimes eosinophils interspersed among the adipocytes of the fat lobule. Many adipocytes are replaced by cells with finely eosinophilic granular cytoplasm that contain narrow needle-shaped clefts radially arranged (Fig 21). These needle-shaped clefts represent crystals of triglycerides of the adipocytes. Some of these clefts may also be seen within the cytoplasm of multinucleated giant cells.330,357-359 The needle-shaped crystals in radial fashion within the cytoplasm of adipocytes and histiocytes are quite characteristic of subcutaneous fat necrosis of the newborn. They are not exclusive, however, because they have also been described in lesions of sclerema neonatorum and poststeroid panniculitis. Furthermore, in some cases of stereotypical examples of subcutaneous fat necrosis of the newborn, serial sections through the block did not demonstrate these clefts.<sup>346</sup> In late-stage lesions there is septal fibrosis and areas of calcification may appear within the fat lobule.

Histopathologic differential diagnosis with lesions of sclerema neonatorum is straightforward because lesions of subcutaneous fat necrosis of the newborn show a dense inflammatory infiltrate of histiocytes and lymphocytes in the fat lobules. In lesions of sclerema neonatorum, the inflammatory infiltrate is characteristically lacking.<sup>360</sup>

In contrast to sclerema neonatorum, infants with subcutaneous fat necrosis of the newborn have an excellent prognosis and the subcutaneous plaques and nodules spontaneously regress in a few days with no sequelae. Recently, etidronate, a diphosphonate, has been proposed as effective treatment for the associated hypercalcemia that frequently

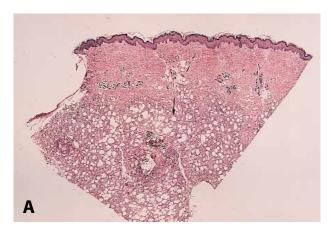

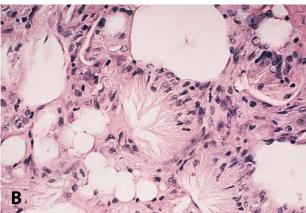

**Fig 21.** Histopathologic features of subcutaneous fat necrosis of the newborn. **A,** Scanning power shows a mostly lobular panniculitis (*arrow* indicates area enlarged in **B**). **B,** Higher magnification demonstrated narrow needle-shaped clefts radially arranged and surrounded by histiocytes. (**A** and **B,** Hematoxylin-eosin stain; original magnifications: **A,** ×20; **B,** ×200.)

appears in infants with subcutaneous fat necrosis of the newborn.<sup>361</sup>

#### Poststeroid panniculitis

Poststeroid panniculitis is another rare variant of mostly lobular panniculitis that has been reported in children who were receiving high doses of systemic corticosteroids and in whom the doses were decreased quickly or steroid therapy was suddenly withdrawn. The reasons why these infants received high doses of systemic corticosteroids were variable, including rheumatic fever, leukemia, nephrotic syndrome, and cerebral edema.<sup>362-370</sup>

Clinically, cutaneous lesions of poststeroid panniculitis consist of erythematous subcutaneous nodules that appear 1 to 10 days after cessation of high doses of systemic corticosteroids. Because the lesions develop mostly in those areas in which steroids induced the greatest accumulation of fat, subcutaneous nodules of poststeroid panniculitis appear mostly on the cheeks.

Histopathologically, lesions of poststeroid panniculitis show features similar to those of subcutaneous fat necrosis of the newborn. They consist of a mostly lobular panniculitis with an inflammatory infiltrate of foamy histiocytes and lymphocytes involving the fat lobules. Often, narrow strands of needle-shaped clefts are evident within the cytoplasm of some histiocytes,<sup>370</sup> although usually they are not as numerous as in subcutaneous fat necrosis of the newborn.

Lesions of poststeroid panniculitis gradually resolve during some weeks with no long-standing complications, except when ulceration occurs, leaving atrophic scars on the cheeks of the infant. If the diagnosis is established in early stages, readministration of high doses of systemic corticosteroid is indicated and then a slower and gradual decrease of the dose should be programmed

#### Gout panniculitis

Patients with hyperuricemia may show urate crystal deposition in the fat lobule of the subcutis. As in tophus, urate crystals causing lobular panniculitis show a needle-like shape, have a tendency to form sheaves, and are doubly refractile under polarized light. Surrounding the urate crystals of the fat lobule is a granulomatous reaction with macrophages and many multinucleated giant cells.<sup>371,372</sup>

#### **Crystal-storing histiocytosis**

Crystal-storing histiocytosis is a rare disease in which aggregations of histiocytes containing crystalline deposits of immunoglobulins are seen in the subcutaneous fat. Crystal-storing histiocytosis appearing as a lobular panniculitis has been described in a patient with lymphoblastic lymphoma.<sup>373</sup>

#### Cytophagic histiocytic panniculitis

Two different processes are included under the term cytophagic histiocytic panniculitis; one is an authentic panniculitis, namely cytophagic histiocytic panniculitis, whereas the other one is a lymphoma with clinical appearance of panniculitis. The preferred term for the latter is subcutaneous "panniculitic" lymphoma. This is a high-grade aggressive lymphoma, nearly always with cytotoxic T-cell immunophenotype.<sup>374</sup> These two processes differ from the etiologic, clinical, histopathologic, and biologic behavioral aspects.

Cytophagic histiocytic panniculitis was first described as a distinct entity by Winkelmann and Bowie<sup>375</sup> in 1980. They proposed the following histopathologic criteria: a mostly lobular panniculitis with inflammatory infiltrate in the fat lobules composed of histiocytes and mature T lymphocytes, and with cytophagocytosis that results from macrophages that contain intact or fragmented erythrocytes, leukocytes, or lymphocytes within their cytoplasm, which produce the so-called "bean-bag" cells. In our review of the literature, we have found approximately 40 well-documented cases of cytophagic histiocytic panniculitis.<sup>374-404</sup> An additional case considered to be sinus histiocytosis and massive lymphadenopathy (Rosai-Dorfman disease) showed lesions of lobular panniculitis with cytophagocytosis on the lower extremities and most likely represents an additional example of cytophagic histiocytic panniculitis. 405

Patients with cytophagic histiocytic panniculitis have a prolonged clinical course of the disease that lasts years and usually ends in a terminal state characterized by fever, hepatosplenomegaly, and pancytopenia secondary to hemocytophagocytosis involving the bone marrow.\* However, there are also well-documented examples of cytophagic histiocytic panniculitis with a benign clinical behavior, even after a long follow-up period ranging from 7 months to 28 years.† Genotypic studies on the lymphoid cells involving the subcutaneous fat lobule did not demonstrate monoclonality in either early disease or in the terminal phase,<sup>374</sup> and no evidence of latent or active Epstein-Barr virus (EBV) infection as determined by in situ hybridization or serologic studies has been found in these cases.<sup>374</sup> Most of the patients with cytophagic histiocytic panniculitis show favorable response to immunosuppressive therapy with prednisone<sup>389,391,395,404</sup> or cyclosporine.<sup>388,395,397,401</sup>

\*References 376, 377, 379-381, 384, 385, 390, 392, 393, 403. †References 383, 386-388, 391, 394-399, 401, 402, 404, 405.

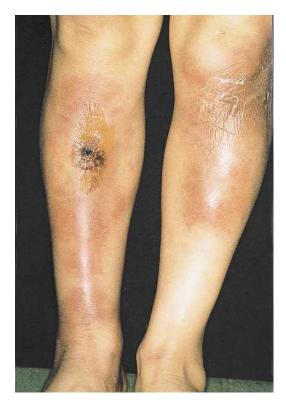

Fig 22. Subcutaneous T-cell lymphoma. Erythematous plaques and nodules on anterior aspect of the legs.

In contrast, subcutaneous "panniculitic" lymphoma is not a panniculitis, but a malignant neoplastic proliferation of T lymphocytes that involves the subcutaneous fat lobules, resulting in cutaneous lesions with the clinical appearance of panniculitis (Fig 22). Histopathologically, neoplastic lymphocytes involving the fat lobule show marked atypia, with large and hyperchromatic nuclei, karyorrhexis, and frequent atypical mitotic figures. Often atypical lymphocytes form a ring surrounding necrotic adipocytes (Fig 23). There are also histiocytes showing cytophagocytosis that involve not only the subcutaneous fat, but also the bone marrow. Most of the patients with subcutaneous "panniculitic" lymphoma have a short clinical course with early death despite aggressive treatment with chemotherapy or radiotherapy, or both. Approximately 40 cases of subcutaneous "panniculitic" lymphoma have been described in the literature.<sup>374,406-426</sup> Immunohistochemical studies have demonstrated that atypical lymphoid cells have a cytotoxic T-cell phenotype. Most of the neoplastic lymphocytes express CD3, CD8, and cytotoxic granular proteins (TIA-1 and perforin) and lack expression of CD4.409,411,417-420 In rare instances, subcutaneous "panniculitic" lymphoma showing a Bcell immunophenotype of the neoplastic lymphocytes has been described. 427-430 All but one case 416 of subcutaneous "panniculitic" lymphoma in which evidence of latent or active EBV infection has been investigated by serology, in situ hybridization, or PCR techniques yielded positive results.374,410,422,423,427 Those cases of subcutaneous "panniculitic" lymphoma in which genotypic studies have been performed showed monoclonality of the atypical lymphocytes involving the fat lobule. 409,410,413-416,422

In summary, cytophagic histiocytic panniculitis and subcutaneous "panniculitic" lymphoma are two

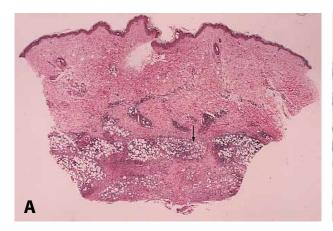

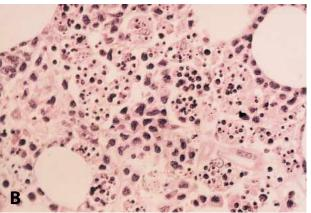

Fig 23. Histopathologic features of subcutaneous T-cell lymphoma. A, At scanning magnification lesion appears as a mostly lobular panniculitis (arrow indicates area enlarged in **B**). **B**, Higher magnification demonstrates atypical lymphocytes, some of them forming ring around necrotic adipocytes (upper right corner) and large macrophages with cytophagocytosis, socalled "bean-bag cells." (A and B, Hematoxylin-eosin stain; original magnifications: A, ×20; B,

different pathologic processes, that is, the former is a lobular panniculitis and the latter is a malignant lymphoma. These two different diseases have in common a histopathologic finding, namely, the presence of cytophagocytosis in the subcutaneous fat that may also extend to the bone marrow. Patients with cytophagic histiocytic panniculitis have no evidence of latent or active EBV infection and show a prolonged clinical course, whereas patients with subcutaneous "panniculitic" lymphoma have serologic and/or genotypic evidence of EBV infection and the lymphoproliferative process shows an aggressive biologic behavior with early death.

The patients recently described by Ruiz-Maldonado et al<sup>431</sup> with "edematous, scarring vasculitic panniculitis: a new multisystemic disease with malignant potential" probably represent examples of subcutaneous "panniculitic" lymphoma in children, and 3 of the 4 cases in which in situ hybridization investigation for EBV infection has been performed showed positive results.<sup>432</sup>

## Postirradiation pseudosclerodermatous panniculitis

Winkelmann et al433 recently described 4 cases of women with breast cancer that was treated by radical mastectomy and radiotherapy. These patients developed indurated erythematous plaques on the irradiated skin 1 to 6 months after radiotherapy. Histopathologic study showed hyalin collagen bundles in the dermis and subcutaneous septa and an inflammatory infiltrate of lymphocytes and plasma cells involving the fat lobules. In some areas, lipophagic granuloma was seen at the periphery of the fat lobule. The authors named these lesions "postirradiation pseudosclerodermatous panniculitis."

## **DISORDERS ERRONEOUSLY** CONSIDERED AS SPECIFIC VARIANTS OF **PANNICULITIS** (Table II)

## Weber-Christian disease

Weber-Christian disease is the term that has been classically used to refer to cases of mostly lobular panniculitis without vasculitis and systemic manifestations including fever and involvement of visceral fat tissue. Additional terms such as idiopathic nodular panniculitis, nodular panniculitis, and relapsing febrile nonsuppurative nodular panniculitis have been used as synonyms for Weber-Christian disease. The first cases of Weber-Christian disease as a distinct entity were described at the end of the 19th century and the beginning of the 20th century, 434-436 and similar cases appeared in the literature shortly afterward. 437-444 However, many cases originally considered as examples of Weber-Christian disease were

## Table II. Disorders erroneously considered as specific variants of panniculitis

- Weber-Christian disease
- Rothmann-Makai disease
- Lipomembranous or membranocystic panniculitis
- Eosinophilic panniculitis

later reclassified when other variants of lobular panniculitis, including erythema induratum of Bazin (nodular vasculitis), pancreatic panniculitis, and  $\alpha_1$ antitrypsin deficiency panniculitis, were separated as specific diseases. Currently many cases of lobular panniculitis may be attributed to specific causes, and, although some textbooks of dermatology<sup>445,446</sup> and dermatopathlogy<sup>37,447</sup> still include a section dedicated to Weber-Christian disease, most authors believe that Weber-Christian disease should no longer be considered a distinctive entity.445-447 An interesting recent report on this topic is that of White and Winkelmann, 448 who reviewed the clinical and histopathologic features of 30 cases of panniculitis previously diagnosed as Weber-Christian disease at the Mayo Clinic. A review of the biopsy specimens of these 30 patients led to the conclusion that 12 cases were actually examples of erythema nodosum, 6 cases corresponded to superficial thrombophlebitis, 5 cases were reclassified as factitial panniculitis, 3 cases were traumatic panniculitis, 1 case was cytophagic histiocytic panniculitis, 1 case turned out to be subcutaneous "panniculitic" lymphoma, and 1 case resulted from subcutaneous involvement by leukemia. The authors concluded that the term Weber-Christian disease should be abandoned as a diagnosis for cases of lobular panniculitis because now a more specific diagnosis may be rendered in most cases. We agree with them.

## Rothmann-Makai disease

Rothmann-Makai disease was the term used in the past to describe cases of relapsing nodular panniculitis similar to that of Weber-Christian disease, but with no fever or other systemic manifestations. 449,450 Rothmann-Makai disease is also an obsolete term that is no longer used.

## Lipomembranous or membranocystic panniculitis

Lipomembranous panniculitis was first described by Nasu, Tukahara, and Terayama<sup>451</sup> in 1973 as "membranous lipodystrophy." The authors considered the process as a specific and hereditary form of lobular panniculitis associated with anomalies of the long bones and neuropsychiatric manifestations.

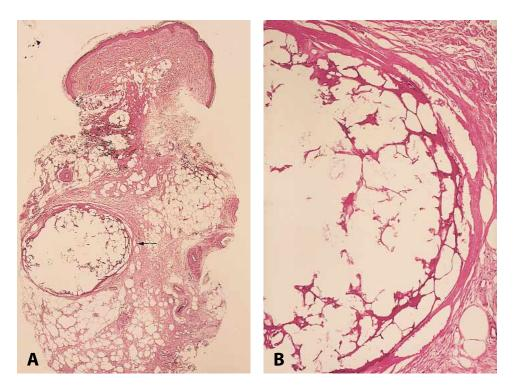

Fig 24. Histopathologic features of so-called lipomembranous or membranocystic panniculitis. A, Scanning power shows cystic structure in the fat lobule (arrow indicates area enlarged in B). B, Higher magnification demonstrates that eosinophilic membrane lined the cystic space with reticulated projections into the cystic cavity. (A and B, Hematoxylin-eosin stain; original magnifications: A, ×20; B, ×200.)

However, cases with identical histopathologic findings were described shortly afterwards in late-stage lesions of several variants of lobular panniculitis; thus the term *lipomembranous* or *membranocystic* fat necrosis was proposed to refer these histopathologic features in different types of panniculitis. These findings consist of cystic spaces in the fat lobule that result from necrosis of the adipocytes. The cystic spaces are lined with a homogeneous eosinophilic membrane with convoluted projections into the cystic cavity (Fig 24). These intracystic papillary projections stain brightly with periodic acid-Schiff and Sudan black and are resistant to diastase. 452-454 A case of lipomembranous fat necrosis showing myospherulosis, which consists of small bag structures containing tingible bodies that represent degenerated erythrocytes by lipids from adipocytes, has been recently described.455

Lipomembranous fat necrosis seems to be especially frequent in late-stage lesions of sclerosing panniculitis,63 although identical histopathologic findings have also been described in lesions of neutrophilic lobular panniculitis associated with rheumatoid arthritis, 10 erythema nodosum, 135 deep morphea,<sup>452</sup> lupus panniculitis,<sup>134</sup> traumatic panni-

culitis,266 panniculitis associated with dermatomyositis,142,456 subcutaneous "panniculitic" lymphoma,457 septal458 and lobular459 panniculitis associated with Behçet's syndrome, arterial ischemia<sup>460</sup> and venous insufficiency<sup>63,65,66,461</sup> of the lower extremities, and diabetic microangiopathy. 462,463 Some authors distinguish between a primary lipomembranous panniculitis, when only the cystic structures are seen in the fat lobules, and secondary lipomembranous panniculitis when additional histopathologic features of a more specific variant of lobular panniculitis are present. 276,453,454 Probably, those cases considered to be primary lipomembranous panniculitis represent late-stage lesions of different types of lobular panniculitis and therefore are also examples of secondary lipomembranous panniculitis in which no other more specific histopathologic findings may be identified. In our opinion, the so-called lipomembranous or membranocystic panniculitis is a histopathologic pattern, but not a specific variant of panniculitis.

## Eosinophilic panniculitis

Eosinophilic panniculitis is the term used to refer to those cases of septal or lobular panniculitis in which eosinophils predominate in the inflammatory infiltrate. Eosinophilic panniculitis is also a histopathologic pattern rather than a distinct entity. It has been described in several types of panniculitis and other inflammatory disorders involving the skin, including erythema nodosum, deep insect bites, narcotic dependency with injection granuloma, asthma, atopic dermatitis, psychiatric diseases, thyroid diseases, parotitis, glomerulonephritis, sarcoidosis, bacterial infections, infestation with the parasites Gnathostoma and Toxocara canis, leukocytoclastic vasculitis, systemic vasculitis, Well's syndrome, lupus panniculitis, deep morphea, Sjögren's syndrome, Tor B-cell lymphoma, leukemia, and solid neoplasms. 133,464-470 This wide spectrum of disparate disorders indicates that eosinophilic panniculitis is a nonspecific reactive process, and the presence of eosinophils in the subcutaneous fat should be followed by pertinent clinical and laboratory investigations to rule out an associated systemic process.<sup>468</sup>

Many colleagues contributed clinical photographs, histopathologic slides, or other material for this review. We are grateful to the following clinicians and pathologists: A. Bernard Ackerman, MD (United States); Adolfo Aliaga, MD (Spain); J. Andrew Carlson, MD (United States); Carlos Díaz, MD (Germany); Heinz Kutzner, MD (Germany); Arno Rutten, MD (Germany); Omar Sangueza, MD (United States); and H. Peter Soyer, MD (Austria). Catherine Sangueza read and corrected the manuscript.

#### REFERENCES

- 1. Murphy GF, Sanchez NP, Flynn TC, Sanchez JL, Mihm MC Jr, Soter NA. Erythema nodosum leprosum: nature and extent of the cutaneous microvascular alterations. J Am Acad Dermatol 1986:14:59-69.
- 2. Vazquez Botet M, Sanchez JL. Erythema nodosum leprosum. Int J Dermatol 1987;26:436-7.
- 3. Walters MFR. An internationally controlled double blind trial of thalidomide in severe erythema nodosum leprosum. Lepr Rev 1971;42:26-42.
- 4. Moschella SL. The lepra reaction with necrotizing skin lesions: a report of six cases. Arch Dermatol 1967;95:565-75.
- 5. Pursley TV, Jacobson RR, Apisarnthanarax P. Lucio's phenomenon. Arch Dermatol 1980;116:201-4.
- 6. Rea TH, Ridley DS. Lucio's phenomenon: a comparative histological study. Int J Lepr 1979;47:161-6.
- 7. Anstey A, Wilkinson JD, Wojnarowska F, Kirk A, Gowers L. Pustular panniculitis in rheumatoid arthritis. J R Soc Med 1991;84:307-8.
- 8. Kuniyuki S, Shindow K, Tanaka T. Pustular panniculitis in a patient with rheumatoid arthritis. Int J Dermatol 1997;36:292-3.
- 9. Newton J, Wojnarowska FT. Pustular panniculitis in rheumatoid arthritis. Br J Dermatol 1988;119:97-8.
- 10. Tran T-A N, DuPree M, Carlson JA. Neutrophilic lobular (pustular) panniculitis associated with rheumatoid arthritis: a case report and review of the literature. Am J Dermatopathol 1999:21:247-52.
- 11. Bazin E. Leçons théoriques et cliniques sur la scrofule. 2nd ed. Paris: A. Delahaye; 1861. p. 146.

- 12. Cribier B, Grosshans E. Erythéme induré de Bazin: concept et terminology obsolétes. Ann Dermatol Venereol 1990;117:937-
- 13. Galloway J. A probable case of Bazin's disease. Br J Dermatol 1899:11:206-7.
- 14. Whitfield A. On the nature of the disease known as erythema induratum scrofulosorum. Br J Dermatol 1901;13:386-7.
- 15. Whitfield A. A further contribution to our knowledge of erythema induratum. Br J Dermatol 1905;15:241-7.
- 16. Montgomery H, O'Leary PA, Barker NW. Nodular vascular diseases of the legs: erythema induratum and allied conditions. JAMA 1945;128:335-45.
- 17. Ryan TJ, Wilkinson DS. Cutaneous vasculitis ("angiitis"). In: Rook A, Wilkinson DS, Ebling FJD, editors. Textbook of dermatology. 1st, 2nd, and 3rd eds. Oxford (UK): Blackwell Scientific Publications; 1968, 1972, and 1979.
- 18. de Moragas JM. Nodules-on-the leg syndrome. In: Fitzpatrick TB, Arndt KA, Clark WH, et al, editors. Dermatology in general medicine. New York: McGraw-Hill; 1971. p. 1471-81.
- 19. Wolff K. Mycobacterial diseases: Tuberculosis. In: Fitzpatrick TB, Arndt KA, Clark WH, et al, editors. Dermatology in general medicine. New York: McGraw-Hill; 1971. p. 1743-68.
- 20. Wolff K, Tappenier G, Wolf K. Mycobacterial diseases: tuberculosis and atypical mycobacterial infections. In: Fitzpatrick TB, Eisen AZ, Wolff K, editors. Dermatology in general medicine. 3rd ed. New York: McGraw-Hill; 1987. p. 2152-80.
- 21. Baselga E, Margall N, Barnadas MA, Coll P, de Moragas JM. Detection of Mycobacterium tuberculosis DNA in lobular granulomatous panniculitis (erythema induratum-nodular vasculitis). Arch Dermatol 1997;133:457-62.
- 22. Faizal M, Jimenez G, Burgos C, del Portillo P, Romero RE, Elkin-Patarroyo M. Diagnosis of cutaneous tuberculosis by polymerase chain reaction using a species-specific gene. Int J Dermatol 1996:35:185-8.
- 23. Degitz K, Messer G, Schirren H, Clessen V, Meurer M. Successful treatment of erythema induratum of Bazin following rapid detection of mycobacterial DNA by polymerase chain reaction. Arch Dermatol 1993;129:1619-20.
- 24. Schneider JW, Geiger DH, Rossouw DJ, Jordaan HF, Victor T, van Helden PD. Mycobacterium tuberculois DNA in erythema induratum of Bazin. Lancet 1993;342:747-8.
- 25. Schneider JW, Jordaan HF, Geiger DH, Victor T, van Helden PD, Rossouw DJ. Erythema induratum of Bazin: a clinicopathologic study of 20 cases and detection of Mycobacterium tuberculosis DNA in skin lesions by polymerase chain reaction. Am J Dermatopathol 1995;17:350-6.
- 26. Lopez-Estebaranz JL, Iglesias Diez L. Paniculitis lobulillar; eritema indurado-vasculitis nodular: utilidad de la reacción en cadena de la polimerasa en el diagnóstico etiopatogénico. In: Peyri Rey J, editor. Actualización en dermatología. Madrid: Aula Médica; 1994. p. 67-78.
- 27. Degitz K. Detection of mycobacterial DNA in the skin. Arch Dermatol 1996;132:71-5.
- 28. Penneys NS, Leonardi CL, Cook S, Blauvelt A, Rosemberg S, Eells LD, et al. Identification of Mycobacterium tuberculosis DNA in five different types of cutaneous lesions by polymerase chain reaction. Arch Dermatol 1993;129:1594-8.
- 29. Yen A, Rady PL, Cortes-Franco R, Tyring SK. Detection of Mycobacterium tuberculosis in erythema induratum of Bazin using polymerase chain reaction. Arch Dermatol 1997;133: 532-3.
- 30. Ackerman AB. Histologic diagnosis of inflammatory skin diseases. Philadelphia: Lea & Febiger; 1978. p. 779-825.
- 31. Black M. Panniculitis. J Cutan Pathol 1985;12:366-80.
- 32. Degos R. Dermatologie. Paris: Flammarion; 1953. p. 578.
- 33. Patterson JW. Panniculitis. In: Farmer ER, Hood AF, editors.

- Pathology of the skin. E Norwalk (CT): Appleton & Lange; 1990. p. 288-306.
- 34. McKee PH. Diseases of the subcutaneous fat. In: Pathology of the skin. Philadelphia: Lippincott; 1989. 10:1-1018.
- 35. Lever WF, Schaumburg-Lever G. Histopathology of the skin. 7th ed. Philadelphia: Lippincott; 1990. p. 269-83.
- 36. Weedon D. Panniculitis. In: Skin pathology. Edinburgh: Churchill-Livingstone; 1997, p. 441-56.
- 37. McNutt NS, Moreno A, Contreras F. Inflammatory diseases of the subcutaneous fat. In: Elder D, Elenitsas R, Jaworsky C, Johnson B, editors. Lever's Histopathology of the skin. 8th ed. Philadelphia: Lippincott-Raven; 1997. p. 429-55.
- 38. Sánchez Yus E, Simón P, San Vico D. ¿Vena o arteria? Una cuestión decisiva en patología hipodérmica. Piel 1987;2:213-7.
- 39. Schneider JW, Jordaan HF. The histopathologic spectrum of erythema induratum of Bazin. Am J Dermatopathol 1997;19: 323-33.
- 40. Anderson S. Erythema induratum (Bazin) treated with isoniazid. Acta Derm Venereol (Stockh) 1970;50:65-8.
- 41. Grosset JH. Present status of chemotherapy for tuberculosis. Rev Infect Dis 1989;11(Suppl 2):347-52.
- 42. Gracey DR. Tuberculosis in the world today. Mayo Clin Proc 1988;63:1251-5.
- 43. Sensi P. Approaches to the development of new antituberculosis drugs. Rev Infect Dis 1989;11(Suppl 2):467-70.
- 44. Ollert MW, Thomas P, Korting HC, Schraut W, Braun-Falco O. Erythema induratum of Bazin: evidence of T-lymphocyte hyperresponsiveness to purified protein derivate of tuberculin—report of two cases and treatment. Arch Dermatol 1993:129:469-73.
- 45. Feiwel M, Munro DD. Diagnosis and treatment of erythema induratum (Bazin). Br Med J 1965;1:1109-11.
- 46. Kuramoto K, Aiba S, Tagam H. Erythema induratum of Bazin as a type of tuberculid. J Am Acad Dermatol 1990;22:612-6.
- 47. Rademaker M, Lowe DG, Munro DD. Erythema induratum (Bazin's disease). J Am Acad Dermatol 1989;21:740-5.
- 48. Schulz EJ, Whiting DA. Treatment of erythema nodosum and nodular vasculitis with potassium iodide. Br J Dermatol 1976;
- 49. Hoti H, Imamura S, Danno K, Ofuji S. Potassium iodide in the treatment of erythema nodosum and nodular vasculitis. Arch Dermatol 1981;117:29-31.
- 50. Rankin GB, Watts HD, Melnyck CS, Kelley ML Jr. National cooperative Crohn's disease study: extraintestinal manifestations and perianal complications. Gastroenterology 1979;77:914-
- 51. Gregory B, Ho VC. Cutaneous manifestations of gastrointestinal disorders. Part II. J Am Acad Dermatol 1992;26:371-83.
- 52. Levine N, Bangert J. Cutaneous granulomatosis in Crohn's disease. Arch Dermatol 1982;118:1006-9.
- 53. McCallum DI, Kinmont PDC. Dermatological manifestations of Crohn's disease. Br J Dermatol 1968;80:1-8.
- 54. Paller AS. Cutaneous changes associated with inflammatory bowel disease. Pediatr Dermatol 1986;3:439-45.
- 55. Kahn El, Daum F, Aiges HW, Silverberg M. Cutaneous polyarteritis nodosa associated with Crohn's disease. Dis Colon Rectum 1980:23:258-62.
- 56. Chalvardjian A, Nethercott JR. Cutaneous granulomatous vasculitis associated with Crohn's disease. Lancet 1970;1:648-50.
- 57. Dyer NH, Verbov JL, Dawson AM, Borrie PF, Stansfeld AG. Cutaneous polyarteritis nodosa associated with Crohn's disease. Lancet 1970:1:648-50.
- 58. Feurle GE. Regional enteritis and polyarteritis nodosa. Gastroenterology 1977;72:560-1.
- 59. Solley GO, Winkelmann RK, Rovelstad RA. Correlation between regional enteritis and cutaneous polyarteritis nodosa: two

- cases and review of the literature. Gastroenterology 1975;69:
- 60. Goslen JB, Graham W, Lazarus GS. Cutaneous polyarteritis nodosa: report of a case associated with Crohn's disease. Arch Dermatol 1983;119:326-9.
- 61. Verbov J, Stansfeld AG. Cutaneous polyarteritis nodosa and Crohn's disease. Trans St John's Hosp Dermatol Soc 1972;58: 261-8
- 62. Ackerman AB, Chongchitnant N, Sanchez JL, Guo Y, Bennin B, Reichel M, et al. Histologic diagnosis of inflammatory skin diseases: an algorithmic method based on pattern analysis. 2nd ed. Baltimore: Williams & Wilkins; 1997. p. 261-4.
- 63. Jorizzo JL, White WL, Zanolli MD, Greer KE, Solomon AR, Jetton RL. Sclerosing panniculitis: a clinicopathologic assessment. Arch Dermatol 1991;127:554-8.
- 64. Cantwell AR Jr, Kelso DW, Rowe L. Hypodermitis sclerodermiformis and unusual acid-fast bacteria. Arch Dermatol 1979; 115:449-52.
- 65. Kirsner RS, Pardes JB, Eaglstein WH, Falanga V. The clinical spectrum of lipodermatosclerosis. J Am Acad Dermatol 1993;28:
- 66. Alegre VA, Winkelmann RK, Aliaga A. Lipomembranous changes in chronic panniculitis. J Am Acad Dermatol 1988;19:
- 67. Selye H. Calciphylaxis. Chicago: University of Chicago Press;
- 68. Hafner J, Keusch G, Wahl C, Sauter B, Hurlimann A, Von Weizsacker F, et al. Uremic small artery disease with medial calcification and intimal hyperplasia (so-called calciphylaxis): a complication of chronic renal failure and benefit from parathyroidectomy. J Am Acad Dermatol 1995;33:954-62.
- 69. Ivker RA, Woosley J, Briggman RA. Calciphylaxis in three patients with end-stage renal disease. Arch Dermatol 1995; 131:63-8.
- 70. Oh DH, Eulau D, Tokugawa DA, McGuire JS, Kohler S. Five cases of calciphylaxis and a review of the literature. J Am Acad Dermatol 1999;40:979-87.
- 71. Fader DJ, Kang S. Calciphylaxis without renal failure. Arch Dermatol 1996;132:837-8.
- 72. Fisher AH, Morris DJ. Pathogenesis of calciphylaxis: study of three cases and literature review. Hum Pathol 1995;26:1055-
- 73. Walsh JS, Fairley JA. Calcifying disorders of the skin. J Am Acad Dermatol 1995;33:693-706.
- 74. Mehta RL, Scott G, Sloan JA, Francis CW. Skin necrosis associated with acquired protein C deficiency in patients with renal failure and calciphylaxis. Am J Med 1990;88:252-7.
- 75. Cockerell CJ, Dolan FT. Widespread cutaneous and systemic calcification (calciphylaxis) in patients with the acquired immunodeficiency syndrome and renal disease. J Am Acad Dermatol 1992;26:559-62.
- 76. Lugo-Somolinos A, Sanchez JL, Mendez-Coll J. Calcifying panniculitis associated with polycystic kidney disease and chronic renal failure. J Am Acad Dermatol 1990;22:743-7.
- 77. Richens G, Piepkorn MW, Krueger GG. Calcifying panniculitis associated with renal failure. J Am Acad Dermatol 1982;6:537-9.
- 78. Grob JJ, Legre R, Bernocchio P, Payan MJ, Andrac L, Bonerandi JJ. Calcifying panniculitis and kidney failure: considerations on pathogenesis and treatment of calciphylaxis. Int J Dermatol
- 79. Lowry LR, Tschen JA, Wolf JF, Yen A. Calcifying panniculitis and systemic calciphylaxis in an end-stage renal patient. Cutis 1993;51:245-7.
- 80. Dahl PR, Winkelmann RK, Connolly SM. The vascular calcification: cutaneous necrosis syndrome. J Am Acad Dermatol 1995; 33:53-8.

- 81. Winkelmann RK, Keating FR. Cutaneous vascular calcification, gangrene and hyperparathyroidism. Br J Dermatol 1970;83: 263-8.
- 82. Wood JC, Monga M, Hellstrom WJG. Penile calciphylaxis. Urology 1997;50:622-4.
- 83. Fariña MC, de Sequera P, Soriano ML, Sierra MP, Grilli R, Escalonilla P, et al. Calcifilaxis. Actas Dermosifiliogr 1997;88:
- 84. Nikko AP, Dunningan M, Cockerell CJ. Calciphylaxis with histologic changes of pseudoxanthoma elasticum. Am J Dermatopathol 1996;18:396-9.
- 85. Solomon AR, Comité SL, Headington JT. Epidermal and follicular calciphylaxis. J Cutan Pathol 1988;15:282-3.
- 86. Lipsker D, Chosidow O, Martinez F, Challier E, Frances C. Lowcalcium dialysis in calciphylaxis. Arch Dermatol 1997;133:
- 87. Vassa N, Twardowski ZJ, Campbell J. Hyperbaric oxygen therapy in calciphylaxis-induced skin necrosis in a peritoneal dialysis patient. Am J Kidney Dis 1994;23:878-81.
- 88. Elamin EM, McDonald AB. Calcifying panniculitis with renal failure: a new management approach. Dermatology 1996; 192:156-9.
- 89. Greer KE, Cooper PH, Campbell F, Westervelt FB Jr. Primary oxalosis with livedo reticularis. Arch Dermatol 1980;116:213-4.
- 90. Ohtake N, Uchiyama H, Furue M, Tamaki K. Secondary cutaneous oxalosis: cutaneous deposition of calcium oxalate dihydrate after long-term hemodialysis. J Am Acad Dermatol 1994; 31:368-72
- 91. Fayemi AO, Ali M, Braun FV. Oxalosis in hemodialysis patients: a pathologic study of 80 cases. Arch Pathol Lab Med 1979; 103:58-62
- 92. Isonokami M, Nishida K, Okada N, Yoshikawa K. Cutaneous oxalate granulomas in a haemodialysed patient: report of a case with unique clinical features. Br J Dermatol 1993;128: 690-2.
- 93. Arbus GS, Sinderman S. Oxalosis with peripheral gangrene. Arch Pathol 1974;97:107-10.
- 94. Somach SC, Davis BR, Paras FA, Petrelli M, Behmer ME. Fatal cutaneous necrosis mimicking calciphylaxis in a patient with type 1 primary hyperoxaluria. Arch Dermatol 1995;131:821-3.
- 95. Spiers EM, Sanders DY, Omura EF. Clinical and histologic features of primary oxalosis. J Am Acad Dermatol 1990;22:952-6.
- 96. Winship IM, Saxe NP, Hugel H. Primary oxalosis: an unusual cause of livedo reticularis. Clin Exp Dermatol 1991;16:367-70.
- 97. Baethge BA, Sanusi DI, Landreneau MD, Rohr MS, McDonald JC. Livedo reticularis and peripheral gangrene associated with primary hyperoxaluria. Arthritis Rheum 1988;31:1199-203.
- 98. Gupta AK, Billings JK, Headington JT. Multisystemic crystalline deposits. Arch Dermatol 1989;125:551-6.
- 99. Watts RWE, Danpure CJ, DePauw L, Toussaint C, and the European Study Group on Transplantation in Hyperoxaluria Type I. Combined liver-kidney transplantations for primary hyperoxaluria type I: the European experience. Nephrol Dial Transplant 1991;6:502-11.
- 100. Warwick W, Ruttenberg HD, Quie PG. Sclerema neonatorum: a sign not a disease. JAMA 1963;184:680-3.
- 101. Kellum RE, Ray TL, Brown GR. Sclerema neonatorum: report of a case and analysis of subcutaneous and epidermal lipids by chromatographic methods. Arch Dermatol 1968;97:372-80.
- 102. Pasyk K. Sclerema neonatorum: light microscopic studies. Virchows Arch Pathol Anat 1980;388:87-103.
- 103. Zeek P, Madden EM. Sclerema adiposum neonatorum of both internal and external adipose tissue. Arch Pathol 1946;41: 166-72.
- 104. Flory CM. Fat necrosis of the newborn. Arch Pathol 1948;45: 278-88.

- 105. Pearse RG, Sauer PJ. Exchange transfusion in treatment of serious infection in the newborn and sclerema neonatorum. Arch Dis Child 1978;53:262.
- 106. Rotman H. Cold panniculitis in children. Arch Dermatol 1966; 94:720-1.
- 107. Duncan WC, Freeman RG, Heaton CL. Cold panniculitis. Arch Dermatol 1966:94:722-4.
- 108. Ter Poorten JC, Hebert AA, Ilkiw R. Cold panniculitis in a neonate. J Am Acad Dermatol 1995;33:383-5.
- 109. Epstein AH Jr, Oren ME. Popsicle panniculitis. N Engl J Med 1970;282:966-7.
- 110. Day S, Klein BL. Popsicle panniculitis. Pediatr Emerg Care 1992; 8:91-3.
- 111. Solomon LM, Beerman H. Cold panniculitis. Arch Dermatol 1963:88:897-900
- 112. Beachan BE, Cooper PH, Buchanan CS, Weary PE. Equestrian cold panniculitis in women. Arch Dermatol 1980;116:1025-7.
- 113. Wall LM, Smith NP. Perniosis: a histopathological review. Clin Exp Dermatol 1981;6:263-71.
- 114. Díaz Jouanen E, DeHoratius RJ, Alarcón-Segovia D, Messner RP. Systemic lupus erythematosus presenting as panniculitis (lupus profundus). Ann Intern Med 1975;82:376-9.
- 115. Tuffanelli DL. Lupus erythematosus panniculitis (profundus): clinical and immunologic studies. Arch Dermatol 1971;103: 231-42.
- 116. Cernea SS, Kihara SM, Sotto MN, Videla MAC. Lupus mastitis. J Am Acad Dermatol 1993;29:343-6.
- 117. De Bandt M, Ribard P, Meyer O, Kahn MF, Grossin M, Gachot B. Mastite lupique revelatrice d'un lupus systemique avec syndrome des antiphospholipides. Ann Med Interne (Paris) 1993;144:147-50.
- 118. Holland NW, McKnight K, Challa VR, Agudelo CA. Lupus panniculitis (profundus) involving the breast: report of 2 cases and review of the literature. J Rheumatol 1995;22:344-6.
- 119. Magee KL, Hymes SR, Rapini R, Yeakley JW, Jordon RE. Lupus erythematosus profundus with periorbital swelling and proptosis. J Am Acad Dermatol 1991;24:288-90.
- 120. Jordan DR, McDonald H, Olberg B, McKim D, McKendry R. Orbital panniculitis as the initial manifestation of systemic lupus erythematosus. Ophthal Plast Reconstr Surg 1993;9:71-5.
- 121. White WL, Sherertz EF, Berg D, Clark RE. Periparotid lupus erythematosus panniculitis: clinicopathologic correlation of two cases presenting as primary parotid disease. Arch Pathol Lab Med 1993;117:535-9.
- 122. Ogura N, Fujisaku A, Jodo S, Ihikawa K, Tsutsumi A, Mukai M, et al. Lupus erythematosus profundus around the salivary glands: a case resembling submandibular gland disease. Lupus 1997;6:477-9.
- 123. Stork J, Vosmik F. Lupus erythematosus panniculitis with morphea-like lesions. Clin Exp Dermatol 1994;19:79-82.
- 124. Tada J, Arata J, Katayama H. Linear lupus erythematosus profundus in a child. J Am Acad Dermatol 1991;24:871-4.
- 125. Nitta Y. Lupus erythematosus profundus associated with neonatal lupus erythematosus. Br J Dermatol 1997;136:112-4.
- 126. Watanabe T, Tsuchida T. Lupus erythematosus profundus: a cutaneous marker for a distinct clinical subset? Br J Dermatol 1996:134:123-5.
- 127. Winkelmann RK. Panniculitis in connective tissue disease. Arch Dermatol 1983;119:336-44.
- 128. Winkelmann RK, Peters MS. Lupus panniculitis. Dermatol Update 1982:135-52.
- 129. Izumi AK, Takiguchi P. Lupus erythematosus panniculitis. Arch Dermatol 1983;119:61-4.
- 130. Sanchez NP, Peters MS, Winkelmann RK. The histopathology of lupus erythematosus panniculitis. J Am Acad Dermatol 1981; 5:673-80.

- 131. Harris RB, Duncan SC, Ecker RI, Winkelmann RK. Lymphoid follicles in subcutaneous inflammatory disease. Arch Dermatol 1979;115:442-3.
- 132. Ackerman AB, Jacobson M, Vitale P. Clues to diagnosis in dermatopathology; vol I. Chicago: ASCP Press; 1991. p. 397-400.
- 133. Peters MS, Su WPD. Eosinophils in lupus panniculitis and morphea profunda. J Cutan Pathol 1991;18:189-92.
- 134. Kuwabara H, Uda H, Saito K. A light and electron microscopical study of membranocystic lesions in a case of lupus erythematosus profundus. Acta Pathol Jpn 1991;41:286-90.
- 135. Snow JL, Su WPD. Lipomembranous (membranocystic) fat necrosis: clinicopathologic correlation of 38 cases. Am J Dermatopathol 1996;18:151-5.
- 136. Yell JA, Burge SM. Lupus erythematosus profundus treated with clobetasol propionate under hydrocolloid dressing. Br J Dermatol 1993;128:103.
- 137. Fox JN, Klapman MH, Rowe L. Lupus profundus in children: treatment with hydroxychloroquine. J Am Acad Dermatol 1987:16:839-44.
- 138. Yamada Y, Dekio S, Jidai J, Ozasa S. Lupus erythematosus profundus: report of a case treated with dapsone. J Dermatol 1989;16:379-82.
- 139. Janis JF, Winkelmann RK. Histopathology of the skin in dermatomyositis. Arch Dermatol 1968;97:640-50.
- 140. Neidenbach PJ, Sahn EE, Helton J. Panniculitis in juvenile dermatomyositis. J Am Acad Dermatol 1995;33:305-7.
- 141. Fusade T, Belanyi P, Joly P, Thomide E, Mihout MF, Lauret PH. Subcutaneous changes in dermatomyositis. Br J Dermatol 1993:128:451-3.
- 142. Winkelman WJ, Billick RC, Srolovitz H. Dermatomyositis presenting as panniculitis. J Am Acad Dermatol 1990;23:127-8.
- 143. Commens C, O'Neill P, Walker G. Dermatomyositis associated with multifocal lipoatrophy. J Am Acad Dermatol 1990;22:966-9.
- 144. Ishikawa O, Tamura A, Ryuzaki K, Kurosawa M, Miyachi Y. Membranocystic changes in the panniculitis of dermatomyositis. Br J Dermatol 1996;134:773-6.
- 145. Molnar K, Kemeny L, Korom I, Dobozy A. Panniculitis in dermatomyositis: report of two cases. Br J Dermatol 1998;139:
- 146. Raimer SS, Soloman AR, Daniels JC. Polymyositis presenting with panniculitis. J Am Acad Dermatol 1985;13:366-9.
- 147. Sibrack LA, Goutermann IH. Cutaneous manifestations of pancreatic diseases. Cutis 1978;21:763-8.
- 148. Levine N, Lazarus GS. Subcutaneous fat necrosis associated with pancreatic disease. Arch Dermatol 1976;112:993-4.
- 149. Brown R, Buckley R, Keley M. Pancreatic panniculitis. J Clin Oncol 1997;15:3418-9.
- 150. Lee MS, Lowe PM, Nevell DF, Fryer J, Le Guay J. Subcutaneous fat necrosis following traumatic pancreatitis. Australas J Dermatol 1995;36:196-8
- 151. Lopez A, Garcia Estan J, Marras C, Castaño M, Rojas JM, Garre C, et al. Pancreatitis associated with pleural-mediastinal pseudocyst, panniculitis and polyarthritis. Clin Rheumatol 1998;17:
- 152. Lambiase P, Seery JP, Taylor-Robinson SD, Thompson JN, Hughes JM, Walters JR. Resolution of panniculitis after placement of pancreatic duct stent in chronic pancreatitis. Am J Gastroenterol 1996;91:1835-7.
- 153. Zellman GL. Pancreatic panniculitis. J Am Acad Dermatol 1996;
- 154. Francombe J, Kingsnorth AN, Tunn E. Panniculitis arthritis and pancreatitis. Br J Rheumatol 1995;34:680-3.
- 155. Dhawan SS, Jimenez Acosta F, Poppiti RJ Jr, Barkin JS. Subcutaneous fat necrosis associated with pancreatitis: histochemical and electron microscopic findings. Am J Gastroenterol 1990;85:1025-8.

- 156. Berman B, Conteas C, Smith B, Leoong S, Hornbeck L. Fatal pancreatitis presenting with subcutaneous fat necrosis. J Am Acad Dermatol 1987;17:359-64.
- 157. Cheng KS, Stansby G, Law N, Gardham R. Recurrent panniculitis as the first clinical manifestation of recurrent acute pancreatitis to cholelithiasis. J R Soc Med 1996;89:105P-6P.
- 158. Hughes PSH, Apisarnthanarax P, Mullins JF. Subcutaneous fat necrosis associated with pancreatic disease. Arch Dermatol 1975;111:506-10.
- 159. Kuerer H, Shim H, Pertsemlidis D, Unger P. Functioning pancreatic acinar cell carcinoma: immunohistochemical and ultrastructural analyses. Am J Clin Oncol 1997;20:101-7.
- 160. Durden FM, Variyam E, Chren MM. Fat necrosis with features of erythema nodosum in a patient with metastatic pancreatic carcinoma. Int J Dermatol 1996;35:39-41.
- 161. Hudson-Peacock MJ, Regnard CF, Farr PM. Liquefying panniculitis associated with acinous carcinoma of the pancreas responding to octreotide. J R Soc Med 1994;87:361-2.
- 162. Good AE, Schnitzer B, Kawanishi H, Demetropoulos C, Rapp R. Acinar pancreatic tumor with metastatic fat necrosis: report of case and review of the rheumatic manifestations. Am J Dig Dis 1976;21:978-87.
- 163. Millns JL, Evans HL, Winkelmann RK. Association of islet cell carcinoma of the pancreas with subcutaneous fat necrosis. Am J Dermatopathol 1979;1:273-80.
- 164. Lewis CT III, Tschen JA, Klima M. Subcutaneous fat necrosis associated with pancreatic islet cell carcinoma. Am J Dermatopathol 1991;13:52-6.
- 165. Burdick C. Subcutaneous fat necrosis associated with pancreatic islet cell tumor. Am J Dermatopathol 1992;14:181.
- 166. Segurado Rodríguez A, Guerra Tapia A, Jaén Olasolo P, Cuevas Santos J. Paniculitis pancreática: estudio de 12 casos y valoración comparativa de sus caracteres epidemiológicos, clínicos, histopatológicos y terapeúticos. Actas Dermosifiliogr 1999:90:227-34.
- 167. Haber RM, Assad DM. Panniculitis associated with a pancreas divisum. J Am Acad Dermatol 1986;14:331-4.
- 168. Cabie A, Franck N, Gaudric M, Gorin I, Lessana-Leibowitch M, Escande JP. Panniculitis nodulaire recidivante associée à un pancreas divisum. Ann Dermatol Venereol 1993;120:299-301.
- 169. Kobayashi H, Itoh H, Shima N, Kudoh T, Shibuya K, Maekawa T, et al. Periduodenal panniculitis due to spontaneous rupture of a pancreatic pseudocyst into the duodenum. Abdom Imaging 1995;20:106-8.
- 170. Nizze H, Hempel A, Paech R. Pankreatitische Pseudozyste mit Vena cava-Arrosion, nekrotisierender Panniculitis und Polyarthropathie. Pathologe 1986;7:348-52.
- 171. Lee SH, Bodensteiner D, Eisman S, Dixon AY, McGregor DH. Chronic relapsing pancreatitis with pseudocyst erosion into the portal vein and disseminated fat necrosis. Am J Gastroenterol 1985;80:452-8.
- 171. Reynaud D, Arlic L, Escourrou J, Bonnet E, Duffaut M. Traitment endoscopique d'une cytosteatonecrose secondaire a une fistule pancreaticovasculaire: a propos d'un case. Rev Med Interne 1998;19:123-7.
- 173. Detlefs RL. Drug-induced pancreatitis presenting as subcutaneous fat necrosis [letter]. J Am Acad Dermatol 1985;13:305-7.
- 174. Forstrom L, Winkelmann RK. Acute generalized panniculitis with amylase and lipase in skin. Arch Dermatol 1975;111:497-502.
- 175. Martínez Escribano JA, Pedro F, Sabater V, Quecedo E, Navarro V, Aliaga A. Acute exanthem and pancreatic panniculitis in a patient with primary HIV infection and haemophagocytic syndrome. Br J Dermatol 1996;134:804-7.
- 176. Herrera Sanchez M, Suarez Fernández R, Gomez Calcerrada MR. Single nodule pancreatic panniculitis. Dermatology 1996; 193:269.

- 177. Dahl PR, Su WPD, Cullimore KC, Dicken CH. Pancreatic panniculitis. J Am Acad Dermatol 1995;33:413-7.
- 178. Sorensen EV. Subcutaneous fat necrosis in pancreatic disease: a review and two new case reports. J Clin Gastroenterol 1988;10:71-5.
- 179. Potts DE, Mass MF, Iseman MD. Syndrome and pancreatic disease, subcutaneous fat necrosis and polyserositis: case report and review of the literature. Am J Med 1975;58:417-23.
- 180. Mullin GT, Caperton EM Jr, Crespin SR, Williams RC Jr. Arthritis and skin lesions resembling erythema nodosum in pancreatic disease. Ann Intern Med 1968;68:75-87.
- 181. Tannenbaum H, Anderson LG, Schur PH. Association of polyarthritis, subcutaneous nodules, and pancreatic disease. J Rheumatol 1975;2:15-20.
- 182. Saag KG, Niemann TH, Warner CA, Naides SJ. Subcutaneous pancreatic fat necrosis associated with acute arthritis. J Rheumatol 1992:19:630-2.
- 183. Cox NH, Ramsay B, Dobson C, Comaish JS. Woody hands in a patient with pancreatic carcinoma: a variant of cancer-associated fasciitis-panniculitis syndrome. Br J Dermatol 1996;135:995-8.
- 184. Fine RM. Subcutaneous fat necrosis, pancreatitis, and arthropathy. Int J Dermatol 1983;22:575-6.
- 185. Schrier RW, Melmon KL, Fenter LF. Subcutaneous nodular fat necrosis in pancreatitis. Arch Intern Med 1965;116:832-6.
- 186. Trapp RG, Breven RI, Crampton AR, Davis JH, Derman RE, Larson RH, et al. Pancreatic duct arteriovenous fistula and the metastatic fat necrosis syndrome. Dig Dis Sci 1979;24:403-8.
- 187. Cannon JR, Pitha JV, Everett MA. Subcutaneous fat necrosis in pancreatitis. J Cutan Pathol 1979;6:501-6.
- 188. Ball NJ, Adams SPA, Marx LH, Enta T. Possible origin of pancreatic fat necrosis as a septal panniculitis. J Am Acad Dermatol 1996:34:362-4.
- 189. Rubinstein HM, Jaffer AM, Kudrna JC, Lertratanakul Y, Chandrasekhar AJ, Slater D, et al. Alpha1-antitrypsin deficiency with severe panniculitis: report of two cases. Ann Intern Med 1977;86:742-4.
- 190. Eriksson S, Carlson J, Velez R. Risk of cirrhosis and primary liver cancer in alpha-1-antitrypsin deficiency. N Engl J Med
- 191. Sveger T. Alpha-1-antitrypsin deficiency in early chilhood. Pediatrics 1978;62:22-5.
- 192. Morse JO. Alpha-1-antitrypsin deficiency. N Engl J Med 1978; 299:1045-8;1099-105.
- 193. Breit SM, Clark P, Robinson JP, Luckurst E, Dawkins RL, Penny R. Familial occurrence of alpha-1-antitrypsin deficiency and Weber-Christian disease. Arch Dermatol 1983;119:198-202.
- 194. Aurora PK, Miller HC, Aronson LD. Alpha-1-antitrypsin is an efector of immunologic stasis. Nature 1978;274:589-90.
- 195. Vischer TL. Protease inhibitors reduce mitogen induced lymphocyte stimulation. Immunology 1979;36:811-3.
- 196. Fulton RJ, Hart DA. Detection and partial characterization of lymphoid cell surface proteases. Cell Immunol 1980;55:394-
- 197. Warter J, Storck D, Grosshans E, Metais P, Kuntz JL, Klumpp T. Syndrome de Weber-Christian associé à un déficit en alpha-1antitrypsine: enquéte familiale. Ann Med Interne (Paris) 1972:123:877-82.
- 198. Grosshans E, Warter J, Storck D. A propos d'une panniculite liquéfante: les manifestations cutánees des deficits en alpha-1-antitripsine. Bull Soc Fr Dermatol Syphilgr 1973;80:244-7.
- 199. Guilmot JL, Lamisse F, Choutet P. Maladie de Weber-Christian associée à un déficit en alpha-1-antitrypsine. Nouv Presse Med 1980;9:886.
- 200. Olmos L, Superby A, Luerio M. Deficiencia de alfa-antitripsina en la paniculitis de Weber-Christian. Actas Dermosifiliogr 1981;72:371-6.

- 201. Clark P, Breit SN, Dawkins RL, Penny R. Genetic study of a family with two members with Weber-Christian disease (panniculitis) and alpha 1 antitrypsin deficiency. Am J Med Genet
- 202. Balk E, Bronsveld V, Van der Deyl JA, Kwee WS, Thiss LG. Alpha 1-antitrypsin deficiency with vascular leakage syndrome and panniculitis. Neth J Med 1982;25:138-41.
- 203. Pottage JC Jr, Trenholme GM, Aronson IK, Harris AA. Panniculitis associated with histoplasmosis and alpha-1-antitrypsin deficiency. Am J Med 1983;75:150-3.
- 204. Breit SN, Clark P, Robinson JP, Luckmurst E, Dawkins RL, Penny R. Familial occurrence of alpha-1-antitrypsin deficiency and Weber-Christian disease. Arch Dermatol 1983;119:198-202.
- 205. Bleumink E, Klokke HA. Protease-inhibitor deficiencies in a patient with Weber-Christian panniculitis. Arch Dermatol 1984;120:936-40.
- 206. Bleumink E, Klokke AH. Traumatic swellings in Weber-Christian disease, due to multiple protease inhibitor deficiencies. Br J Dermatol 1984;108:110-1.
- 207. Bleumink E, Klokke AH. Relationship between Weber-Christian panniculitis and the ZZ phenotype of alpha-1-antitrypsin. Arch Dermatol Res 1985;277:328-9.
- 208. Lonchampt F, Blanc D, Terrase F, Humbert P, Kienzler JL, Agache P. Maladie de Weber-Christian associée à un déficit familial en alpha-1-antitrypsine. Ann Dermatol Venereol 1985;112:35-9.
- 209. Viraben R, Massip P, Dicostanzo B, Mathieu C. Necrotic panniculitis with alpha-1 antitrypsin deficiency. J Am Acad Dermatol 1986;14:684-7.
- 210. Smith KC, Pittelkow MR, Su WPD. Panniculitis associated with severe alpha-1-antitrypsin deficiency: treatment and review of the literature. Arch Dermatol 1987;123:1655-61.
- 211. Su WPD, Smith KC, Pittelkow MR, Winkelmann RK. Alpha-1antitrypsin deficiency panniculitis: a histopathologic and immunopathologic study of four cases. Am J Dermatopathol 1987:9:483-90.
- 212. Hendrick SJ, Silverman AK, Solomon AR, Headington JT. Alpha-1-antitrypsin deficiency associated with panniculitis. J Am Acad Dermatol 1988;18:684-92.
- 213. Pittelkow MR, Smith KC, Su WPD. Alpha-1-antitrysin deficiency and panniculitis: perspectives on disease relationship and replacement therapy. Am J Med 1988;84(Suppl 6A):80-6.
- 214. Smith KC, Su WPD, Pittelkow MR, Winkelmann RK. Clinical and pathologic correlations in 96 patients with panniculitis, including 15 patients with deficient levels of alpha-1-antitrypsin. J Am Acad Dermatol 1989;21:1192-6.
- 215. Irvine C, Neild V, Stephens C, Black M. Alpha-1-antitrypsin deficiency panniculitis. J R Soc Med 1990;83:743-4.
- 216. Humbert P, Faivre B, Gibey R, Agache P. Use of anti-collagenase properties of doxycycline in treatment of alpha-1-antitrypsin deficiency panniculitis. Acta Derm Venereol (Stockh) 1991; 71:189-94.
- 217. Edmonds BK, Hodge JA, Rietschel RL. Alpha-1-antitrypsin deficiency-associated panniculitis: case report and review of the literature. Pediatr Dermatol 1991;8:296-9.
- 218. Pinto AR, Maciel LS, Carneiro F, Resende C, Chaves FC, Freitas AF. Systemic nodular panniculitis in alpha 1-antitrypsin deficiency (piSS phenotype). Clin Exp Dermatol 1993;18:154-5.
- 219. Geller JD, Su WPD. A subtle clue to the histopathologic diagnosis of early alpha-1-antitrypsin deficiency panniculitis. J Am Acad Dermatol 1994;31:241-5.
- 220. Gaillard MC, Bothwell J, Dreyer L. A case of systemic nodular panniculitis associated with M1 (val213) Z phenotype of alpha 1-protease inhibitor. Int J Dermatol 1997;36:278-80.
- 221. Linares Barrios M, Conejo Mir JS, Artola Igarza JL, Navarrete M. Panniculitis due to alpha-1-antitrypsin deficiency induced by cryosurgery. Br J Dermatol 1998;138:552-3.

- 222. Hwang ST, Williams ML, McCalmont TH, Frieden IJ. Sweet's syndrome leading to acquired cutis laxa (Marshall's syndrome) in an infant with  $\alpha_1$ -antitripsin deficiency. Arch Dermatol 1995:131:1175-7.
- 223. Wozel G. Rezidivierende nodulare Pannikulitis bei alpha 1-Antitrypsinmangel: Erfolgreiche Dapson-Therapie. Hautarzt 1994;45:580-1.
- 224. Schadendorf D, Haas N, Nurnberger F, Czarnetzki BM. Recidivierende nodulaire Pannikulitis bei alpha-1-Antitrypsinmangel: Erfolgreiche Dapson-Therapia. Hautarzt 1993;44: 653-7.
- 225. O'Riordan K, Blei A, Rao MS, Abecassis M. Alpha 1-antitrypsin deficiency-associated panniculitis: resolution with intravenous alpha 1-antitrypsin administration and liver transplantation. Transplantation 1997;63:480-2.
- 226. Furey NL, Golden RS, Potts SR. Treatment of alpha-1-antitrypsin deficiency, massive edema, and panniculitis with alpha-1 protease inhibitor. Ann Intern Med 1996;125:699.
- 227. Cherfas J. Sheep to produce  $\alpha_1$ -antitrypsin. Br Med J 1992;304:523.
- 228. Okuyama T, Huber RM, Bowling W, Pearline R, Kennedy SC, Flye MW, Ponder KP. Liver-directed gene therapy: a retroviral vector with a complete LTR and the ApoE enhancer alpha-1-antitrypsin promoter dramatically increases expression of human alpha-1-antitrypsin in vivo. Hum Gene Ther 1996;7:637-45.
- 229. Patterson JW, Brown PC, Broecker AH. Infection-induced panniculitis. J Cutan Pathol 1989;16:183-93.
- 230. Smith RA, Ross JS, Branfoot C. Panniculitis with Pseudomonas septicaemia in AIDS. J Eur Acad Dermatol Venereol 1995;4: 166-9.
- 231. Larson K, Glanz S, Bergfeld WF. Neutrophilic panniculitis caused by Mycobacterium marinum. J Cutan Pathol 1989;16:315.
- 232. Sanderson TL, Moskowitz L, Henseley GT, Clearly TJ, Penneys NS. Disseminated Mycobacterium avium-intracellulare infection appearing as a panniculitis. Arch Pathol Lab Med 1982; 106:112-4.
- 233. Street ML, Umbert-Millet IJ, Roberts GD, Su WPD. Nontuberculous mycobacterial infections of the skin: report of fourteen cases and review of the literature. J Am Acad Dermatol 1991:24:208-15.
- 234. Escalonilla P, Esteban J, Soriano ML, Fariña MC, Pique E, Grilli R, et al. Cutaneous manifestations of infection by nontuberculous mycobacteria. Clin Exp Dermatol 1998;23:214-21.
- 235. Langenberg A, Egbert B. Neutrophilic tuberculous panniculitis in a patient with polymyositis. J Cutan Pathol 1993;20:177-9.
- 236. Ginter G, Rieger E, Soyer P, Hoedl S. Granulomatous panniculitis caused by Candida albicans: a case presenting with multiple leg ulcers. J Am Acad Dermatol 1993;28:315-7.
- 237. Abildgaard WH Jr, Hargrove RH, Kalivas J. Histoplasma panniculitis. Arch Dermatol 1985;121:914-6.
- 238. Silverman AK, Gilbert SC, Watkins D, Cooper B, Menter A. Panniculitis in an immunocompromised patient. J Am Acad Dermatol 1991;24:912-4.
- 239. Murakawa GJ, Harvell JD, Lubitz P, Schnoll S, Lee S, Berger T. Cutaneous aspergillosis and acquired immunodeficiency syndrome. Arch Dermatol 2000;136:365-9.
- 240. Kutzner H, Argenyi ZB, Requena L, Rütten A, Hügel H. A new application of BCG antibody for rapid screening of various tissue microorganisms. J Am Acad Dermatol 1998;38:56-60.
- 241. Kossard S, Ecker RI, Dicken CH. Povidone panniculitis. Polyvinylpyrrolidone panniculitis. Arch Dermatol 1980;116:
- 242. Forstrom L, Winkelmann RK. Factitial panniculitis. Arch Dermatol 1974;110:747-50.
- 243. Parks DL, Perry HO, Muller SA. Cutaneous complications of pentazocine injections. Arch Dermatol 1971;104:231-5.

- 244. Palestine RF, Millns JL, Spigel GT, Schroeter AL. Skin manifestations of pentazocine abuse. J Am Acad Dermatol 1980;2:47-55.
- 245. Janin-Mercier A, Mosser C, Souteyrand P, Bourges M. Subcutaneous sclerosis with fasciitis and eosinophilia after phytonadione injections. Arch Dermatol 1985;121:1421-3.
- 246. Klein JA, Cole G, Barr RJ, Bartlow G, Fulwider C. Paraffinomas of the scalp. Arch Dermatol 1985;121:382-5.
- 247. Oertel YC, Johnson FB. Sclerosing lipogranuloma of male genitalia. Arch Pathol Lab Med 1977;101:321-6.
- 248. Claudy A, Garcier F, Schmitt D. Sclerosing lipogranuloma of the male genitalia: ultrastructural study. Br J Dermatol 1981;105: 451-5
- 249. Soyer HP, Petritsch P, Glavanovitz P, Kerl H. Sklerosierendes Lipogranulom (Paraffingranulom) des penis unter dem klinischen Bild eines Karzinoms. Hautarzt 1988;39:174-6.
- 250. Feldmann R, Harms M, Chavaz P, Salomon D, Saurat JH. Orbital and palpebral paraffinoma. J Am Acad Dermatol 1992;26: 833-5
- 251. Hirst AE, Heustis DG, Rogers-Neufeld B, Johnson FB. Sclerosing lipogranuloma of the scalp: a report of two cases. Am J Clin Pathol 1984;82:228-31.
- 252. Delage C, Shane JJ, Johnson FB. Mammary silicone granuloma. Arch Dermatol 1973;108:104-7.
- 253. Ackerman AB, Jacobson M, Vitale P. Angulated translucent material or angulated spaces within multinucleated histiocytes are a clue to the injection of silicone. In: Ackerman AB, editor. Clues to diagnosis in dermatopathology I. Chicago: ASCP; 1991. p. 394-6.
- 254. Rae V, Pardo RJ, Blackwelder PL, Falanga V. Leg ulcers following subcutaneous injection of a liquid silicone preparation. Arch Dermatol 1989;125:670-3.
- 255. Rudolph CM, Soyer HP, Schuller-Petrovic S, Kerl H. Foreign body granulomas due to injectable aesthetic microimplants. Am J Surg Pathol 1999;23:113-7.
- 256. Parent DJ, Krafft T, Christophe J, Askenasi R, Goldschmidt D, Heenen M, Linkowski P. Cutaneous Münchausen syndrome with presentation simulating pyoderma gangrenosum. J Am Acad Dermatol 1994;31:1072-4.
- 257. Vainsencher D, Winkelmann RK. Subcutaneous sarcoidosis. Arch Dermatol 1984;120:1028-31.
- 258. Higgins EM, Salisbury JR, Du Vivier AWP. Subcutaneous sarcoidosis. Clin Exp Dermatol 1993;18:65-6.
- 259. Curco N, Pagerols X, Vives P. Subcutaneous sarcoidosis with dactylitis. Clin Exp Dermatol 1995;20:434-5.
- 260. Ruiz de Erenchum F, Vazquez Doval FJ, Idoate M, Leache A, Quintanilla E. Subcutaneous nodules as the first clinical manifestation of sarcoidosis. Clin Exp Dermatol 1992;17:192-4.
- 261. Kroll JJ, Shapiro L, Koplon BS, Feldman F. Subcutaneous sarcoidosis with calcification. Arch Dermatol 1972;106:894-5.
- 262. Kuramoto Y, Shindo Y, Tagami H. Subcutaneous sarcoidosis with extensive caseation necrosis. J Cutan Pathol 1988;15:188-
- 263. Gollentz B, Ballarini P, Rossier S, Chaque D. Hematome et cysteatonecrose mammaire: a propos de 55 observations. J Radiol 1990;71:33-43.
- 264. Bassett LW, Gold RH, Coive HC. Mammographic spectrum of traumatic fat necrosis: the fallibility of "pathognomonic" signs of carcinoma. Am J Roentgenol 1978;130:119-22.
- 265. Winkelmann RK, Barker SM. Factitial traumatic panniculitis. J Am Acad Dermatol 1985;13:988-94.
- 266. Buswell WA. Traumatic fat necrosis of the face in children. Br J Plast Surg 1979;32:127-8.
- 267. Lee JS, Ahn SK, Lee SH. Factitial panniculitis induced by cupping and acupunture. Cutis 1995;55:217-8.
- 268. Nagore E, Sanchez Motilla JM, Rodriguez Serna, Vilata JJ, Aliaga A. Lipoatrophia semicircularis: a traumatic panniculitis-

- report of seven cases and review of the literature. J Am Acad Dermatol 1998;39:879-81.
- 269. Przyjemski CJ, Schuster SR. Nodular-cystic fat necrosis. J Pediatr 1977;91:605-7.
- 270. Sahl WJ Jr. Mobile encapsulated lipomas. Arch Dermatol 1978:114:1684-6.
- 271. Kikuchi I, Okazaki M, Narahara S. The so-called mobile encapsulated lipoma. J Dermatol 1984;11:410-2.
- 272. Kikuchi I. Encapsulated necrosis of the legs showing a changing number of nodules: a special type of encapsulated adiponecrosis? J Dermatol 1984;11:413-6.
- 273. Hurt MA, Santa Cruz DJ. Nodular-cystic fat necrosis: a reevaluation of the so-called mobile encapsulated lipoma. J Am Acad Dermatol 1989;21:493-8.
- 274. Kiryu H, Rikihisa W, Furue M. Encapsulated fat necrosis: a clinicopathological study of 8 cases and a literature review. J Cutan Pathol 2000;27:19-23.
- 275. Zelickson BD, Winkelmann RK. Lipophagic panniculitis in reexcision specimens. Acta Derm Venereol (Stockh) 1991;71:59-
- 276. Pujol RM, Wang CY, Gibson LE, Su WPD. Lipomembranous changes in nodular cystic fat necrosis. J Cutan Pathol 1995;22:551-5.
- 277. Peters MS, Winkelmann RK. Localized lipoatrophy (atrophic connective tissue disease panniculitis). Arch Dermatol 1980;116:1363-8.
- 278. Harwood CA, Bull RH, Evans J, Mortimer PS. Lymphatic and venous function in lipoedema. Br J Dermatol 1996;134:1-6.
- 279. Rongioletti F, Rebora A. Annular and semicircular lipoatrophies. J Am Acad Dermatol 1989;20:433-6.
- 280. Imamura S, Yamada M, Yamamoto K. Lipodystrophia centrifugalis abdominalis infantilis. J Am Acad Dermatol 1984;11: 203-9.
- 281. Karkavitsas C, Miller JA, Kirby JD. Semicircular lipoatrophy. Br J Dermatol 1981:105:591-3.
- 282. Morgan AM. Localized reactions to injected therapeutic materials. Part 1. Medical agents. J Cutan Pathol 1995;22:193-214.
- 283. Morgan AM. Localized reactions to injected therapeutic materials. Part 2. Surgical agents. J Cutan Pathol 1995;22:289-303.
- 284. Peters MS, Winkelmann RK. The histopathology of localized lipoatrophy. Br J Dermatol 1986;114:27-36.
- 285. Handfield-Jones SE, Stephens CJN, Mayou BJ, Black MM. The clinical spectrum of lipoatrophic panniculitis encompasses connective tissue panniculitis. Br J Dermatol 1993;129:619-24.
- 286. Umbert IJ, Winkelmann RK. Adult lipophagic atrophic panniculitis. Br J Dermatol 1991;124:291-5.
- 287. Billings JK, Milgraum SS, Gupta AK, Headington JT, Rasmussen JE. Lipoatrophic panniculitis: a possible autoimmune inflammatory disease of fat. Arch Dermatol 1987;123:1662-6.
- 288. Dahl PR, Zalla MJ, Winkelmann RK. Localized involutional lipoatrophy: a clinicopathologic study of 16 patients. J Am Acad Dermatol 1996;35:523-8.
- 289. Fisherman EW, Feinberg AR, Feinberg SM. Local subcutaneous atrophy. JAMA 1962;179:971-2.
- 290. Goldman L. Histological effects of hydrocortisone in the skin of man. Ann N Y Acad Sci 1955;61:520-33.
- 291. Schetman D, Hambrick GW Jr, Wilson CE. Cutaneous changes following local injection of triancinolone. Arch Dermatol 1963;88:820-8.
- 292. Reeves WG, Allen BR, Tattersall RB. Insulin-induced lipoatrophy: evidence for an immune pathogenesis. Br Med J 1980;
- 293. Wright AD, Walsh CH, Fitzgerald MG, Malins JM. Very pure porcine insulin in clinical practice. Br Med J 1979;1:25-7.
- 294. Kakourou T, Dacou-Voutetakis C, Kavadias G, Bakoula C, Aroni K. Limited joint mobility and lipodystrophy in children and

- adolescents with insulin-dependent diabetes mellitus. Pediatr Dermatol 1994:11:310-4.
- 295. McNally PG, Jowett NI, Kurinczuk JJ, Peck RW, Hearnshaw JR. Lipohypertrophy and lipoatrophy complicating treatment with highly purified bovine and porcine insulins. Postgrad Med J 1988:64:850-3.
- 296. Samadaei A, Hashimoto K, Tanay A. Insulin lipodystrophy, lipohypertrophic type. J Am Acad Dermatol 1987;17:506-7.
- 297. Malins J. Clinical diabetes mellitus. London: Eyre & Spottiswoode; 1968. p. 408.
- 298. Underwood LE, Voina SJ, Van Wyk JJ. Restoration of growth by human growth hormone (Roos) in hypopituitary dwarfs immunized by other human growth hormone preparations: clinical and immunological studies. J Clin Endocrinol Metab 1974;38:288-97.
- 299. Roth DE, Schikler KN, Callen JP. Annular atrophic connective tissue panniculitis of the ankles. J Am Acad Dermatol 1989:21:1152-6.
- 300. Jablonska S, Szczepanski A, Gorkiewicz A. Lipo-atrophy of the ankles and its relation to other lipo-atrophies. Acta Derm Venereol (Stockh) 1987;55:135-40.
- 301. Nelson HM. Atrophic annular panniculitis of the ankles. Clin Exp Dermatol 1988;13:111-3.
- 302. Hodak E, David M, Sandbank M. Semicircular lipoatrophy: a pressure-induced lipoatrophy? Clin Exp Dermatol 1990;15:
- 303. Caputo R. Lipodystrophia centrifugalis sacralis infantilis. Acta Derm Venereol (Stockh) 1989;69:442-3.
- 304. Hiraiwa A, Takai K, Fukui Y, Adachi A, Fujii H. Nonregressing lipodystrophia centrifugalis abdominalis with angioblastoma (Nakagawa). Arch Dermatol 1990;126:206-9.
- 305. Zachary CB, Wells RS. Centrifugal lipodystrophy. Br J Dermatol 1984;110:107-10.
- 306. Giam YC, Rajan VS, Hock OB. Lipodystrophia centrifugalis abdominalis. Br J Dermatol 1982;106:461-4.
- 307. Furukawa F. Lipodystrophia centrifugalis abdominalis infantilis: a possible sequel to Kawasaki disease. Int J Dermatol 1989;28:338-9.
- 308. Franks A, Verbov JL. Unilateral localized idiopathic lipoatrophy. Clin Exp Dermatol 1993;18:468-9.
- 309. Serup J, Weismann K, Kobayasi T, Ammitzboll T, Moller R. Local panatrophy with linear distribution: a clinical, ultrastructural and biochemical study. Acta Derm Venereol (Stockh) 1982;62: 101-5.
- 310. De Groot AC. Is lipoatrophia semicircularis induced by pressure? Br J Dermatol 1994;131:887-90.
- 311. Aronson IK, Zeitz HJ, Variokojis D. Panniculitis in childhood. Pediatr Dermatol 1988;5:216-30.
- 312. Winkelmann RK, McEvoy MT, Peters MS. Lipophagic panniculitis in chilhood. J Am Acad Dermatol 1989;21:971-8.
- 313. Hagari Y, Sasaoka R, Nishiura S, Ishihara M, Mihara M, Shimao S. Centrifugal lipodystrophy of the face mimicking progressive lipodystrophy. Br J Dermatol 1992;127:407-10.
- 314. Gürbüz O, Yücelten D, Ergun T, Khalilazer R. Partial lipodystrophy. Int J Dermatol 1995;34:36-7.
- 315. Mamalaki E, Katsantonis J, Papavasiliou S, Avgoustinaki P, Petrogiannaki I, Tzardis M, et al. A case of partial face sparing lipodystrophy combining features of generalized lipodystrophy. J Am Acad Dermatol 1995;32:130-3.
- 316. Eadie MJ, Sutherland JM, Tyrer JH. The clinical features of hemifacial atrophy. Med J Aust 1963;2:177-80.
- 317. Abele DC, Bedingfield RB, Chandler FW, Given KS. Progressive facial hemiatrophy (Parry-Romberg syndrome) and borreliosis. J Am Acad Dermatol 1990;22:531-3.
- 318. Makino K, Inone T, Shimao S. Lipodystrophia centrifugalis abdominalis infantilis. Hautarzt 1979;30:360-4.

- 319. Higuchi T, Yamakage A, Tamura T, Miyachi Y. Lipodystrophia centrifugalis abdominalis infantilis occurring in the neck. Dermatology 1994;188:142-4.
- 320. Simpson NB, Cunliffe WJ, Davison A. Partial lipodystrophy, glomerulonephritis, and hypocomplementaemia. Br J Dermatol 1979:101(Suppl 17):11.
- 321. Chartier S, Buzzanga JB, Paquin F. Partial lipodystrophy associated with a type 3 form of membranoproliferative glomerulonephritis. J Am Acad Dermatol 1987;16:201-5.
- 322. Font J, Herrero C, Bosch X, Cervera R, Ingelmo M, Mascaró JM. Systemic lupus erythematosus in a patient with partial lipodystrophy. J Am Acad Dermatol 1990;22:337-40.
- Hall SW, Gillespie JJ, Tenczynski TF. Generalized lipodystrophy, scleroderma, and Hodgkin's disease. Arch Intern Med 1978; 138:1303-4.
- 324. Kavanagh GM, Colaco CB, Kennedy CTC. Juvenile dermatomyositis associated with partial lipoatrophy. J Am Acad Dermatol 1993;28:348-51.
- 325. Torrelo A, España A, Boixeda P, Ledo A. Partial lypodystrophy and dermatomyositis. Arch Dermatol 1991;127:1846-7.
- 326. Ipp MM, Howard NJ, Tervo RC, Gelfand EW. Sicca syndrome and total lipodystrophy: a case in a 15-year-old female patient. Ann Intern Med 1976;85:443-6.
- Alarcón-Segovia D, Ramos-Niembro F. Association of partial lipodystrophy and Sjögren syndrome. Ann Intern Med 1976; 85:474-5.
- 328. McKean WI, Dixon SR, Gwynne JF, Irvine ROH. Case of lipodystrophy. Br Med J 1970;2:464.
- 329. Tsuji K, Kosaka K, Terao J. Localized lipodystrophy with panniculitis: light and electron microscopic studies. J Cutan Pathol 1989;16:359-64.
- 330. Oswalt GC, Montes LF, Cassady G. Subcutaneous fat necrosis of the newborn. J Cutan Pathol 1978;5:193-9.
- Friedman SJ, Winkelmann RK. Subcutaneous fat necrosis of the newborn: light, ultrastructural and histochemical microscopic studies. J Cutan Pathol 1989;16:99-105.
- 332. Chen TH, Shewmake SW, Hansen DD, Lacey HL. Subcutaneous fat necrosis of the newborn. Arch Dermatol 1981;117:36-7.
- 333. Katz DA, Huerter C, Bogard P, Braddock SW. Subcutaneous fat necrosis of the newborn. Arch Dermatol 1984;120:1517-8.
- 334. Mather MK, Sperling LC, Sau P. Subcutaneous fat necrosis of the newborn. Int J Dermatol 1997;36:450-2.
- 335. Thomsen RJ. Subcutaneous fat necrosis of the newborn and idiopathic hypercalcemia. Arch Dermatol 1980:116:1155-8.
- 336. Norwood-Galloway A, Lebwohl M, Phelps RG, Raucher H. Subcutaneous fat necrosis of the newborn with hypercalcemia. J Am Acad Dermatol 1987;16:435-9.
- 337. Finne PH, Sanderud J, Aknes L, Bratlid D, Aarskog D. Hypercalcemia with increased and unregulated 1,25-dihydroxyvitamin D production in a neonate with subcutaneous fat necrosis. J Pediatr 1988;112:792-4.
- Fernandez Lopez E, Garcia Dorado J, de Unamuno P, Heras I, Santos Borbujo J, Armijo M. Subcutaneous fat necrosis of the newborn and idiopathic hypercalcemia. Dermatologica 1990; 180:250-4.
- 339. Cook JS, Stone MS, Hansen JR. Hypercalcemia in association with subcutaneous fat necrosis of the newborn: studies of calcium-regulating hormones. Pediatrics 1992;90:93-6.
- 340. Kruse K, Irle U, Uhlig R. Elevated 1,25-dihydroxyvitamin D serum concentrations in infants with subcutaneous fat necrosis. J Pediatr 1993;122:460-3.
- 341. Liu FT, Dobry MM, Shames BS, Goltz RW. Subcutaneous nodules and hypercalcemia in an infant: subcutaneous fat necrosis of the newborn. Arch Dermatol 1993;129:898-901.
- 342. Hicks MJ, Levy ML, Alexander J, Flaitz CM. Subcutaneous fat

- necrosis of the newborn and hypercalcemia: case report and review of the literature. Pediatr Dermatol 1993;10:271-6.
- 343. Lewis HM, Ferryman S, Gatrad AR, Moss C. Subcutaneous fat necrosis of the newborn associated with hypercalcaemia. J R Soc Med 1994;87:482-3.
- 344. Sharata H, Postellon DC, Hashimoto K. Subcutaneous fat necrosis, hypercalcemia, and prostaglandin E. Pediatr Dermatol 1995;12:43-7.
- 345. Caple JI, Reyes S. Subcutaneous fat necrosis of the newborn: a case presentation. J Perinatol 1996,16:140-1.
- 346. Silverman AK, Michels EH, Rasmussen JE. Subcutaneous fat necrosis in an infant occurring after hypothermic cardiac surgery. J Am Acad Dermatol 1986;15:331-6.
- Glover MT, Caterall MD, Atherton DJ. Subcutaneous fat necrosis in two infants after hypothermic cardiac surgery. Pediatr Dermatol 1991;8:210-2.
- 348. Chuang SD, Chiu HC, Chang CC. Subcutaneous fat necrosis of the newborn complicating hypothermic cardiac surgery. Br J Dermatol 1995;132:805-10.
- 349. Taieb A, Douard D, Malevilla J. Subcutaneous fat necrosis and brown fat deficiency. J Am Acad Dermatol 1987;16:624-5.
- 350. Vonk J, Janssens PM, Demacker PN, Folkers E. Subcutaneous fat necrosis in a neonate, in association with aberrant lipid and lipoprotein values. J Pediatr 1993;123:462-4.
- Carraccio C, Papadimitriou J, Feinberg P. Subcutaneous fat necrosis of the newborn: link to maternal use of cocaine during pregnancy. Clin Pediatr (Phila) 1994;33:317-8.
- 352. Rosbotham JL, Johnson A, Haque KN, Holden CA. Painful subcutaneous fat necrosis of the newborn associated with intrapartum use of calcium channel blocker. Clin Exp Dermatol 1998:23:19-21.
- 353. Wolach B, Raas-Rothschild A, Vogel R, Choc L, Metzker A. Subcutaneous fat necrosis with thrombocytopenia in a newborn infant. Dermatologica 1990;181:54-5.
- 354. Hernández Martín A, de Unamuno P, Fernández López E. Congenital ulcerated subcutaneous fat necrosis of the newborn. Dermatology 1998;197:261-3.
- 355. Dawson TA, Slattery C. Subcutaneous fat necrosis of the newborn and acute pancreatitis. Br J Dermatol 1979;101:359.
- 356. Jardine D, Atherton DJ, Trompeter RS. Sclerema neonatorum and subcutaneous fat necrosis of the newborn in the same patient. Eur J Pediatr 1990;150:125-6.
- 357. Tsuji T. Subcutaneous fat necrosis of the newborn: light and electron microscopic studies. Br J Dermatol 1976;95:407-16.
- 358. Pasyk K. Studies on subcutaneous fat necrosis of the newborn. Virchows Arch A Pathol Anat 1978;379:243-59.
- Balazs M. Subcutaneous fat necrosis of the newborn with emphasis on ultrastructural studies. Int J Dermatol 1987;26: 227-30.
- Moreno Gimenez JC, Hernandez Aguado I, Arguisjuela MT, Camacho Martinez F. Subcutaneous fat necrosis of the newborn. J Cutan Pathol 1983;10:277-80.
- Rice AM, Rivkees SA. Etidronate therapy for hypercalcemia in subcutaneous fat necrosis of the newborn. J Pediatr 1999;134: 349-51.
- 362. Smith RT, Good RA. Sequelae of prednisone treatment of acute rheumatic fever. Clin Res Proc 1956;4:156-7.
- Taranta A, Mark H, Haas RC, Cooper NS. Nodular panniculitis after massive prednisone therapy. Am J Med 1958;25:52-61.
- 364. Vince DJ. Nodular panniculitis after massive prednisone therapy. Can Med Assoc J 1958;79:840-1.
- 365. Spagnuolo M, Taranta A. Post-steroid panniculitis. Ann Intern Med 1961;54:1181-90.
- 366. Roenigk HH Jr, Haserick JR, Arundell FD. Poststeroid panniculitis. Arch Dermatol 1964;90:387-91.

- 367. Jaffe N, Hann HWL, Vawter GF. Post-steroid panniculitis in acute leukemia. N Engl J Med 1971;284:366-7.
- 368 Saxena AK, Nigam PK. Panniculitis following steroid therapy. Cutis 1988:42:341-2.
- 369. Silverman RA, Newman AJ, LeVine MJ, Kaplan B. Poststeroid panniculitis. Pediatr Dermatol 1988;5:92-3.
- 370. Reichel M, Díaz Cascajo C. Bilateral jawline nodules in a child with a brain-stem glioma: poststeroid panniculitis. Arch Dermatol 1995;131:1448-9, 1451-2.
- 371. Niemi KM. Panniculitis of the legs with urate crystal deposition. Arch Dermatol 1977;113:655-6.
- 372. LeBoit PH, Schneider S. Gout presenting as lobular panniculitis. Am J Dermatopathol 1987;9:334-8.
- 373. Harada M, Shimada M, Fukuyama M, Kaneko T, Kitazume K, Weiss SW. Crystal-storing histiocytosis associated with lymphoplasmacytic lymphoma mimicking Weber-Christian disease: immunohistochemical, ultrastructural and generearrangement studies. Hum Pathol 1996;27:84-7.
- 374. Craig AJ, Cualing H, Thomas G, Lamerson C, Smith R. Cytophagic histiocytic panniculitis—a syndrome associated with benign and malignant panniculitis: case comparison and review of the literature. J Am Acad Dermatol 1998;39:721-36.
- 375. Winkelmann RK, Bowie EJ. Hemorrhagic diathesis associated with benign histiocytic, cytophagic panniculitis and systemic histiocytosis. Arch Intern Med 1980;140:1460-3.
- 376. Alegre V, Winkelmann RK. Histiocytic cytophagic panniculitis. J Am Acad Dermatol 1989;20:177-85.
- 377. Winkelmann RK. Cytophagic panniculitis. G Ital Dermatol Venereol 1980;115:125-7.
- 378. Winkelmann RK. Pannikulitis mit Zellphagozytose: Eigenstandige Form einer histiozytaren Pannikulitis mit Fieber, Panzytopenie, Polyserositis, und letaler hamorrhagischer Diathese. Hautarzt 1980;31:588-94.
- 379. Crotty CP, Winkelmann RK. Cytophagic histiocytic panniculitis with fever, cytopenia, liver failure, and terminal hemorrhagic diathesis. J Am Acad Dermatol 1981;4:181-94.
- 380. Csato M, Szekeres L, Frecska I, Hegyi E. Cytophagic histiocytic panniculitis. Hautarzt 1981;32:370-1.
- 381. Willis SM, Opal SM, Fitzpatrick JE. Cytophagic histiocytic panniculitis. Arch Dermatol 1985;121:910-3.
- 382. Valentini F. Weber-Christian disease with systemic manifestations. Minerva Med 1985;76:865-72.
- 383. Barron DR, Davis BR, Pomefranz JR, Hines JD, Park C-H. Cytophagic histiocytic panniculitis: a variant of malignant histiocytosis. Cancer 1985;55:2538-42.
- 384. Aronson IK, West DP, Variakojis D, Malkinson FD, Wilson HD, Zeitz HJ. Fatal panniculitis. J Am Acad Dermatol 1985;12:535-
- 385. Aronson IK, West DP, Variakojis D, Ronan SG, Iossifides I, Zeitz HJ. Panniculitis associated with cutaneous T cell lymphoma and cytophagic histiocytosis. Br J Dermatol 1985;112:87-96.
- 386. Usuki K, Kitamura K, Urabe A, Takaku F. Successful treatment of Weber Christian disease by cyclosporin A. Am J Med 1988; 85:276-8.
- 387. Alegre VA, Fortea JM, Camps MD, Aliaga A. Cytophagic histiocytic panniculitis. J Am Acad Dermatol 1989;20:875-8.
- 388. Oyama Y, Amano T, Hirakawa S, Hironaka K, Suzuki S, Ota Z. Haemophagocytic syndrome treated with cyclosporin A: a T cell disorder? Br J Haematol 1989;73:276-8.
- 389. White JR, Winkelmann RK. Cytophagic histiocytic panniculitis is not always fatal. J Cutan Pathol 1989;16:137-44.
- 390. Hilton DA, O'Malley BP, Durrant STS. Histiocytic cytophagic panniculitis. Post Grad Med J 1990;66:958-61.
- 391. Yanagawa T, Yokomata A, Noya K, Kasuga Y, Takei I, Maruyama H, et al. Cytophagic histiocytic panniculitis evolving into total lipodystrophy. South Med J 1990;83:1323-6.

- 392. Kuhn A, Treis-Muller I. Response to "histiocytic cytophagic panniculitis." J Am Acad Dermatol 1990;22:141-2.
- 393. Garcia Consuegra J, Barrio MI, Fonseca E, Rodriguez JI, Contreras F. Histiocytic cytophagic panniculitis: report of a case in a 12-year-old girl. Eur J Pediatr 1991;150:468-9.
- 394. Cheah PL, Looli LM, Tan PE, Bosco J, Kuperan P. Cytophagic histiocytic panniculitis: a diagnostic dilemma. Hematol Oncol 1992;10:331-7.
- 395. Royle G, Blacklock H. Treatment of cytophagic panniculitis with cyclosporin A. Am J Med 1992;92:704-5.
- 396. Petterson T, Kariniemi AL, Tervonen S, Franssila K. Cytophagic histiocytic panniculitis: a report of four cases. Br J Dermatol 1992;127:635-40.
- 397. Schuval SJ, Frances A, Valderrama E, Vonagura VR, Howite NT. Panniculitis and fever in children. J Pediatr 1993;122:372-8.
- 398. Matsue K, Itoh M, Tsukuda K, Miyazaki K, Kokubo T. Successful treatment of cytophagic histiocytic panniculitis with modified CHOP-E. Am J Clin Oncol 1994;17:470-4.
- 399. Galende J, Vázquez ML, Almeida J, Peña Penabad C, Fernández Lopez E, Caballero MD, et al. Histiocytic cytophagic panniculitis: a rare complication of allogenic bone marrow transplantation. Bone Marrow Transplant 1994;14:637-9.
- 400. Perniciaro C, Winkelmann RK, Ehrhardt D. Fatal systemic cytophagic histiocytic panniculitis: a histopathologic and immunohistochemical study of multiple organ sites. J Am Acad Dermatol 1994;31:901-5.
- 401. Inatomi J, Watanabe K, Igarashi T, Hayakawa H. Weber-Christian disease with benign cytophagic histiocytes in the lesion. Acta Paediatr Japan 1995;37:105-7.
- 402. Ostrov BE, Athreya BH, Eichenfield AH, Goldsmith DP. Successful treatment of severe cytophagic histiocytic panniculitis with cyclosporine A. Semin Arthritis Rheumatol 1996;25:404-13.
- 403. Kuno M, Mimori A, Fujii T, Takeda A, Masuyama J, Yoshio T, et al. Histiocytic cytophagic panniculitis which developed during interferon-therapy. Intern Med 1996;35:115-8.
- 404. March LM, Webb J, Eckstein RP. Cytophagic panniculitis. Aust N Z Med 1996;16:397-401.
- 405. Suster S, Cartagena N, Cabello-Inchausti B, Robinson MJ. Histiocytic lymphophagocytic panniculitis: an unusual extranodal presentation of sinus histiocytosis with massive lymphadenopathy (Rosai-Dorfman disease). Arch Dermatol 1988;
- 406. Wick MR, Sanchez NP, Crotty CP, Winkelmann RK. Cutaneous malignant histiocytosis: a clinical and histologic study of eight cases, with an immunohistochemical analysis. J Am Acad Dermatol 1983:8:50-62.
- 407. Ashworth J, Coady AT, Guy R, Breathnach SM. Brawny cutaneous induration and granulomatous panniculitis in large cell non-Hodgkin's (T suppressor/cytotoxic cell) lymphoma. Br J Dermatol 1989;120:563-9.
- 408. Tanaka K, Hagari Y, Sano Y, Shimano S, Nanba K. A case of T-cell lymphoma associated with panniculitis, progressive pancytopenia and hyperbilirubinemia. Br J Dermatol 1990;123:649-52.
- 409. Burg G, Dummer R, Wilhelm M, Nestle F, Ott MM, Feller A, et al. A subcutaneous  $\delta$ -positive T-cell lymphoma that produces interferon gamma. N Engl J Med 1991;325:1078-81.
- 410. Smith KJ, Skelton HG, Giblin WL, James WD. Cutaneous lesions of hemophagocytic syndrome in a patient with T-cell lymphoma and active Epstein-Barr virus infection. J Am Acad Dermatol 1991;25:919-24.
- 411. Gonzalez CL, Medeiros LJ, Braziel RM, Jaffe ES.T cell lymphoma involving subcutaneous tissue: a clinicopathologic entity commonly associated with hemophagocytic syndrome. Am J Surg Pathol 1991;15:17-27.

- 412. Prescott RJ, Banerjee SS, Cross PA. Subcutaneous T-cell lymphoma with florid granulomatous panniculitis. Histopathology 1992;20:535-7.
- 413. Hytiroglou P, Phelps RG, Wattenberg DJ, Strauchen JA. Histiocytic cytophagic panniculitis: molecular evidence to a clonal T-cell disorder. J Am Acad Dermatol 1992;27:333-6.
- 414. Dyer MJ, Nacheva E, Fischer P, Heward JM, Labastide W, Karpas A. A new human T-cell lymphoma cell line (karpas 384) of the T-cell receptor gamma/delta lineage with translocation t(7:14)(p13,q11.2). Leukemia 1993;7:1047-53.
- 415. Perniciaro C, Zalla MJ, White JW, Menke DM. Subcutaneous T cell lymphoma. Arch Dermatol 1993;129:1171-6.
- 416. Kaplan MA, Jacobson JO, Ferry JA, Harris NL. T-cell lymphoma of the vulva in a renal allograft recipient with associated hemophagocytosis. Am J Surg Pathol 1993;17:842-9.
- 417. Avinoach I, Havlevy S, Argov S, Saks M. γ/δ T-cell lymphoma involving the subcutaneous tissue and associated with hemophagocytic syndrome. Am J Dermatopathol 1994;16:426-33.
- 418. Mehregan DA, Su WPD, Kurtin PJ. Subcutaneous T cell lymphoma: a clinical, histopathologic and immunohistochemical study of six cases. J Cutan Pathol 1994;21:110-7.
- 419. Kumar S, Krenacs L, Medeiros J, Elenitoba-Johnson KS, Greiner TC, Sorbara L, et al. Subcutaneous panniculitic T-cell lymphoma is a tumor of cytotoxic T lymphocytes. Hum Pathol 1998;29:397-403.
- 420. Salhany KE, Macon WR, Choi JK, Elenitsas R, Lessin SR, Felgar RE, et al. Subcutaneous panniculitis-like T cell lymphoma: clinicopathologic, immunophenotypic, and genotypic analysis of alpha/beta and gamma/delta subtypes. Am J Surg Pathol 1998:22:881-93.
- 421. Chan Y-F, Lee KC, Llewellyn H. Subcutaneous T-cell lymphoma presenting as panniculitis in children: report of two cases. Pediatr Pathol 1994;14:595-608.
- 422. Harada H, Iwatsuki K, Kaneko F. Detection of Epstein-Barr virus genes in malignant lymphoma with clinical and histologic features of cytophagic histiocytic panniculitis. J Am Acad Dermatol 1994;31:379-83.
- 423. Cho K-H, Oh J-K, Kin C-W, Heo D-S, Kim S-T. Peripheral T-cell lymphoma involving subcutaneous tissue. Br J Dermatol 1995:132:290-5.
- 424. Romero LS, Goltz RW, Nagi C, Shin SS, Ho A. Subcutaneous Tcell lymphoma with associated hemophagocytic syndrome and terminal leukemic transformation. J Am Acad Dermatol 1996;34:904-10.
- 425. Sajben FP, Schmidt C. Subcutaneous T-cell lymphoma: a case report and additional observations. Cutis 1996;58:297-302.
- 426. von den Driesch P, Staib G, Simon M, Sterry W. Subcutaneous Tcell lymphoma. J Am Acad Dermatol 1997;36:285-9.
- 427. Takeshita M, Akamatsu M, Ohshima K, Kimura N, Suzumiya J, Kikuchi M, et al. Angiocentric immunoproliferative lesions of the skin show lobular panniculitis and are mainly disorders of large granular lymphocytes. Hum Pathol 1995;26:1321-8.
- 428. Peters MS, Winkelmann RK. Cytophagic panniculitis and B-cell lymphoma. J Am Acad Dermatol 1985;13:882-5.
- 429. Ando I, Okitsu H, Kukita A. A case of hemophagocytic syndrome associated with B-cell lymphoma. J Eur Acad Dermatol Venereol 1995;4:77-81.
- 430. Cerroni L. What is your diagnosis? Dermatopathol Pract Concept 2000;6:57-8.
- 431. Ruiz Maldonado R, Millan Parrilla F, Orozco Covarrubias ML, Ridaura C, Tamayo Sanchez L, McKinster CD. Edematous, scarring vasculitic panniculitis: a new multisystemic disease with malignant potential. J Am Acad Dermatol 1995;32:37-44.
- 432. Magaña M, Sangüeza P, Gil-Beristain J, Sanchez Sosa S, Salgado A, Ramon G, et al. Angiocentric cutaneous T-cell lymphoma of childhood (hydroa-like lymphoma): a distinctive

- type of cutaneous T-cell lymphoma. J Am Acad Dermatol 1998:38:574-9.
- 433. Winkelmann RK, Grado GL, Quimby S, Connolly SM. Pseudosclerodermatous panniculitis after irradiation: an unusual complication of megavoltage treatment of breast carcinoma. Mayo Clin Proc 1993;68:122-7.
- 434. Pfeifer V. Üeber einen Fall con herdweiser Atrophie des subcutanen Fettgewebes. Dtsch Arch Klin Med Liptz 1892;50:438-
- 435. Weber FP.A case of relapsing nonsuppurative panniculitis showing phagocytosis of subcutaneous fat cells by macrophages. Br J Dermatol 1925;37:301-11.
- 436. Christian HA. Relapsing febrile nodular nonsuppurative panniculitis. Arch Intern Med 1928;41:338-51.
- 437. Weber FP. Further note on relapsing febrile nodular nonsuppurative panniculitis. Br J Dermatol 1935;47:230-3.
- 438. Bailey RJ. Relapsing febrile nodular nonsuppurative panniculitis (Weber-Christian disease). JAMA 1937;109:1419-25.
- 439. Cummins LJ, Lever WF. Relapsing febrile nodular non-suppurative panniculitis (Weber-Christian disease): report of 2 cases. Arch Dermatol Syphilol 1938;38:415-26.
- 440. Lever WF. Nodular nonsuppurative panniculitis (Weber-Christian disease): report of a case in which an infiltrate of polymorphonuclear leukocytes represented the earliest lesion. Arch Dermatol Syphilol 1949;59:31-5.
- 441. Albrectsen B. The Weber-Christian syndrome, with particular reference to etiology: a description of eight cases of panniculitis. Acta Derm Venereol (Stockh) 1960;40:474-84.
- 442. MacDonald A, Feiwel M. A review of the concept of Weber-Christian panniculitis with a report of five cases. Br J Dermatol 1968;80:355-61.
- 443. Hendricks WM, Ahmad M, Gratz E. Weber-Christian syndrome in infancy. Br J Dermatol 1978;98:175-86.
- 444. Panush RS, Yonker RA, Dlesk A, Longley S, Caldwell JR. Weber-Christian disease: analysis of 15 cases and review of the literature. Medicine (Baltimore) 1985;64:181-91.
- 445. Black MM, Cunliffe WJ. Subcutaneous fat. In: Champion RH, Burton JL, Burns DA, Breathnach SM, editors. Textbook of dermatology. 6th ed. Oxford: Blackwell Science; 1998. p. 2403-35.
- 446. Bondi EE, Margolis DJ, Lazarus GS. Panniculitis. In: Freedberg MI, Eisen AZ, Wolff F, Goldsmith LA, Katz SI, Austen KF, et al, editors. Fitzpatrick's Dermatology in general medicine. 5th ed. New York: McGraw-Hill; 1998. p. 1275-89.
- 447. Weedon D. Panniculitis. In: Skin pathology. Edinburgh: Churchill Livingstone; 1997. p. 441-56.
- 448. White JW, Winkelmann RK. Weber-Christian panniculitis: a review of 30 cases with this diagnosis. J Am Acad Dermatol 1998;39:56-62.
- 449. Rothmann M. Über Entzündung und Atrophie des subcutanen Fettgewebes. Virchows Arch Pathol Anat 1894;136:159-
- 450. Makai E. Über Lipogranulomatosis subcutanea. Klin Wochenschr 1928;7:2343-6.
- 451. Nasu T, Tukahara Y, Terayama K. A lipid metabolic disease-"membranous lipodystrophy"-an autopsy case demonstrating numerous membrane-structures composed of compound lipid in bone and bone marrow and various adipose tissues. Acta Pathol Jpn 1973;23:539-58.
- 452. Snow JL, Su WPD, Gibson LE. Lipomembranous (membranocystic) changes associated with morphea: a clinicopathologic review of three cases. J Am Acad Dermatol 1994;31:
- 453. Chung SI, Ahn SK, Kim SC. Membranous lipodystrophy: primary idiopathic type. J Am Acad Dermatol 1991;24:844-7.
- 454. Chung SI, Chung KY. Membranous lipodystrophy: secondary type. J Am Acad Dermatol 1994;31:601-5.

- 455. Ono T, Kageshita T, Hirai S, Kayashima K, Ishimaru Y. Coexistence of spherulocytic disease (myospherulosis) and membranocystic degeneration. Arch Dermatol 1991;127:88-
- 456. Toshiyuki Y, Ohkubo H, Katayama I, Nishioka K. Dermatomyositis with multiple skin ulcer showing vasculitis and membrano-cystic lesion. J Dermatol 1994;21:687-9.
- 457. Ohtake N, Shimada S, Mizoguchi S, Setoyama M, Kanzaki T. Membranocystic lesions in a patient with cytophagic histiocytic panniculitis associated with subcutaneous T-cell lymphoma. Am J Dermatopathol 1998;20:286-90.
- 458. Honna T, Bang D, Saito T, Nakagawa S, Ueki H, Lee S. Appearance of membranocystic lesion (NASU)-like changes in Behçet syndrome: an electron microscopic study of erythema nodosum-like lesions. Acta Pathol Jpn 1988;38:1001-10.
- 459. Ohtake N, Kanekura T, Kawamura K, Kanzaki T. Unusual polyplike structures in lobular panniculitis of a patient with Behcet's disease. Am J Dermatopathol 1997;19:185-8.
- 460. Machinami R. Incidence of membranous lipodystrophy-like change among patients with limb necrosis caused by chronic arterial obstruction. Arch Pathol Lab Med 1984;108:823-6.
- 461. Ahn S, Yoo M, Lee S. A clinical and histopathological study of 22 patients with membranous lipodystrophy. Clin Exp Dermatol 1996;21:269-72.

- 462. Sueki H, Shinura Y, Fujisawa R, Jitsukawa K, Sato S. Ultrastructural study of histogenesis of membranocystic lesions (Nasu) in diabetes. J Cutan Pathol 1986;13:390-401.
- 463. Sueki H. Diabetic microangiopathy in subcutaneous fatty tissue. J Cutan Pathol 1987;14:217-22.
- 464. Burket JM, Burket BJ. Eosinophilic panniculitis. J Am Acad Dermatol 1985;12:161-4.
- 465. Winkelmann RK, Frias E. Eosinophilic panniculitis: a clinicopathologic study. J Cutan Pathol 1986;13:1-12.
- 466. Glass LA, Zaghloul AB, Solomon AR. Eosinophilic panniculitis associated with chronic recurrent parotiditis. Am J Dermatopathol 1989;11:555-9.
- 467. Marullo S, Dallot A, Carelier-Balloy B, Valensi F, Clauvel JP. Subcutaneous eosinophilic necrosis associated with refractory anaemia with an excess of myeloblasts. J Am Acad Dermatol 1989;20:320-3.
- 468. Peters MS, Su WPD. Panniculitis. Dermatol Clin 1992;10:37-57.
- 469. Adame J, Cohen PR. Eosinophilic panniculitis: diagnostic considerations and evaluation. J Am Acad Dermatol 1996;34:229-
- 470. Ollague W, Ollague J, Guevara de Veliz A, Penaherrera S. Human gnathostomiasis in Ecuador (nodular migratory eosinophilic panniculitis): first finding of the parasite in South America. Int J Dermatol 1984;23:647-51.

## **Answers to CME examination**

Identification No. 801-109

September 2001 issue of the Journal of the American Academy of Dermatology

Questions 1-30, Requena L, Sánchez Yus E. J Am Acad Dermatol 2001;45:325-61.

1. b		
2. b	17	7. a
3. e	18	3. e
4. d	19	Э. с
5. c	20	). b
6. e	21	l. c
7. e	22	2. b
8. c	23	3. d
9. b	24	í. e
10. e	25	5. e
11. e	26	б. е
12. e	27	7. d
13. a	28	3. e
14. e	29	). b
15. d	30	). e
16. e		

Answer sheets are bound into the Journal for US, Canadian, and life members. Request additional answer sheets from American Academy of Dermatology, Member Services Department, PO Box 4014, Schaumburg, IL 60168-4014. Phone 847-330-0230; E-mail: tsmith@aad.org

#### **CME** examination

Identification No. 801-109

Instructions for Category I CME credit appear in the front advertising section. See last page of Contents for page number.

Questions 1-30, Requena L, Sánchez Yus E. J Am Acad Dermatol 2001;45:325-61.

Directions for questions 1-30: Give single best response.

- 1. The most effective treatment for patients with erythema nodosum leprosum is
  - a. dapsone
  - b. thalidomide
  - c. clofazimine
  - d. corticosteroids
  - e. none of the above
- 2. Which of the following statements regarding neutrophilic lobular panniculitis associated with rheumatoid arthritis is correct?
  - a. It is a rare variant of panniculitis only described in men with rheumatoid arthritis.
  - b. The lesions consist of subcutaneous nodules on the lower extremities with tendency to ulceration.
  - c. The nodules of the panniculitis appear in early stages of rheumatoid arthritis.
  - d. Vasculitis has not been described in lesions of neutrophilic lobular panniculitis associated with rheumatoid arthritis.
  - e. It is more frequent than erythema nodosum in patients with rheumatoid arthritis.
- Each of the following features has been described in cutaneous lesions of erythema induratum of Bazin except
  - a. erythrocyanosis
  - b. heavy column-like calves
  - c. erythema surrounding follicular openings
  - d. cutis marmorata
  - e. hyperkeratotic lesions
- 4. Each of the following statements is true in erythema induratum of Bazin *except* 
  - a. it is a disease mostly of middle-aged women
  - b. the posterior aspects of the lower legs are the most frequently involved areas
  - c. subcutaneous lesions often heal with atrophy and scarring

- d. ulceration of the lesions develops mostly during warm summer months
- e. the course of the disease is protracted with frequent recurrences
- Each of the following statements is true in lesions of erythema induratum of Bazin except
  - a. DNA of Mycobacterium tuberculosis has been demonstrated by polymerase chain reaction in the lesions
  - b. the lesions consist of a mostly lobular panniculitis with vasculitis
  - c. Ziehl-Neelsen stain often demonstrates *M tuber-culosis* in the lesions
  - d. caseous necrosis is seen in the fat lobule when intense vascular damage is present
  - e. involvement of veins and arteries has been described in lesions of erythema induratum of Bazin
- 6. From a histopathologic point of view, each of the following statements is true in erythema induratum of Bazin *except* 
  - a. in early lesions, neutrophils are seen punctuated throughout the fat lobule
  - b. it is a mostly lobular panniculitis
  - c. fully developed lesions show extensive necrosis of the adipocytes of the fat lobule
  - d. fully developed lesions show tuberculoid granulomas in the fat lobule
  - e. vasculitis is always seen in biopsy specimens of erythema induratum of Bazin
- 7. Each of the following therapies has been shown to be effective for erythema induratum of Bazin *except* 
  - a. tuberculostatic drugs
  - b. potassium iodide
  - c. supporting bandages
  - d. nonsteroidal anti-inflammatory drugs
  - e. intense physical activity
- 8. Each of the following statements is true in Crohn's disease *except* 
  - a. the histopathologic features of cutaneous lesions are similar to those of the bowel lesions

- b. the clinical appearance of the lesions of Crohn's disease involving the lower extremities is similar to that of erythema nodosum
- c. the histopathologic features of the subcutaneous lesions of Crohn's disease consist of tuberculous granulomas with central caseous necrosis
- d. subcutaneous nodules of Crohn's disease usually appear when there is active bowel disease
- e. subcutaneous nodules of Crohn's disease regress when the bowel disease improves
- 9. Which of the following mechanisms seems to be the most important pathogenic factor in sclerosing panniculitis?
  - a. Acid-fast bacteria
  - b. Chronic venous insufficiency of the lower extrem-
  - c. Vasculitis involving blood vessels of the septa of the subcutaneous fat
  - d. Vasculitis involving small blood vessels of the fat
  - e. Sclerosis of the collagen bundles of the septa of the subcutaneous fat
- 10. Each of the following histopathologic features has been described in lesions of sclerosing panniculitis except
  - a. changes of stasis dermatitis in the superficial der-
  - b. ischemic necrosis at the center of the fat lobule
  - c. congested small blood vessels of the fat lobule
  - d. lipophagic granuloma at the periphery of the fat lobule
  - e. Miescher's radial granuloma in the septa of subcutaneous fat
- 11. Regarding calciphylaxis,
  - a. it usually appears in patients with end-stage chronic renal failure
  - b. most patients have normal serum levels of calcium and phosphorus
  - c. most patients have secondary hyperparathy-
  - d. necrosis of the penis has been described in patients
  - e. *a*, *c*, and *d*
- 12. In the treatment of primary oxalosis
  - a. kidney transplantation is usually followed by permanent improvement of the disease
  - b. kidney transplantation must be performed even with normal renal function
  - c. large volumes of fluid, alkalinization, and medications to minimize the oxalate formation are helpful to retain renal function as long as possible
  - d. kidney transplantation should be combined with hepatic transplantation to revert the underlying enzymatic defect
  - e. c and d are correct
- 13. In infants with sclerema neonatorum
  - a. the prognosis is usually poor
  - b. cutaneous lesions do not appear until the second month of life

- c. histopathologic examination of lesions shows intense inflammatory infiltrate of histiocytes surrounding needle-shaped clefts in the adipocytes
- d. the fat lobule shows intense necrosis of the adipocytes
- e. all of the above
- 14. Lupus panniculitis
  - a. appears in approximately 1% to 3% of patients with cutaneous lupus erythematosus
  - b. is more frequent in women than in men
  - c. lesions have predilection for the upper arms, shoulders, face, and buttocks
  - d. may involve the subcutaneous fat of the breast
  - e. all of the above
- 15. Lymphoid follicles in the subcutaneous fat have been described in each of the following variants of panniculitis except
  - a. lupus panniculitis
  - b. deep morphea
  - c. panniculitis associated with dermatomyositis
  - d. panniculitis associated with pancreatic disease
  - e. erythema nodosum
- 16. From a histopathologic point of view, lupus panniculitis
  - a. is a mostly lobular panniculitis
  - b. lesions show epidermal and dermal changes of discoid lupus erythematosus in 50% of cases
  - c. frequently shows lymphoid follicles in the subcu-
  - d. specimens demonstrate a sclerotic appearance of collagen bundles of the subcutaneous septa
  - e. all of the above
- 17. Each of the following therapies has been demonstrated to be effective for lupus panniculitis except
  - a. potassium iodide
  - b. topical potent corticosteroids under occlusion
  - c. systemic course of corticosteroids
  - d. hydroxychloroquine
  - e. dapsone
- 18. Which of the following pancreatic diseases has been associated with pancreatic panniculitis?
  - a. Acute pancreatitis
  - b. Chronic pancreatitis
  - c. Pancreatic carcinoma
  - d. Pancreatic pseudocyst
  - e. All of the above
- 19. Each of the following abnormalities has been described in patients with pancreatic panniculitis except
  - a. arthritis
  - b. pleural effusions
  - c. thrombocytopenia
  - d. leukemoid reaction
  - e. eosinophilia
- 20. From a histopathologic point of view, each of the following features has been described in lesions of pancreatic panniculitis except
  - a. a mostly lobular panniculitis

- b. vasculitis involving small blood vessels of the fat lobule
- c. intense necrosis of the adipocytes of the fat lobule
- d. ghost adipocytes that result from coagulative necrosis of the adipocytes and subsequent calcification
- e. in mature lesions, neutrophils at periphery of the fat lobule
- Each of the following statements is true in panniculitis associated with α<sub>1</sub>-antitrypsin deficiency *except*
  - a. lesions of panniculitis only appear in homozygous patients
  - b. lesions of panniculitis occasionally appear on areas of previous trauma
  - c. lesions of panniculitis show no tendency to ulceration
  - d. lesions of panniculitis may be seen in children and
  - e. lesions of panniculitis are mostly located on the lower extremities
- 22. Each of the following therapies has been reported as being effective for panniculitis associated with  $\alpha_1$ -antitrypsin deficiency *except* 
  - a. dapsone
  - b. surgical debridement
  - c. supplemental infusions of exogenous  $\alpha_1$ -antitrypsin
  - d. liver transplantation
  - e. none of the above
- 23. Each of the following microorganisms has been described as a cause of infective panniculitis *except* 
  - a. Staphylococcus aureus
  - b. Klebsiella
  - c. Nocardia spp
  - d. Borrelia burgdorferi
  - e. Mycobacterium tuberculosis
- 24. A biopsy specimen showing lobular panniculitis with the fat lobule replaced by round vacuoles nearly identical in size and shape enclosing round and sharply circumscribed translucent foreign bodies surrounded by sclerotic stroma is due to subcutaneous injection of
  - a. povidone
  - b. paraffin
  - c. silicone
  - d. Bioplastique
  - e. Artecoll
- Each of the following statements is true in subcutaneous sarcoidosis except
  - a. lesions consist of subcutaneous nodules on the lower extremities
  - b. histopathologically, subcutaneous sarcoidosis is a mostly lobular panniculitis
  - c. histopathologically, subcutaneous nodules of sarcoidosis show small noncaseating granulomas in the fat lobule
  - d. calcification occasionally develops in the granulomas of subcutaneous sarcoidosis
  - e. lesions of subcutaneous sarcoidosis show a tendency to ulceration

- 26. Infants with subcutaneous fat necrosis of the newborn
  - a. usually have a good prognosis
  - b. often have hypercalcemia of unknown origin
  - may have mothers who used cocaine during pregnancy
  - d. a and b
  - e. *a*, *b*, and *c*
- 27. Each of the following statements is true for subcutaneous fat necrosis of the newborn *except* 
  - a. it has been described after hypothermia for cardiac surgery
  - b. it has been described after obstetric trauma
  - c. it has been described as being associated with thrombocytopenia
  - d. it has been described in infants with cystic fibrosis of the pancreas
  - e. it has been described as a consequence of intrapartum administration of calcium channel blockers
- 28. Needle-shaped clefts within the adipocytes have been described in
  - a. erythema nodosum
  - b. sclerema neonatorum
  - c. subcutaneous fat necrosis of the newborn
  - d. poststeroid panniculitis
  - e. *b*, *c*, and *d*
- 29. Patients with subcutaneous "panniculitic" lymphoma
  - a. usually have a good prognosis
  - b. usually have evidence of latent or active Epstein-Barr virus infection
  - c. usually have expression of B-cell immunophenotype in neoplastic lymphocytes
  - d. mostly show a favorable response to therapy with prednisone or cyclosporine
  - e. all of the above
- 30. Lipomembranous fat necrosis
  - a. is a specific variant of panniculitis
  - b. is a histopathologic finding in late-stage lesions of different types of panniculitis
  - c. is a hereditary form of lobular panniculitis
  - d. is especially frequent in lesions of sclerosing panniculitis
  - e. b and d